H-103, Upper lip,
Monkey, H.E.



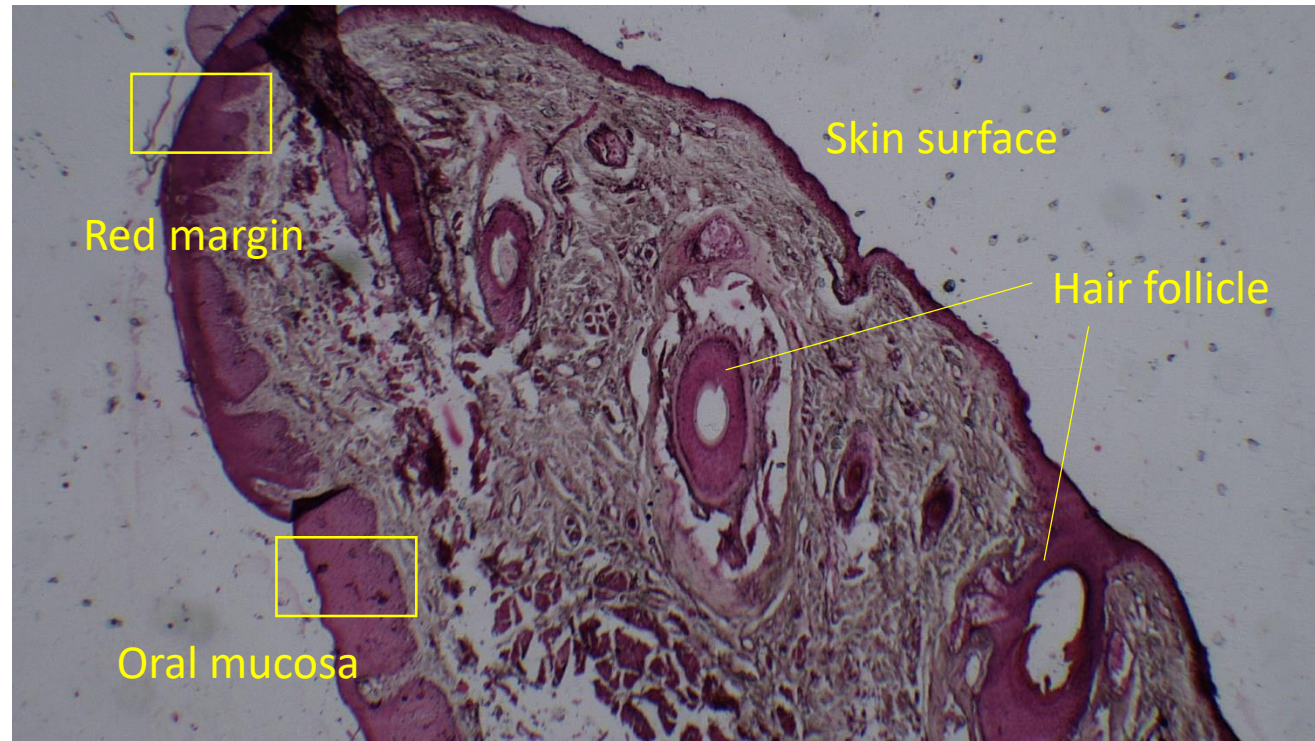

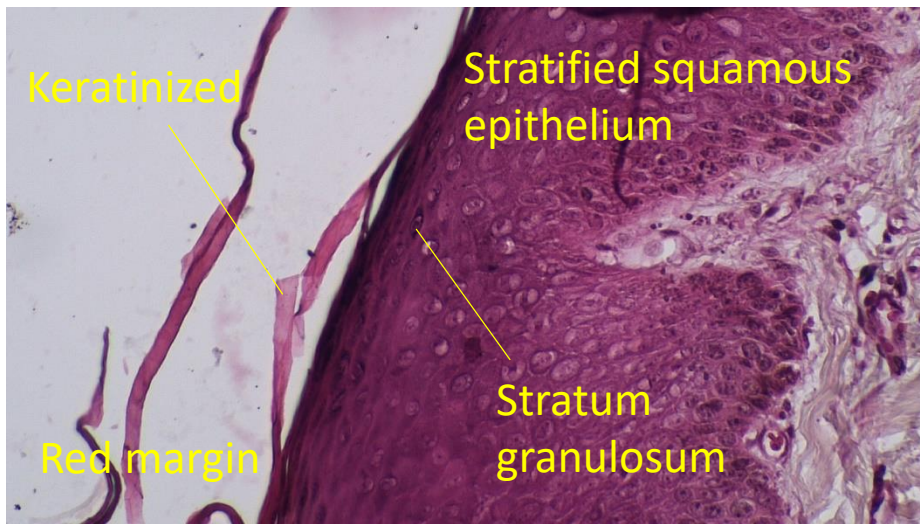

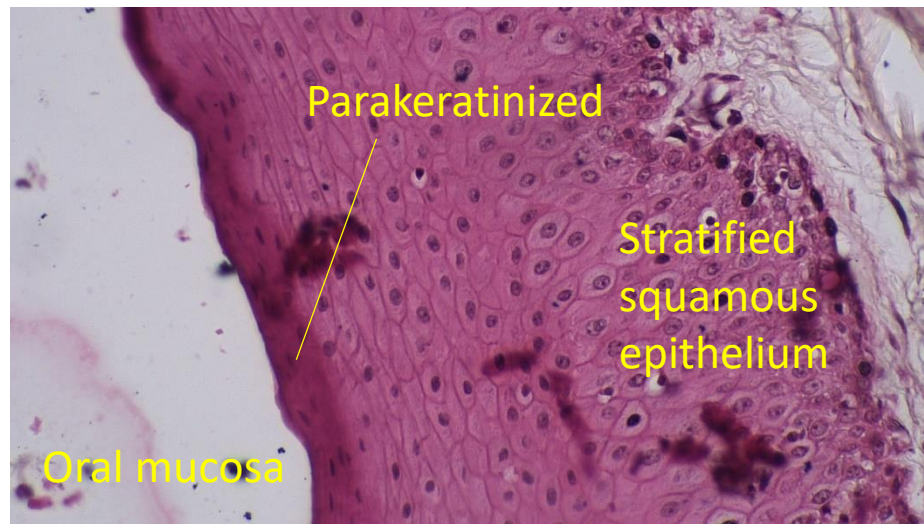

H-131, Lower lip,
Rabbit, H.E.

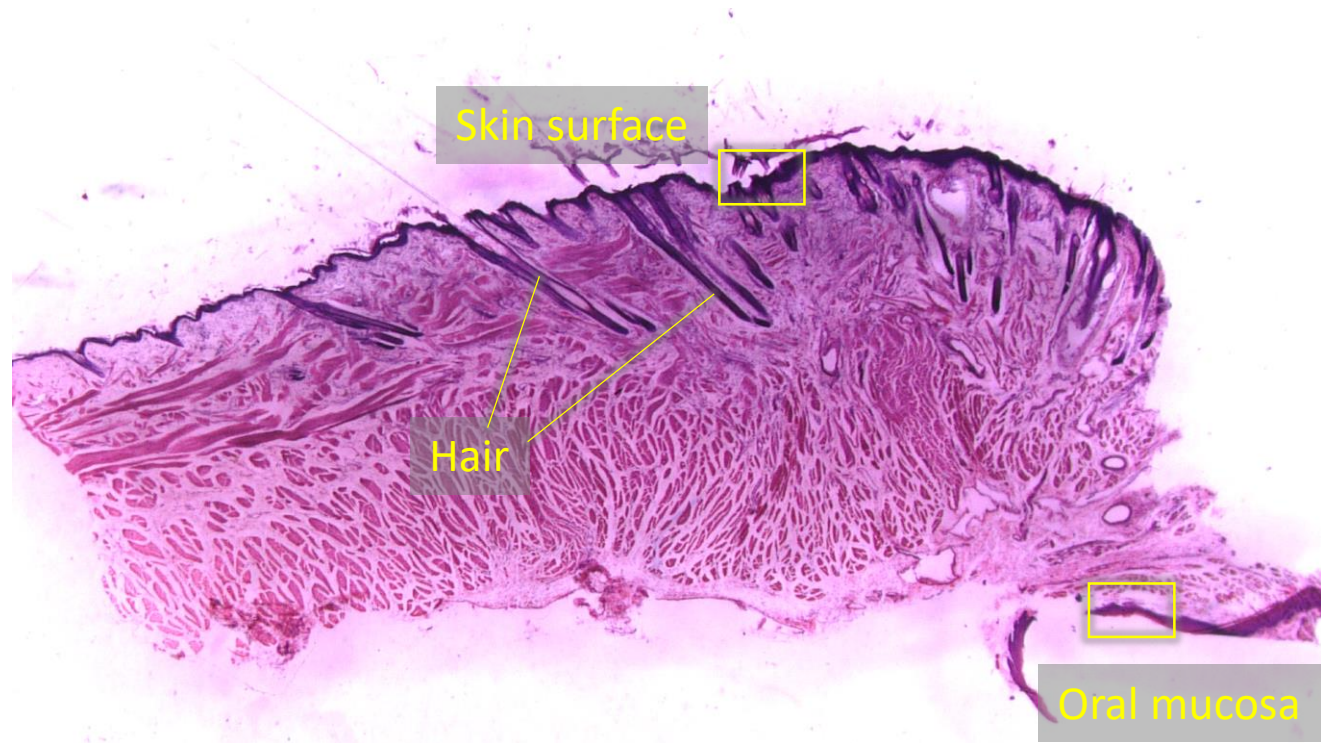

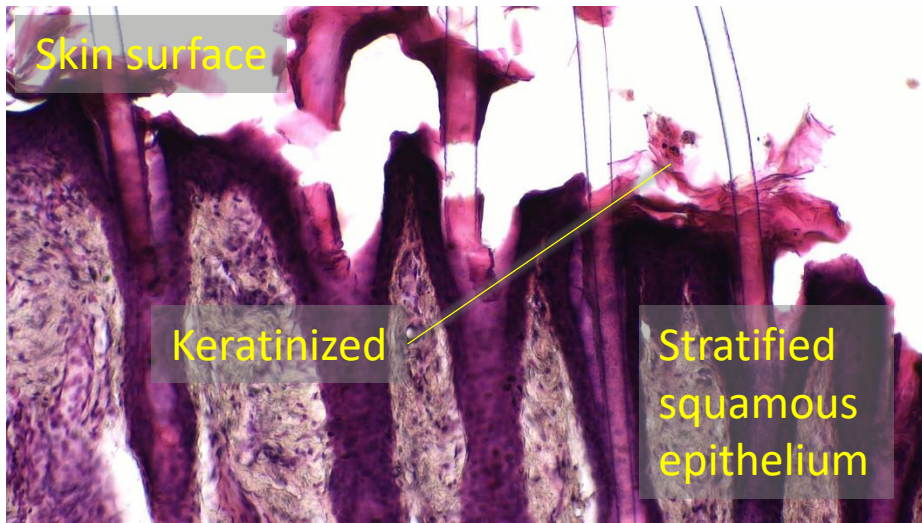

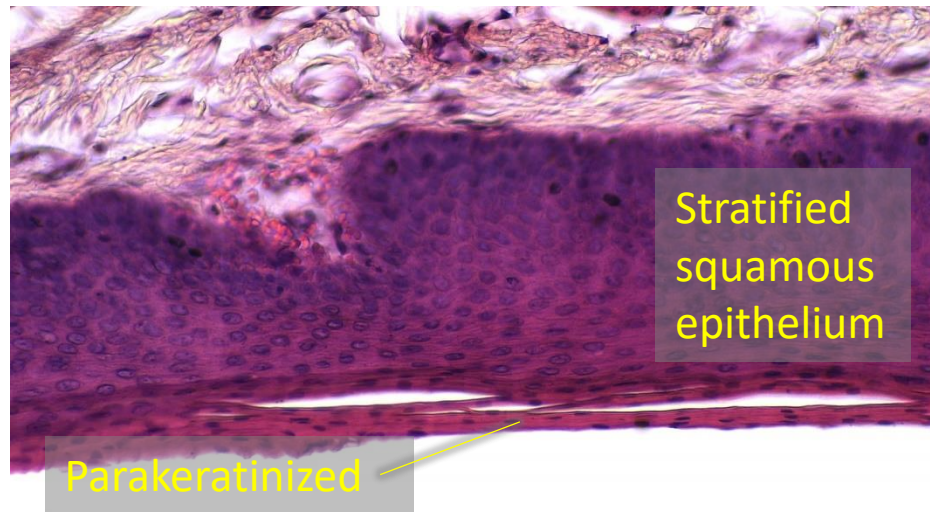

H-131, Lower lip,
Rabbit, H.E.



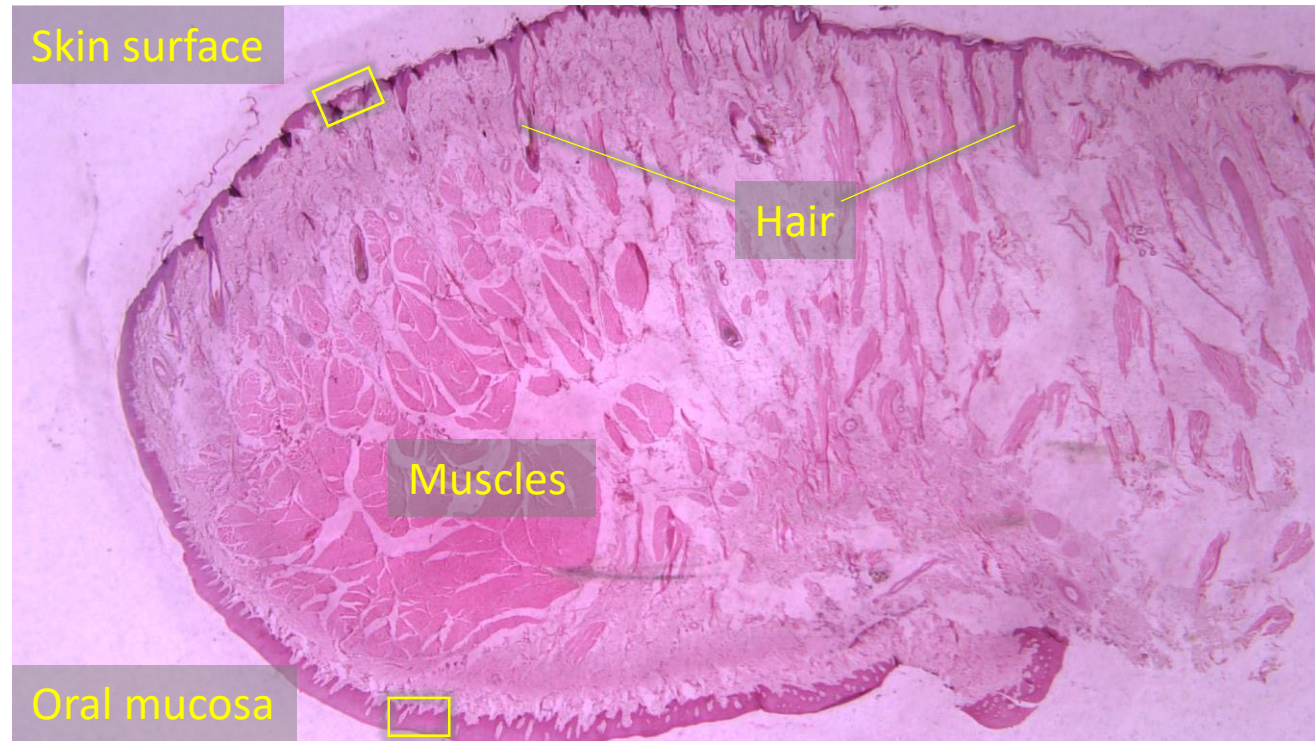

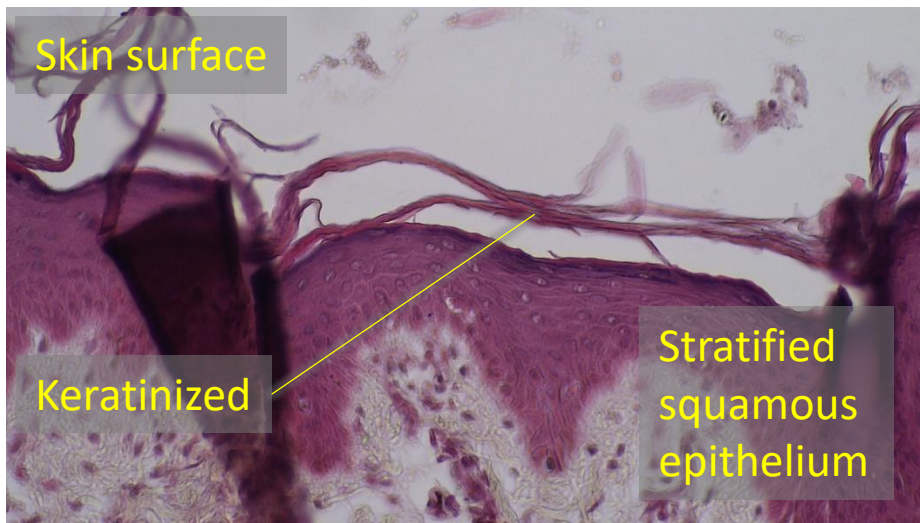

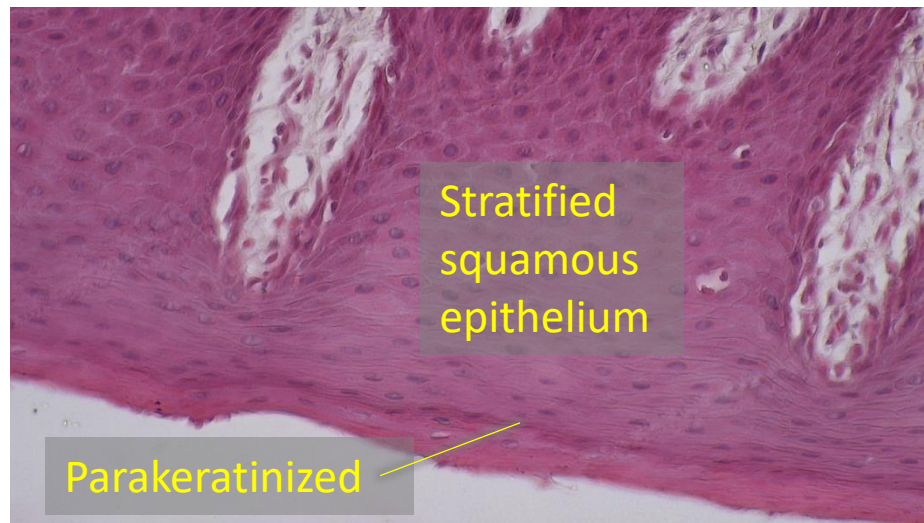

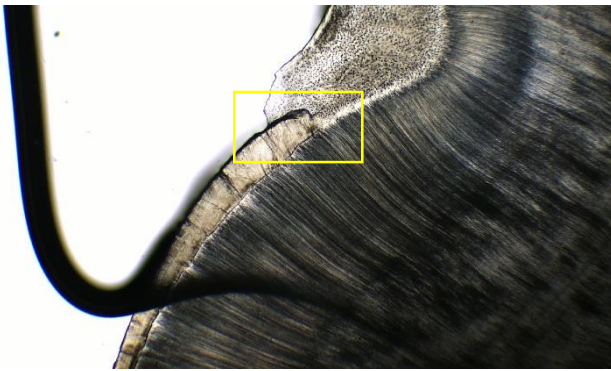

H-127, **Teeth**, Ground section



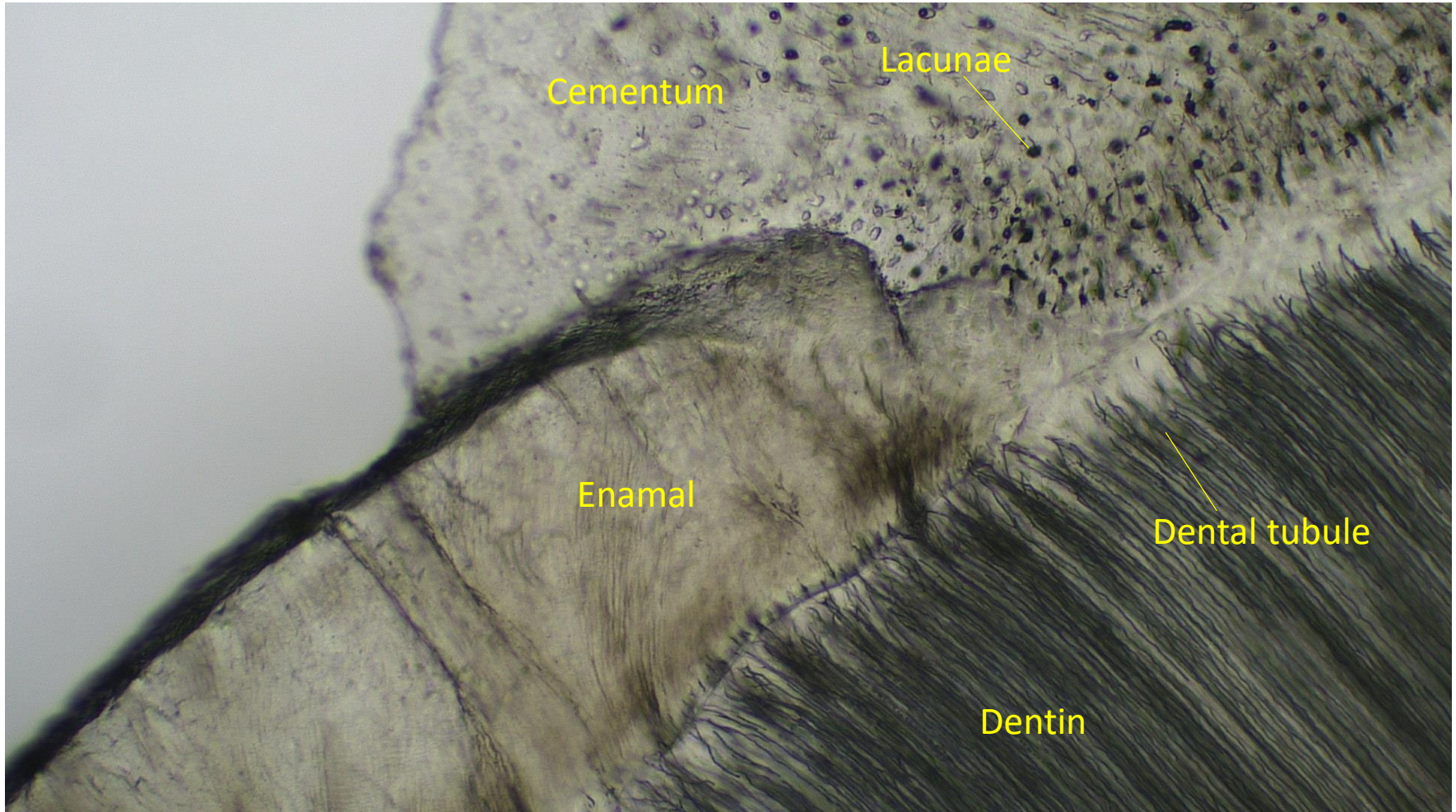

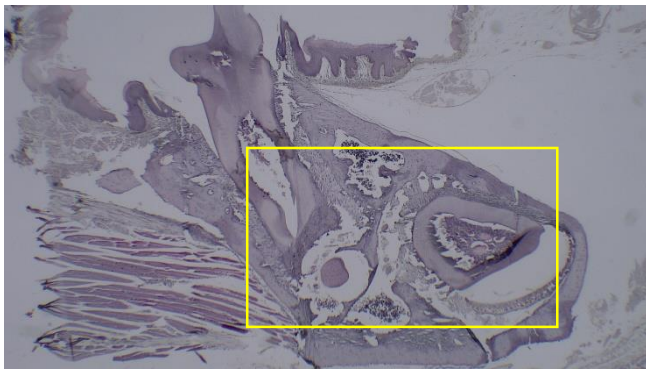

H-145, Head (auditory area), eye, lacrimal gl., **buccal** & nasal **cavity** & external ear, Rat, H.E.



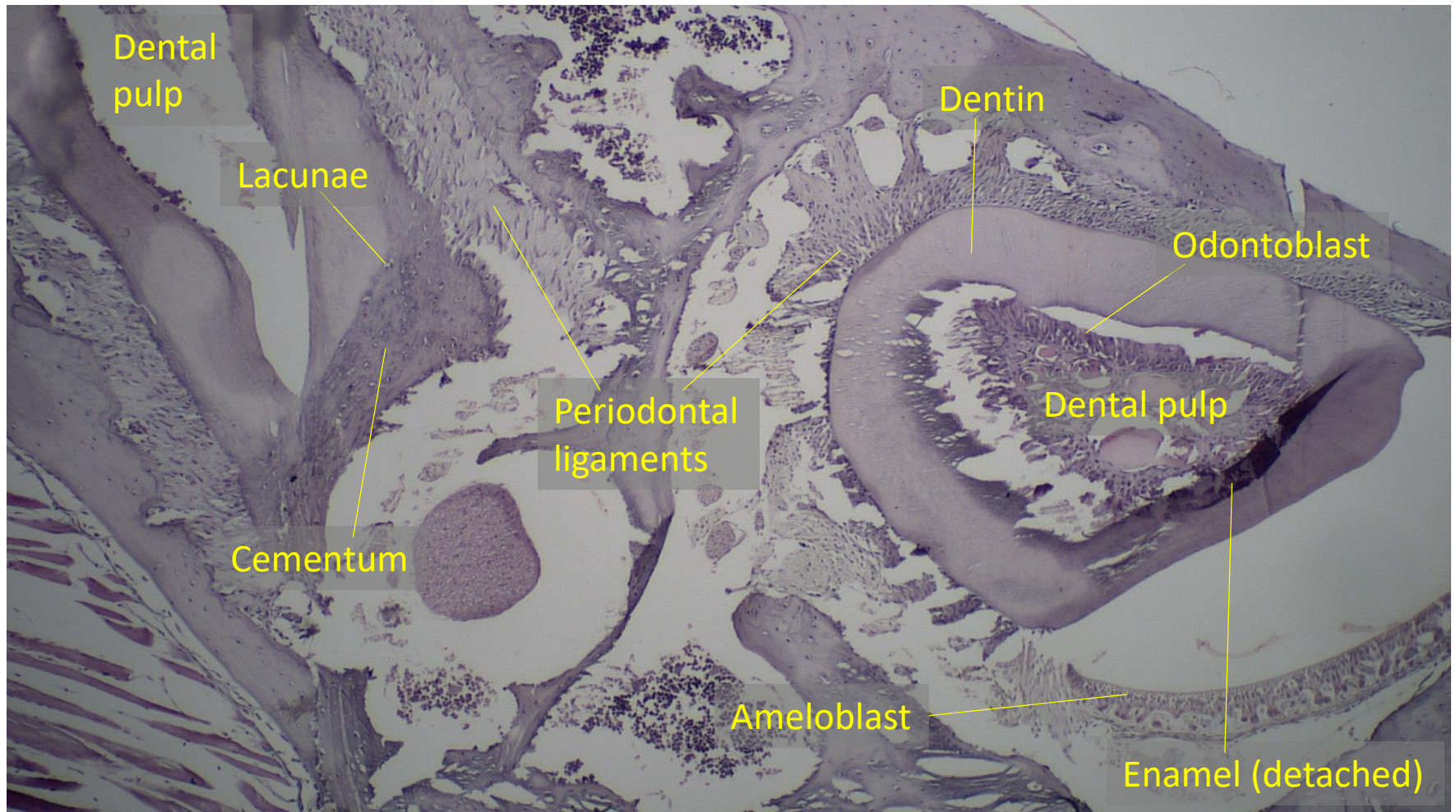

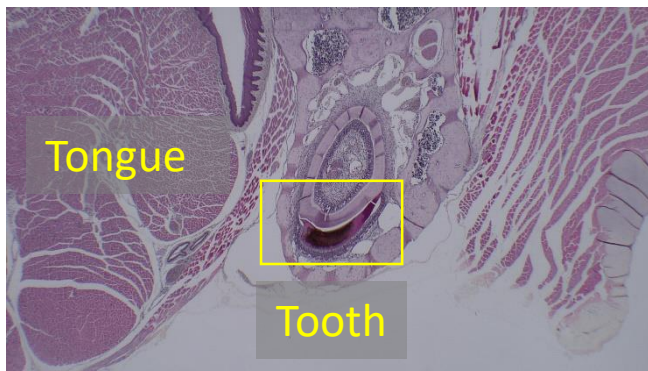

H-177, Head (c.s.), **buccal** & nasal **cavity**, Rat, H.E.



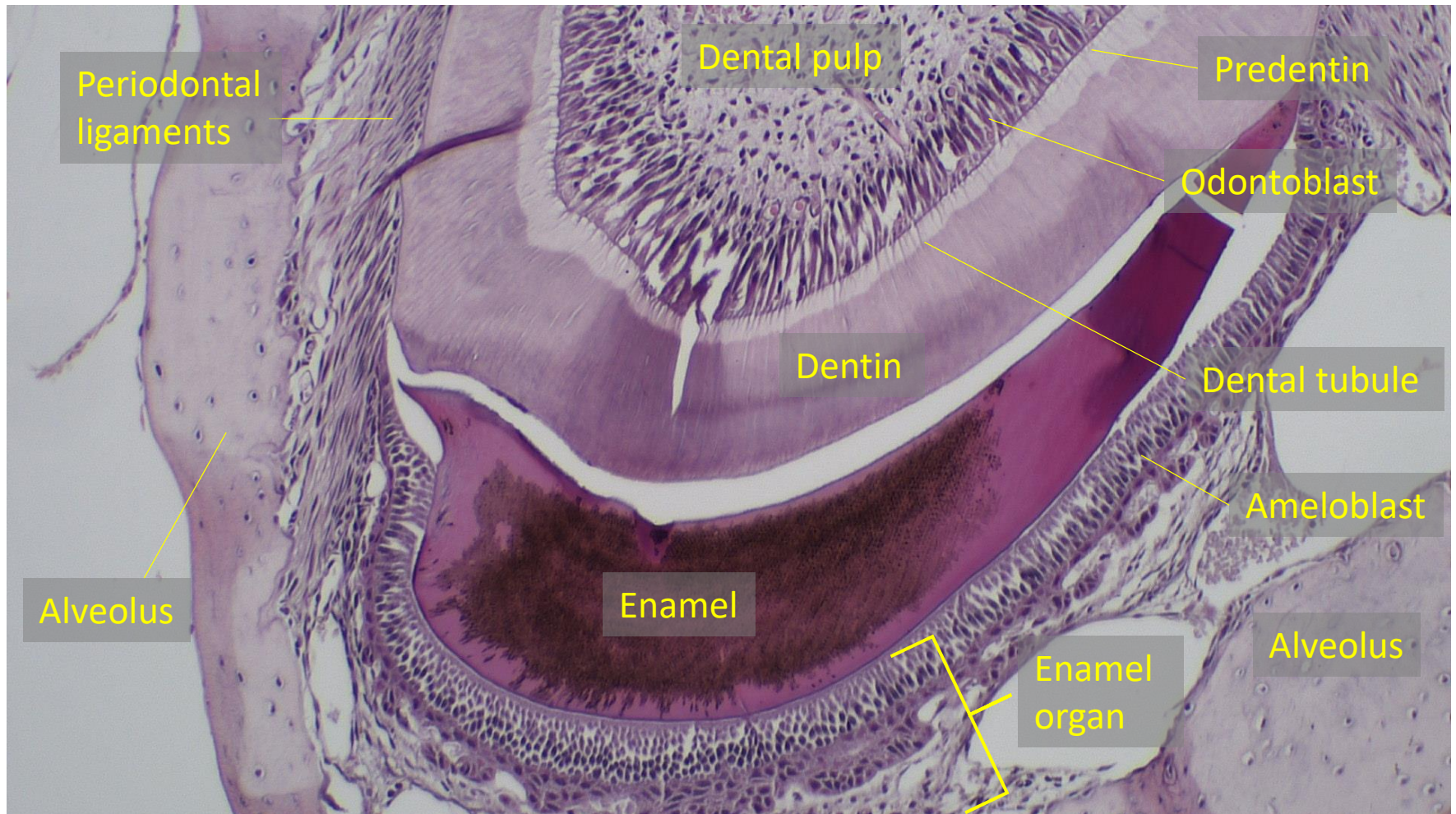

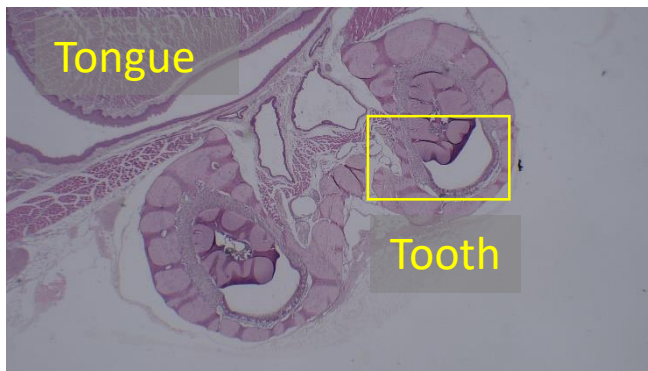

H-179, Head (c.s.), **buccal** & nasal **cavity**, Rat, H.E.



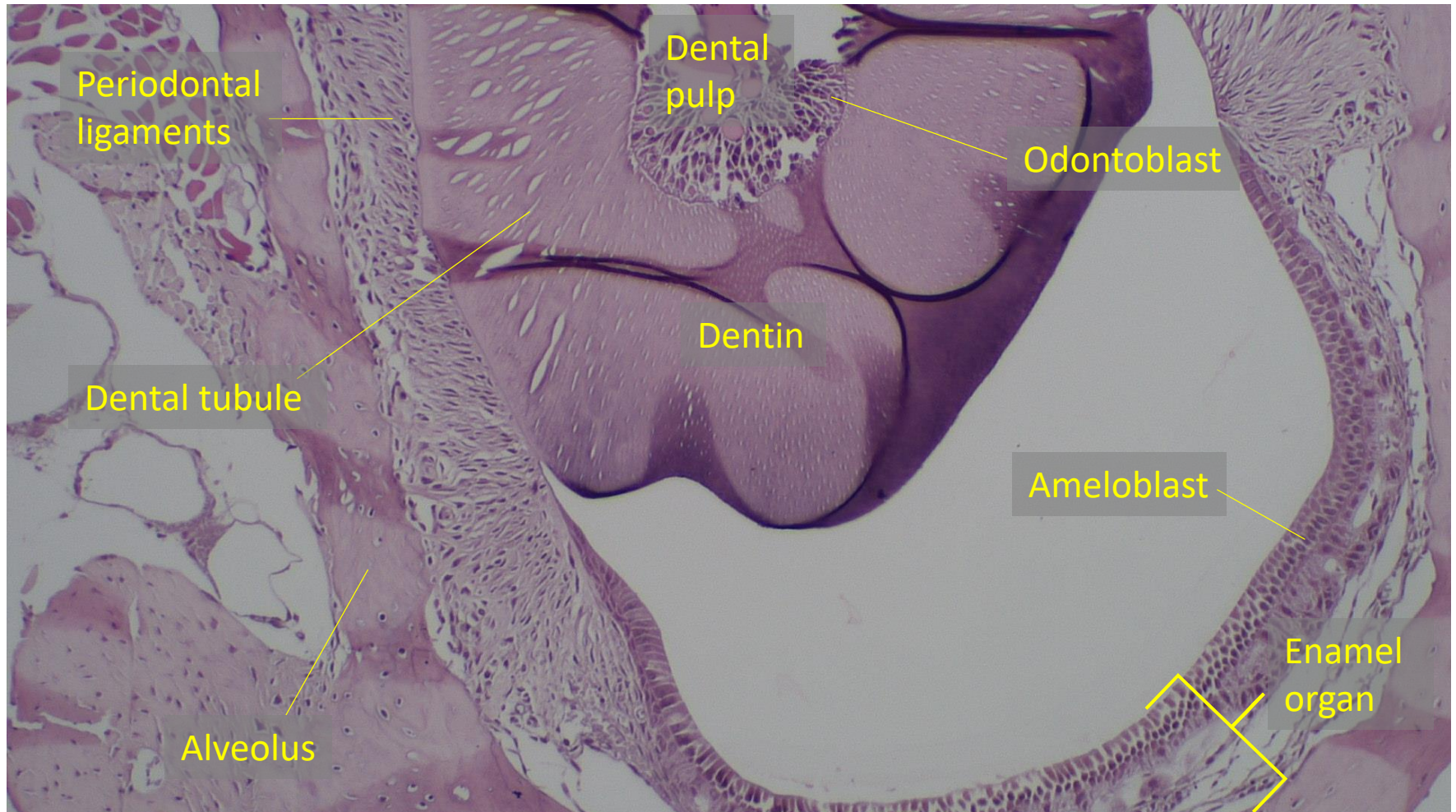

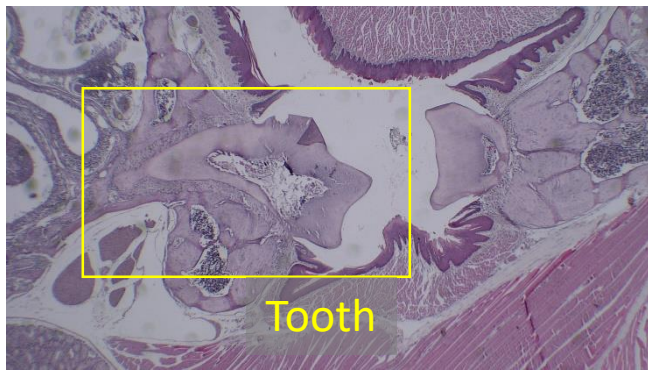

H-180, Head (through the eye),
buccal & nasal cavity, Rat, H.E.



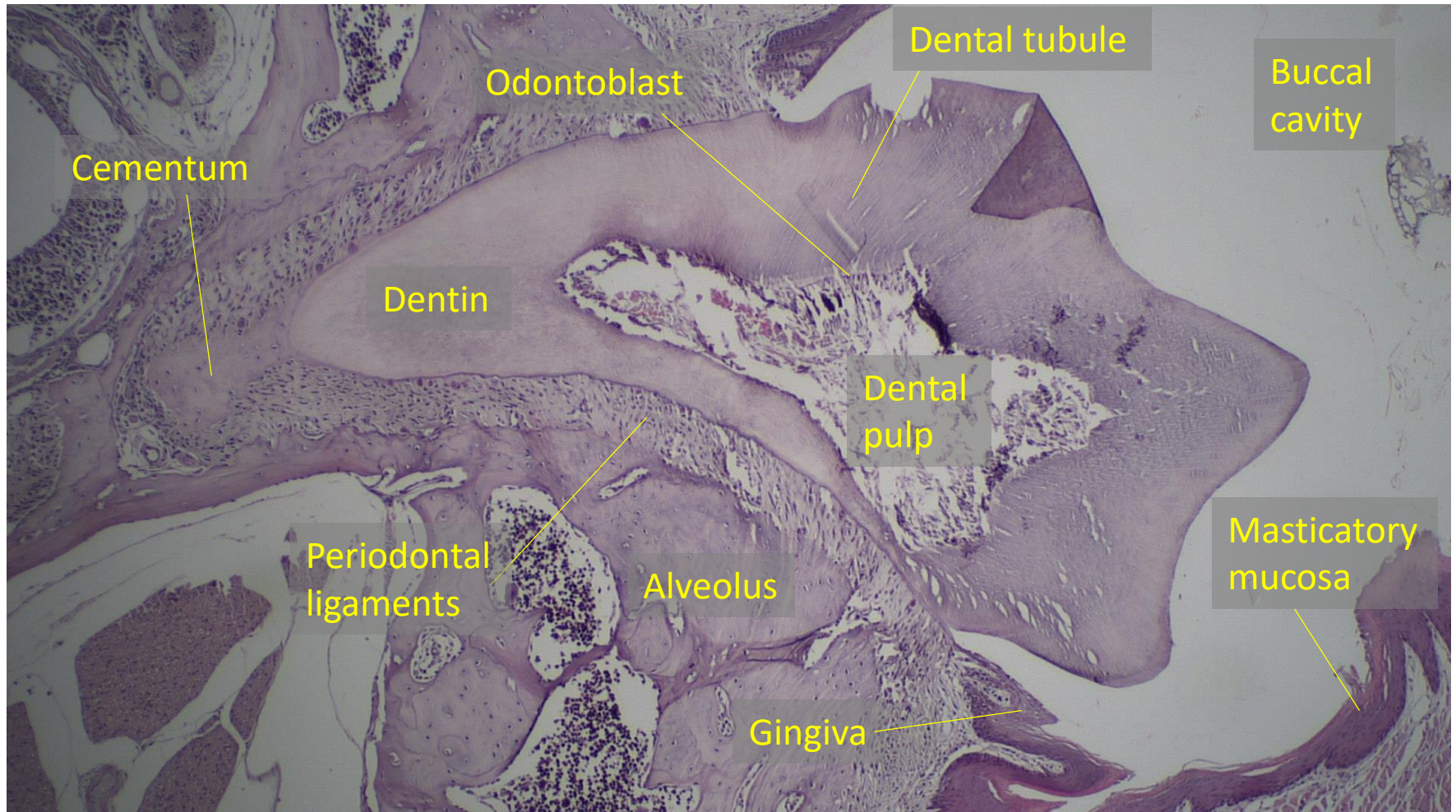

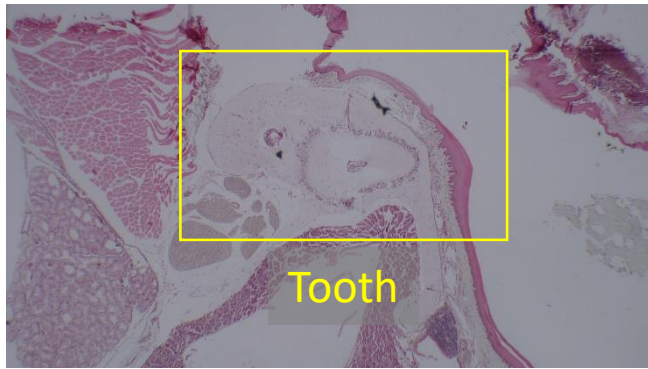

H-192, Head (include eye, buccal & nasal cavity, **teeth**, cerebrum, cartilage & bone), Rat, H.E.



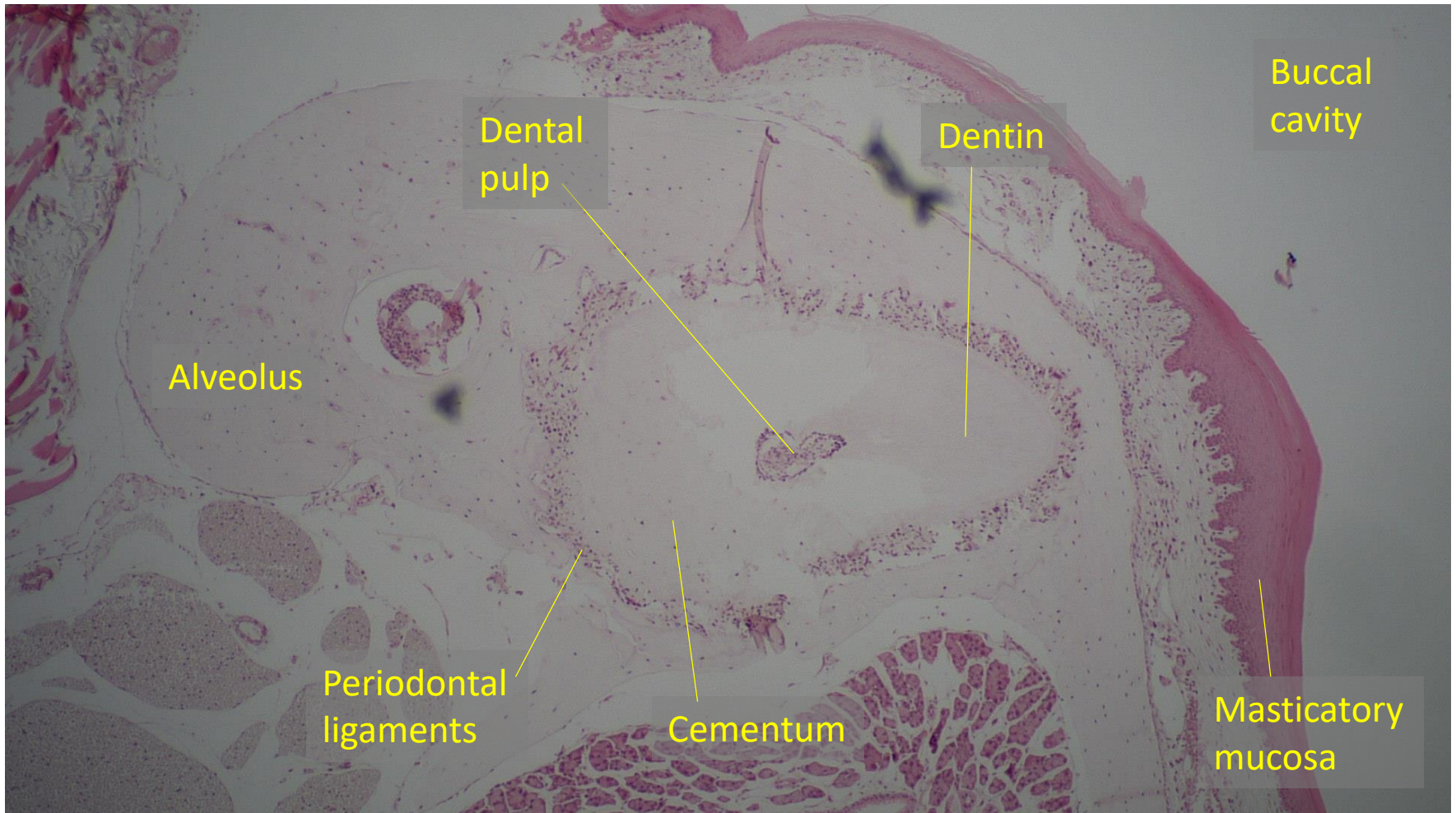

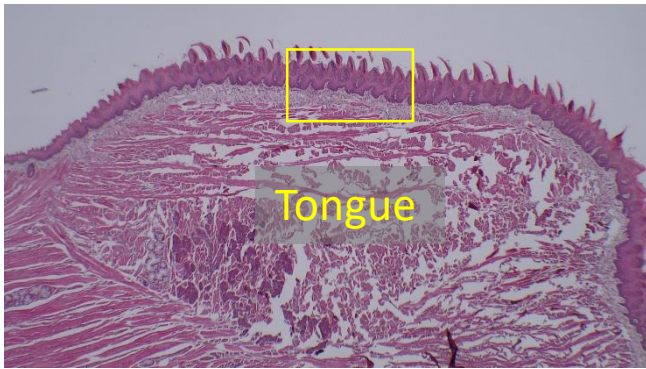

H-044, **Tongue**, heart, lung, esophagus, leg, white and brown adipose tissue, Rat, H.E.



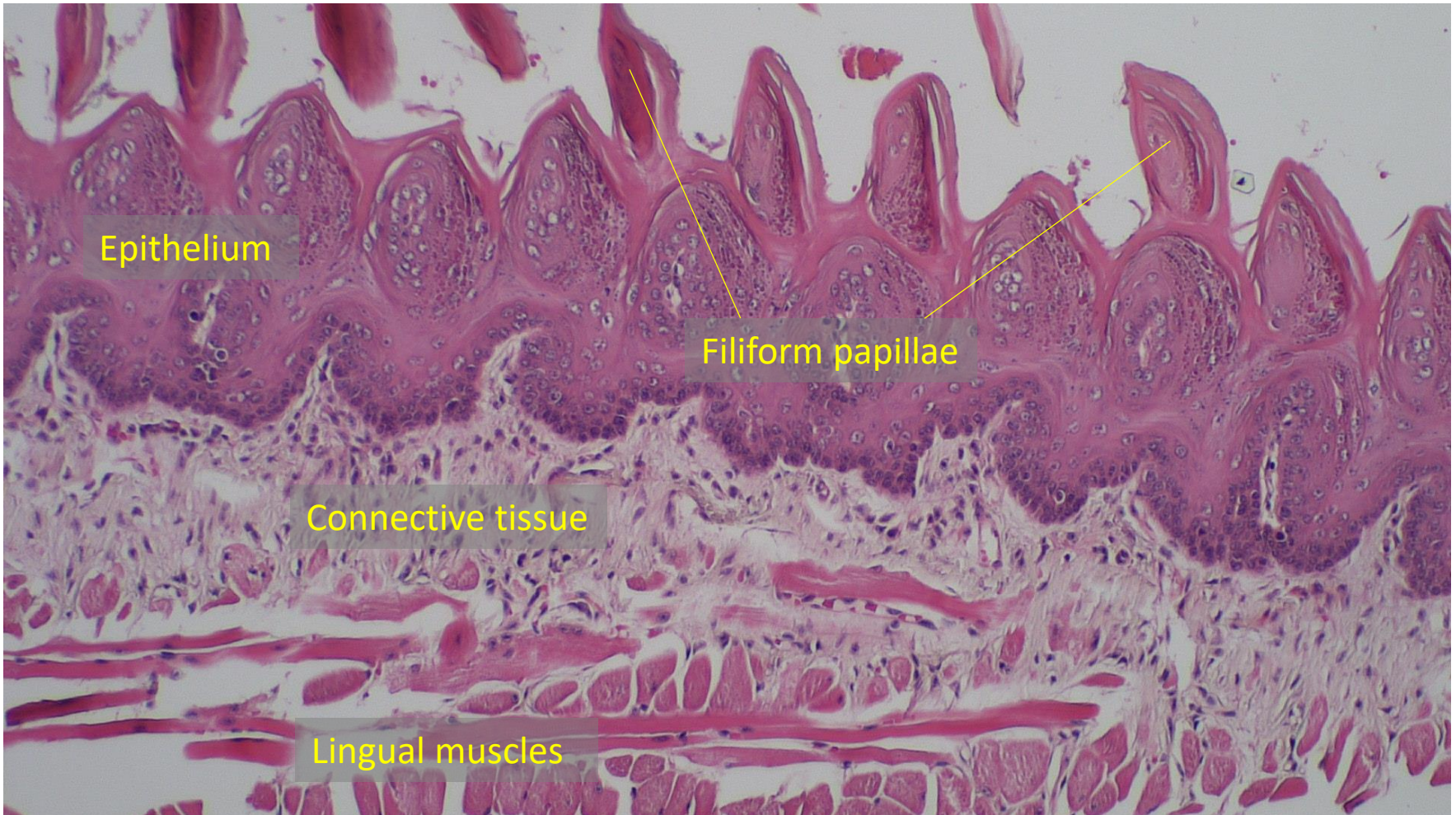

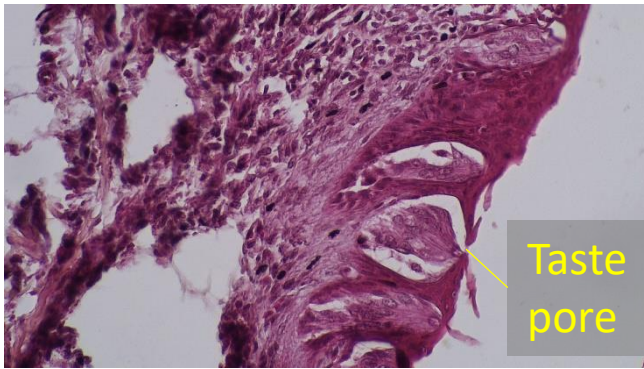

H-044, **Tongue**, heart, lung, esophagus, leg, white and brown adipose tissue, Rat, H.E.



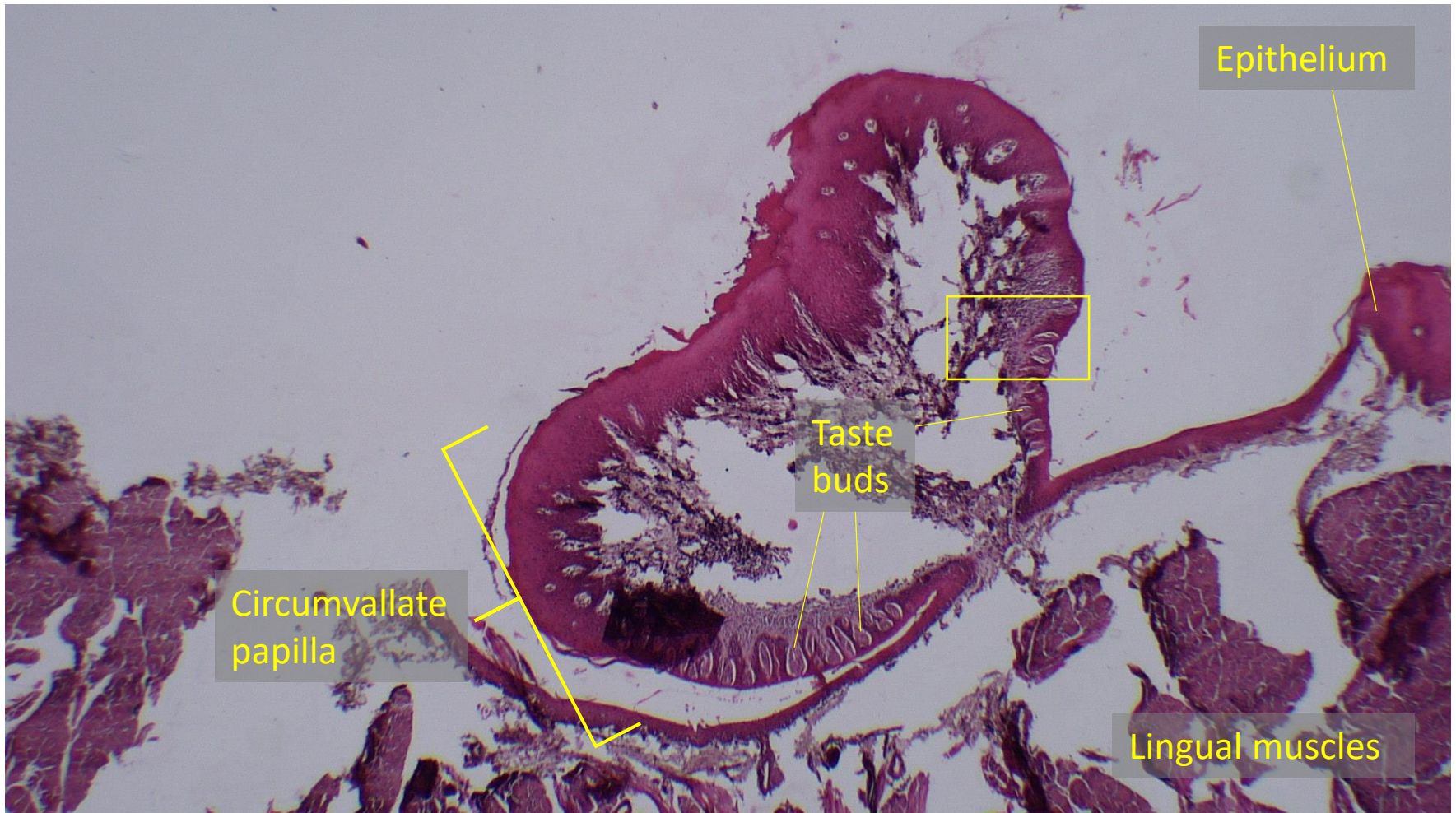

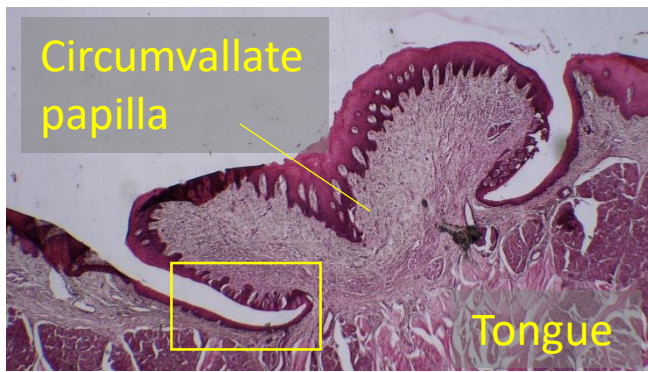

H-046, **Tongue**, Monkey, H.E.

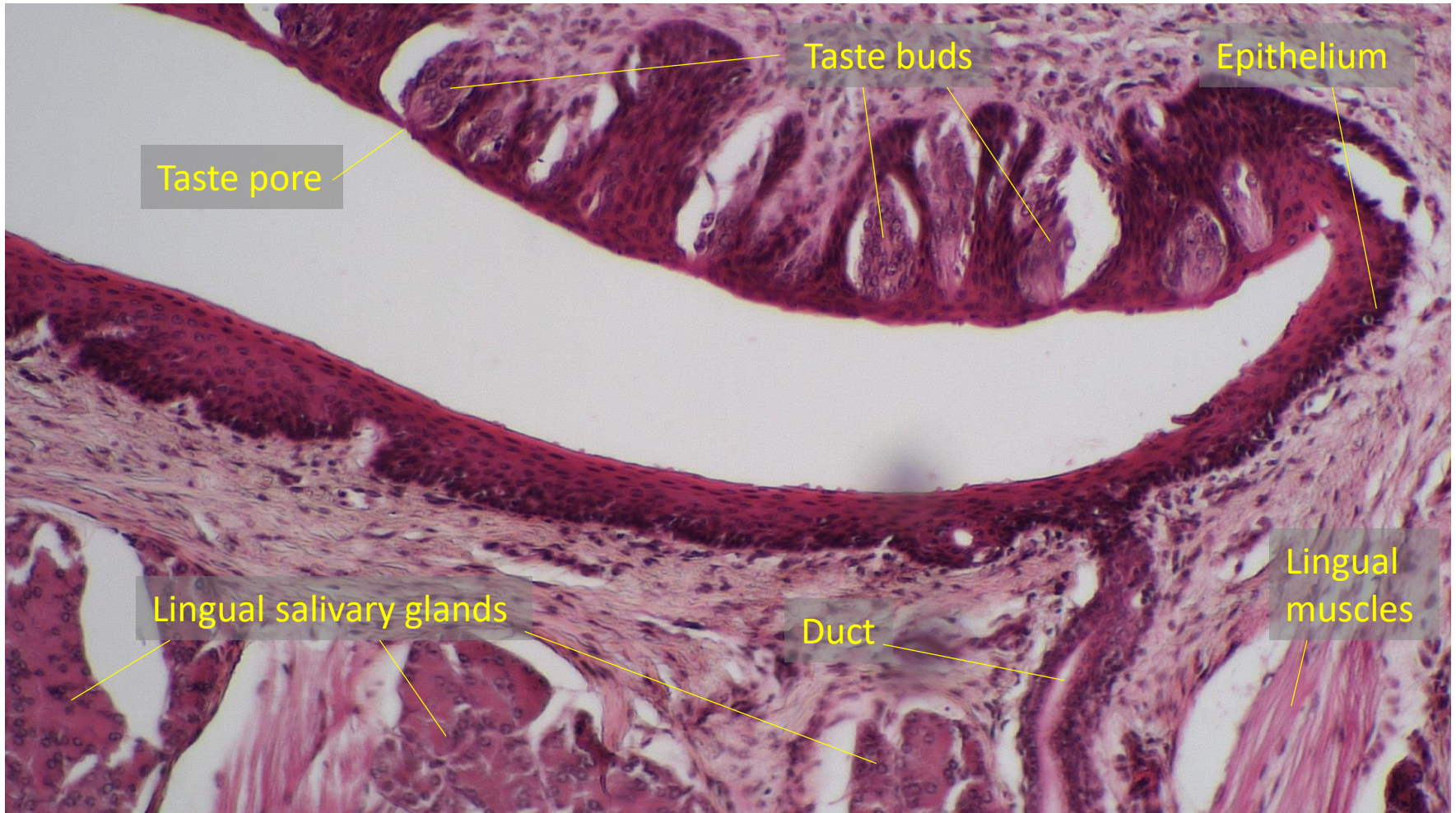

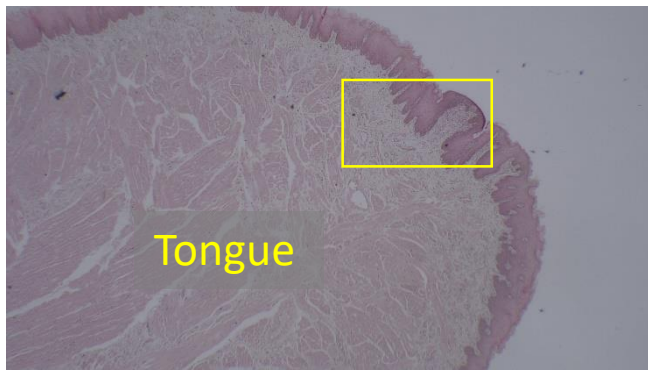

H-052, **Tongue**, Pig, H.E.

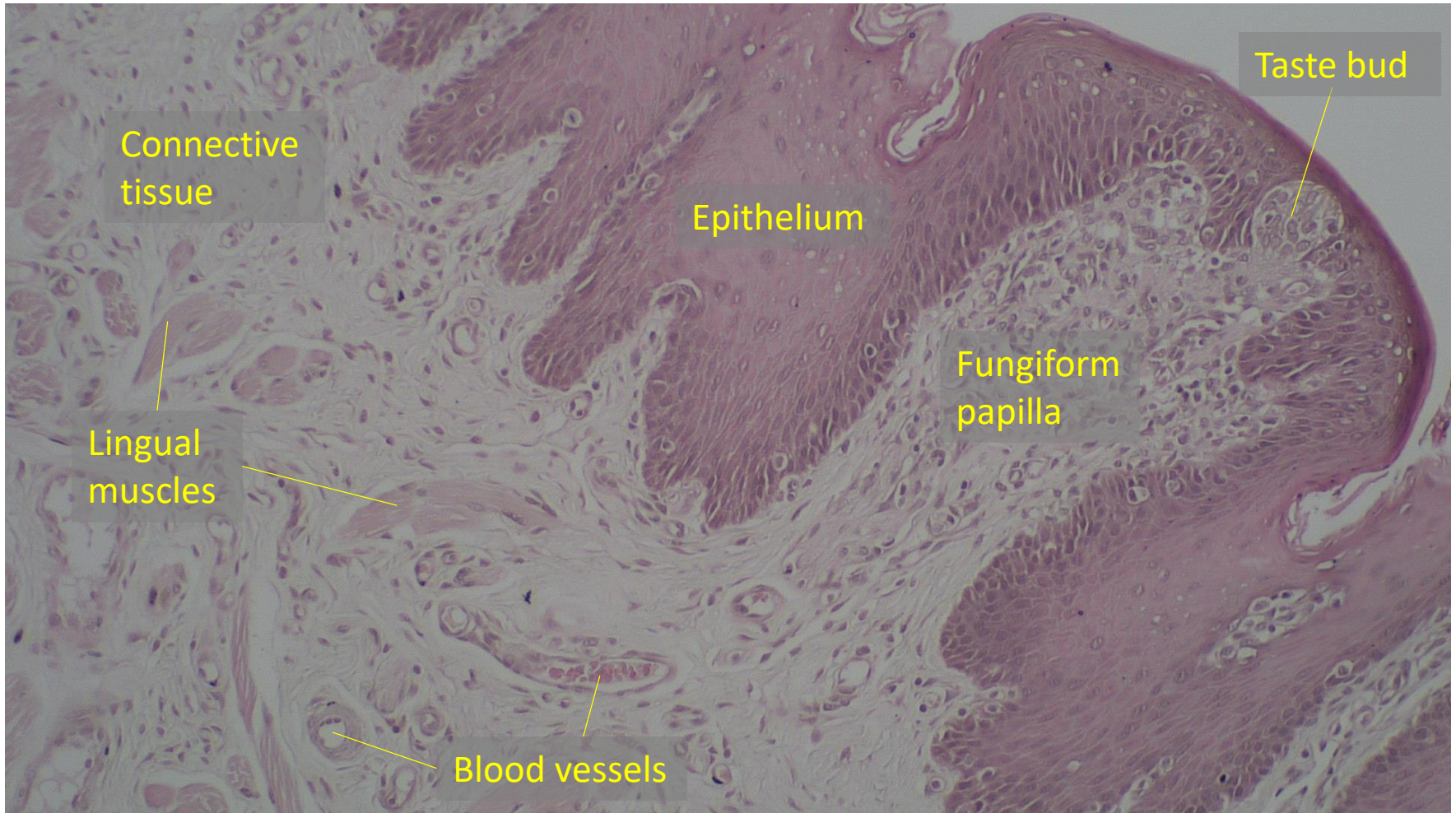

H-140, **Tongue** & jejunum, Pig, H.E.

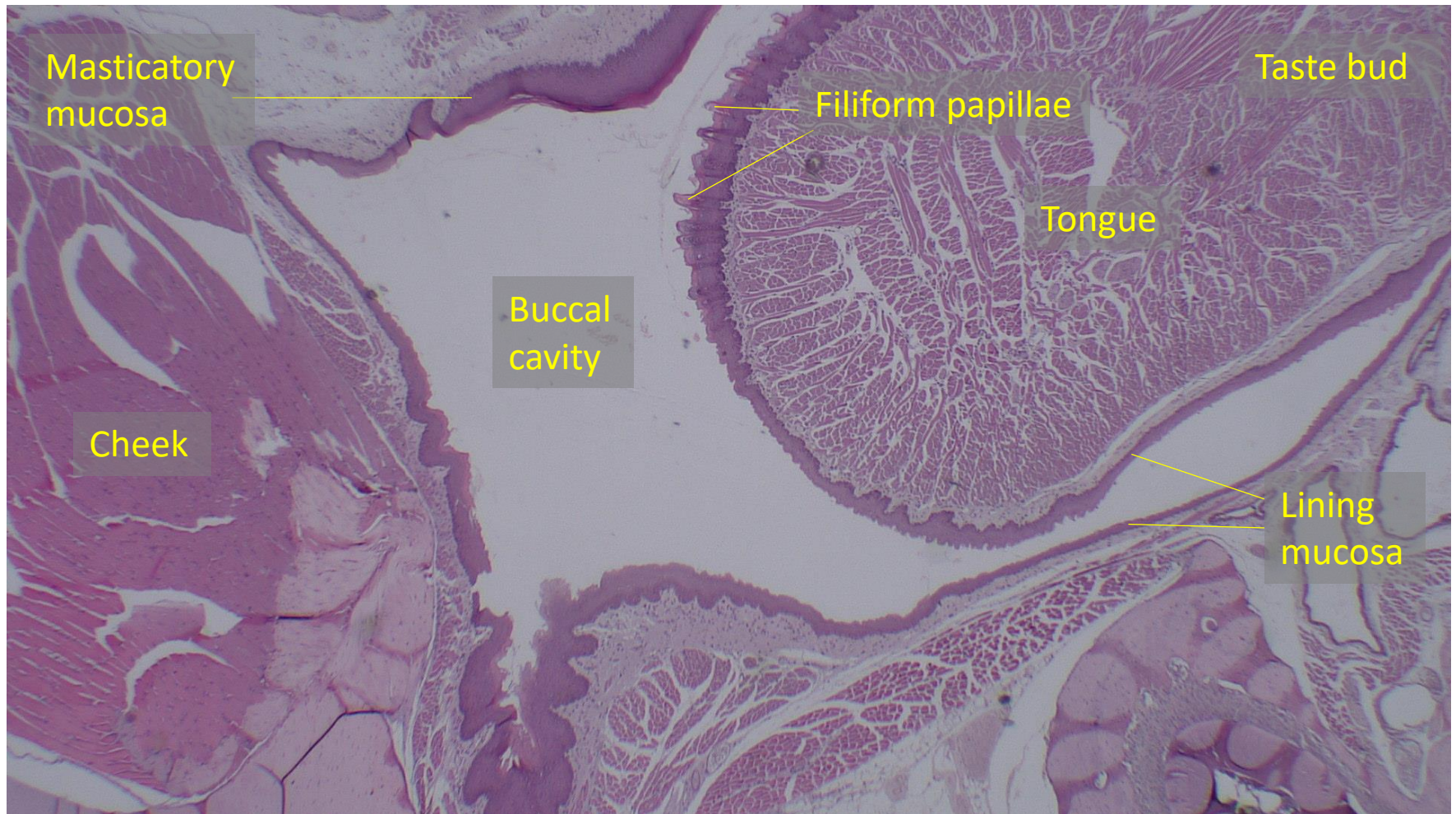

H-202, Lip & tongue, Pig, H.E.

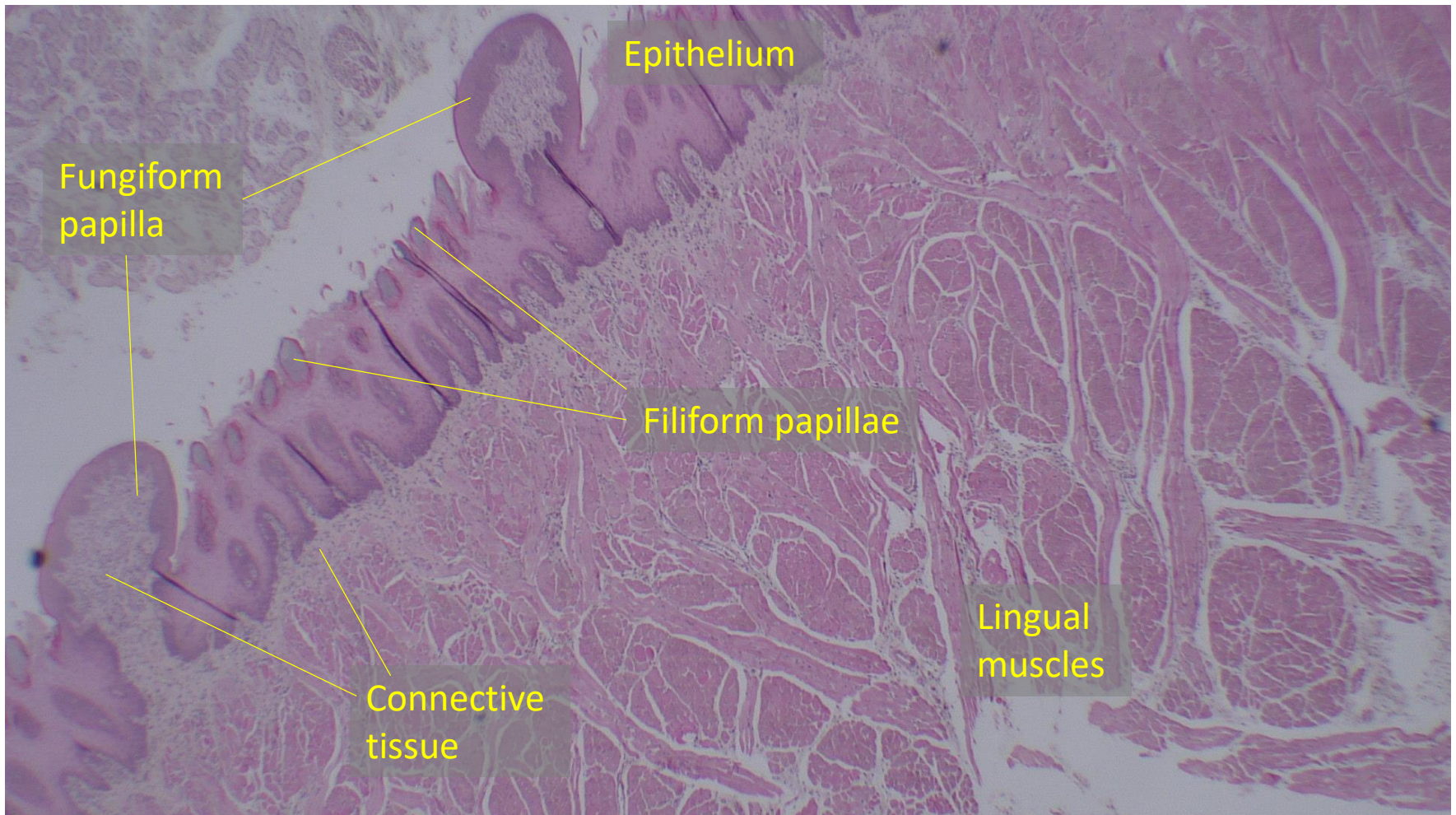

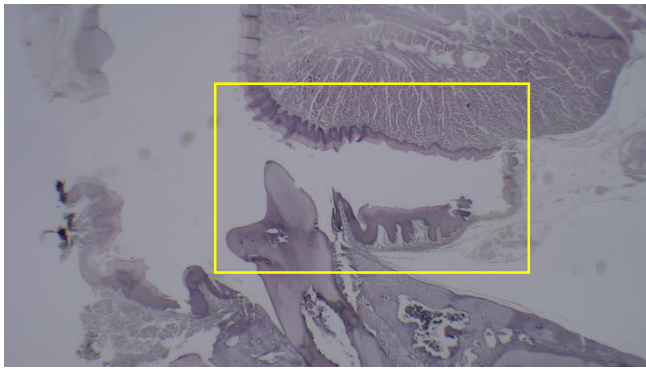

H-145, Head (auditory area), eye, lacrimal gl., **buccal** & nasal **cavity** & external ear, Rat, H.E.



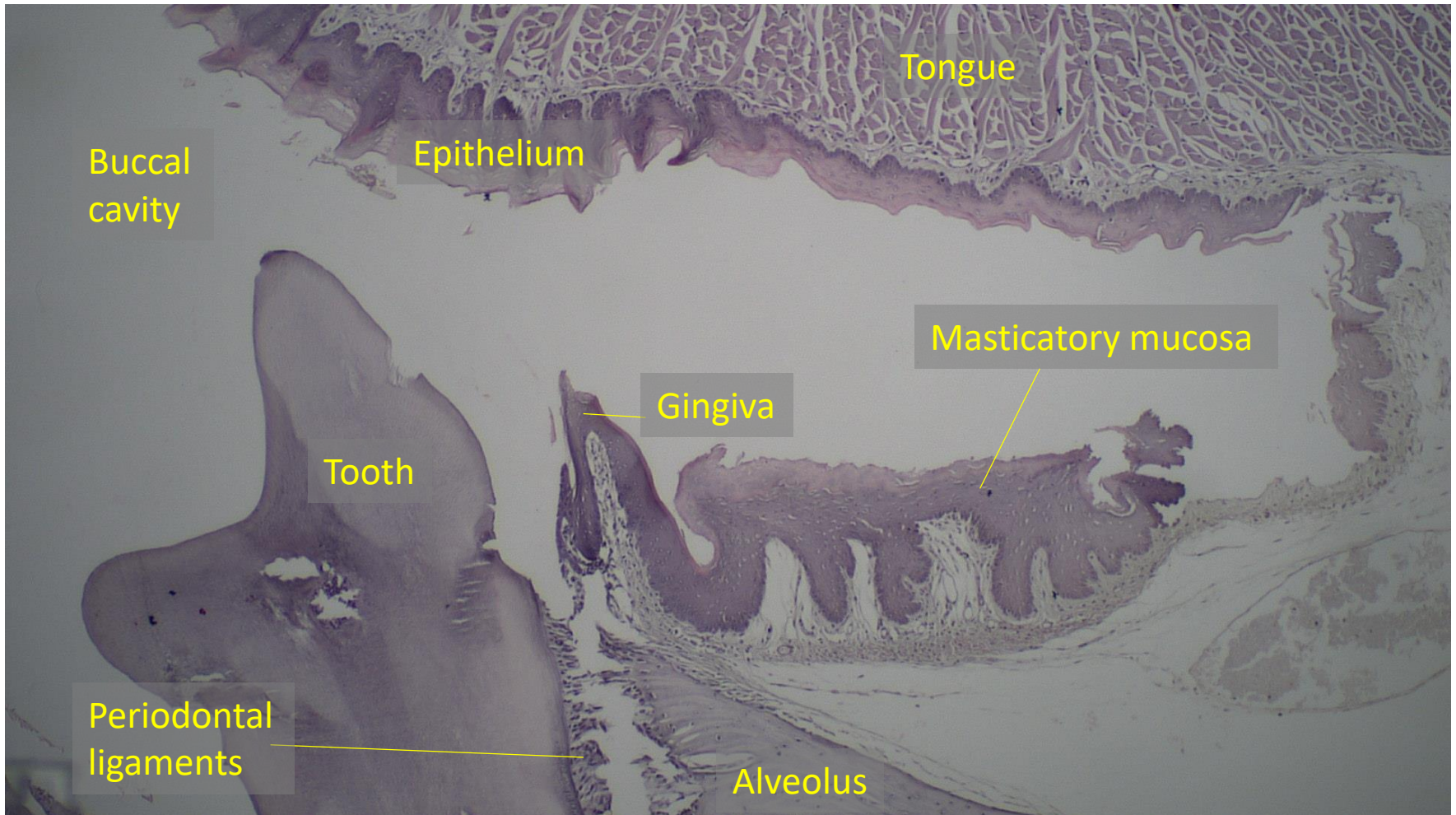

H-177, Head (c.s.), **buccal** & nasal **cavity**, Rat, H.E.



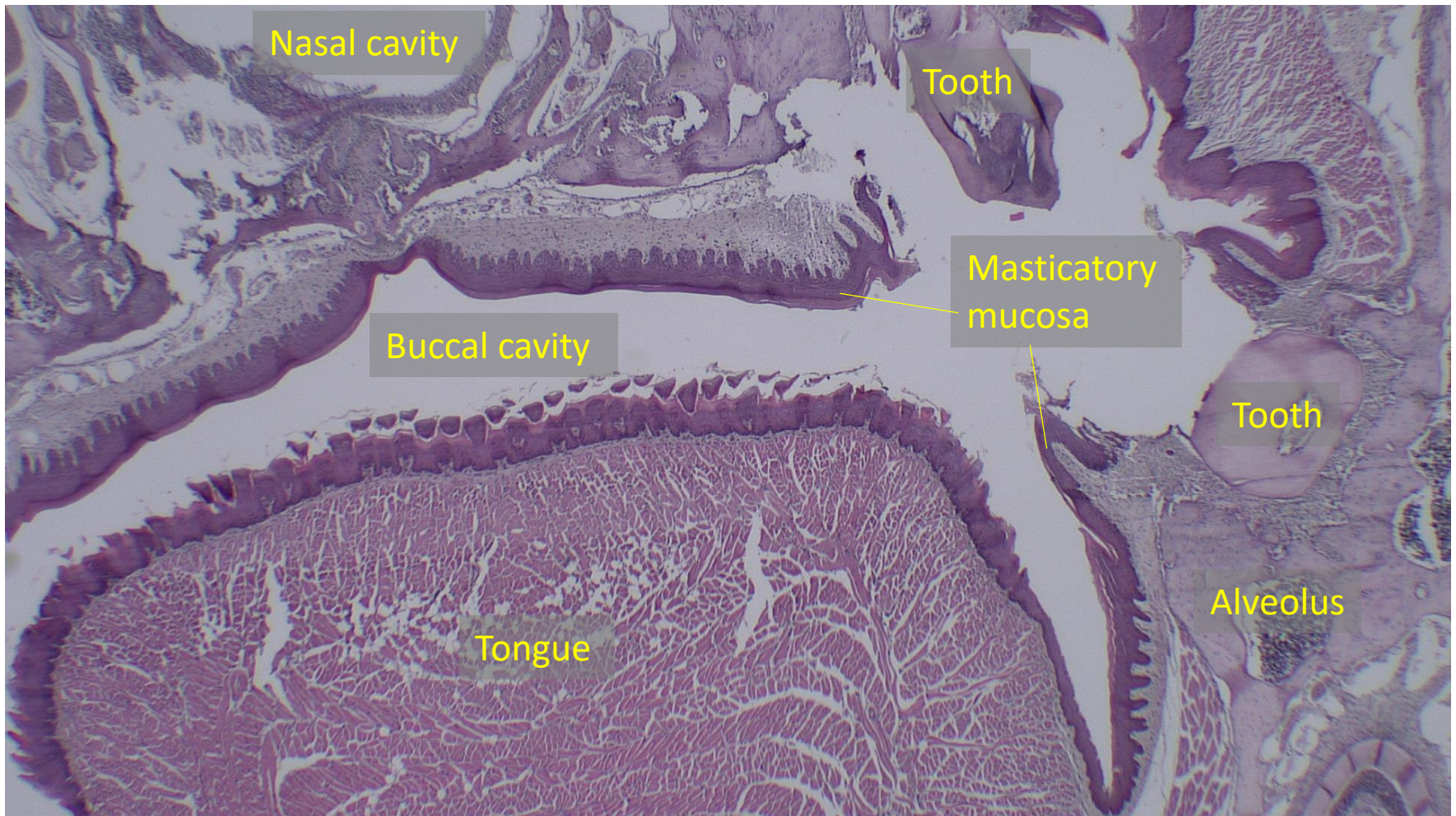

H-179, Head (c.s.), **buccal** & nasal
cavity, Rat, H.E.

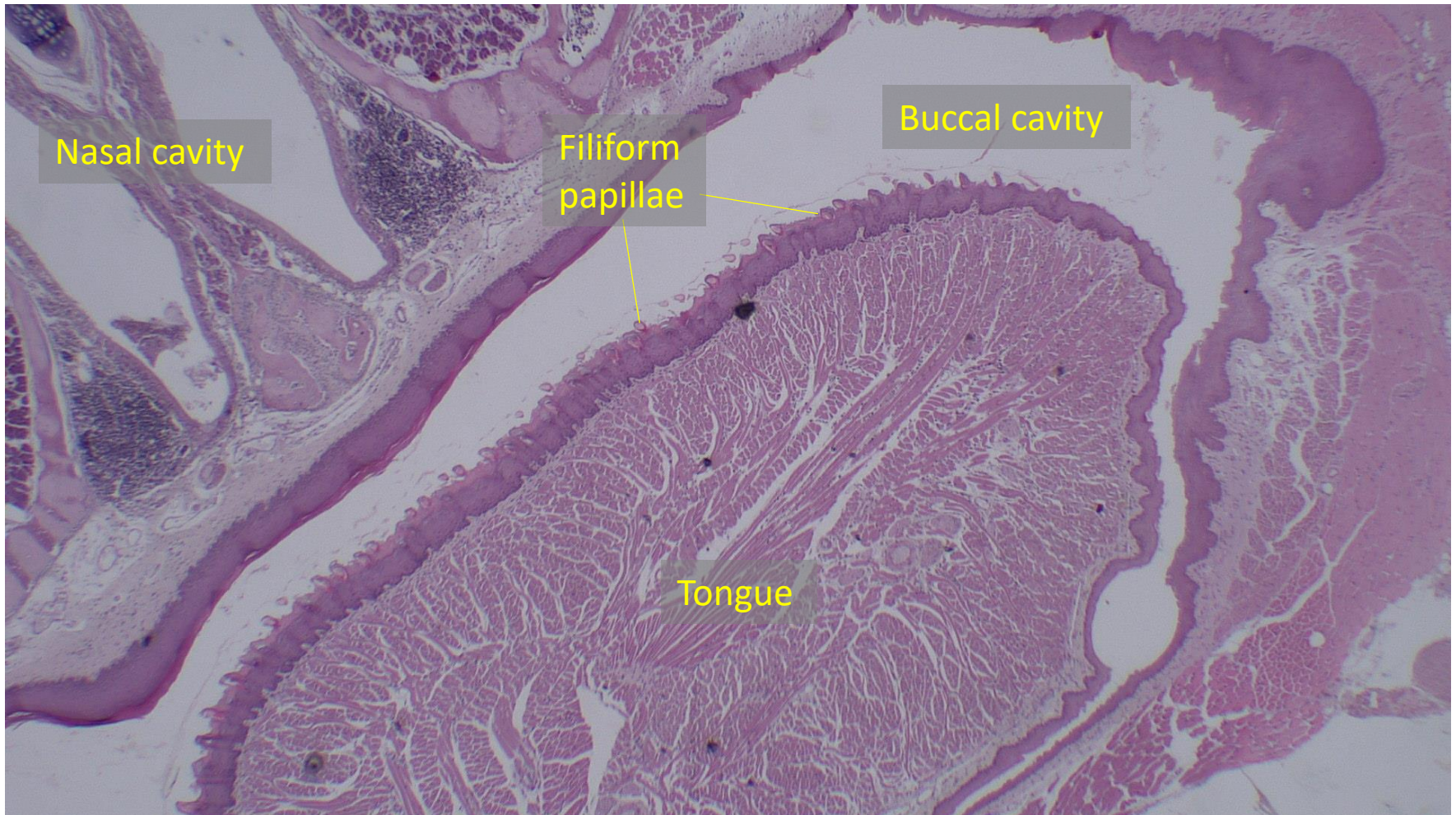

H-180, Head (through the eye),
buccal & nasal **cavity**, Rat, H.E.



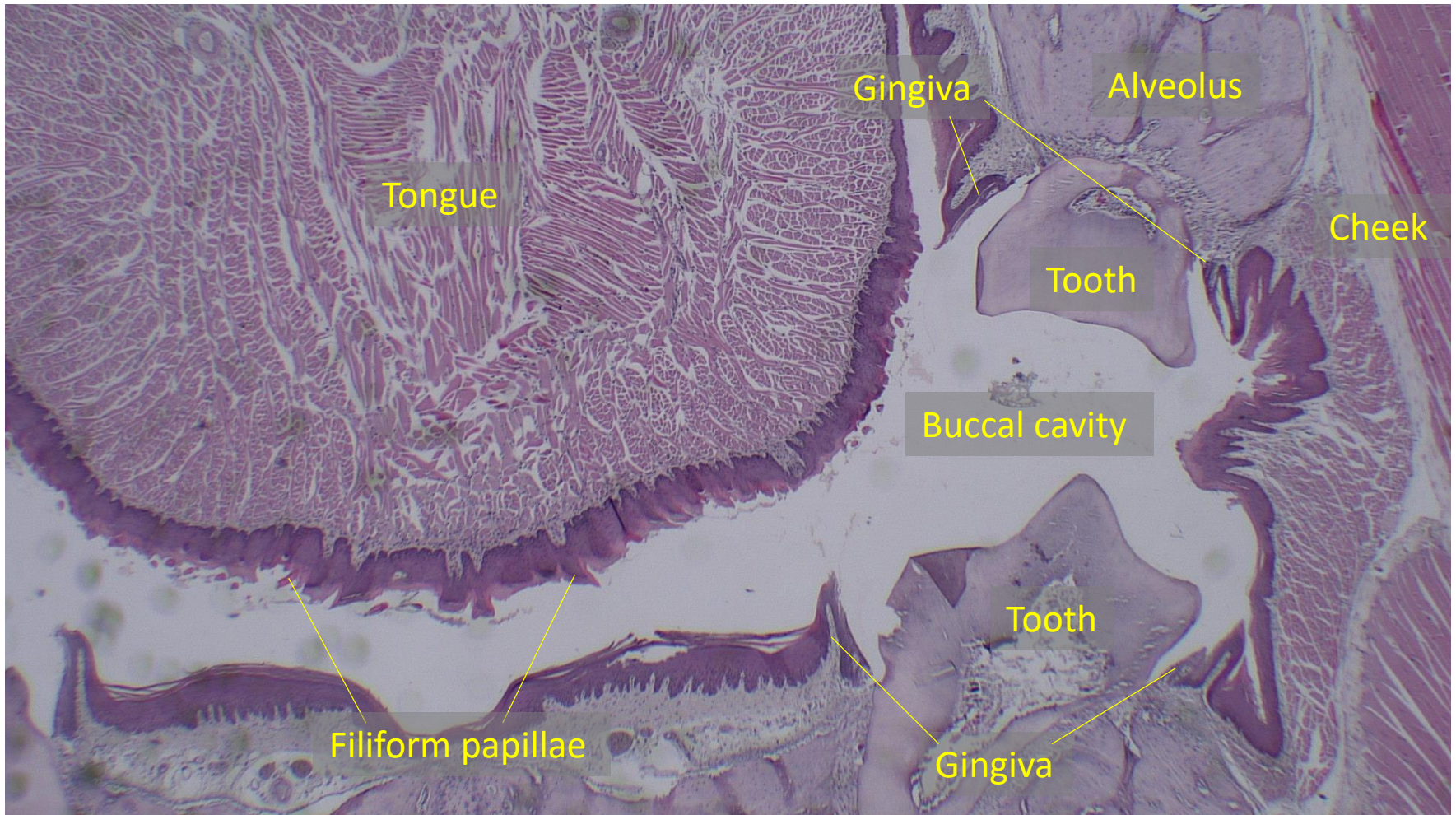

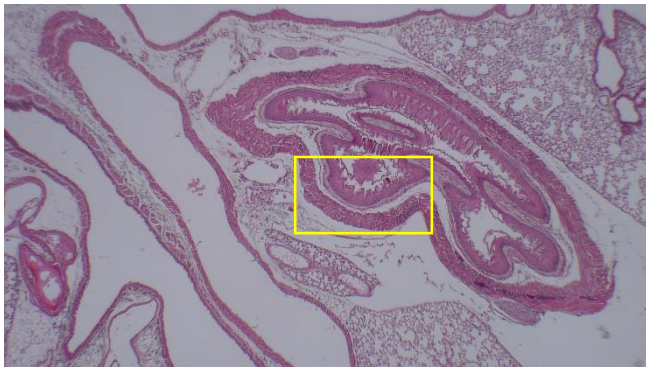

H-044, Tongue, heart, lung, **esophagus**, leg, white and brown adipose tissue, Rat, H.E.



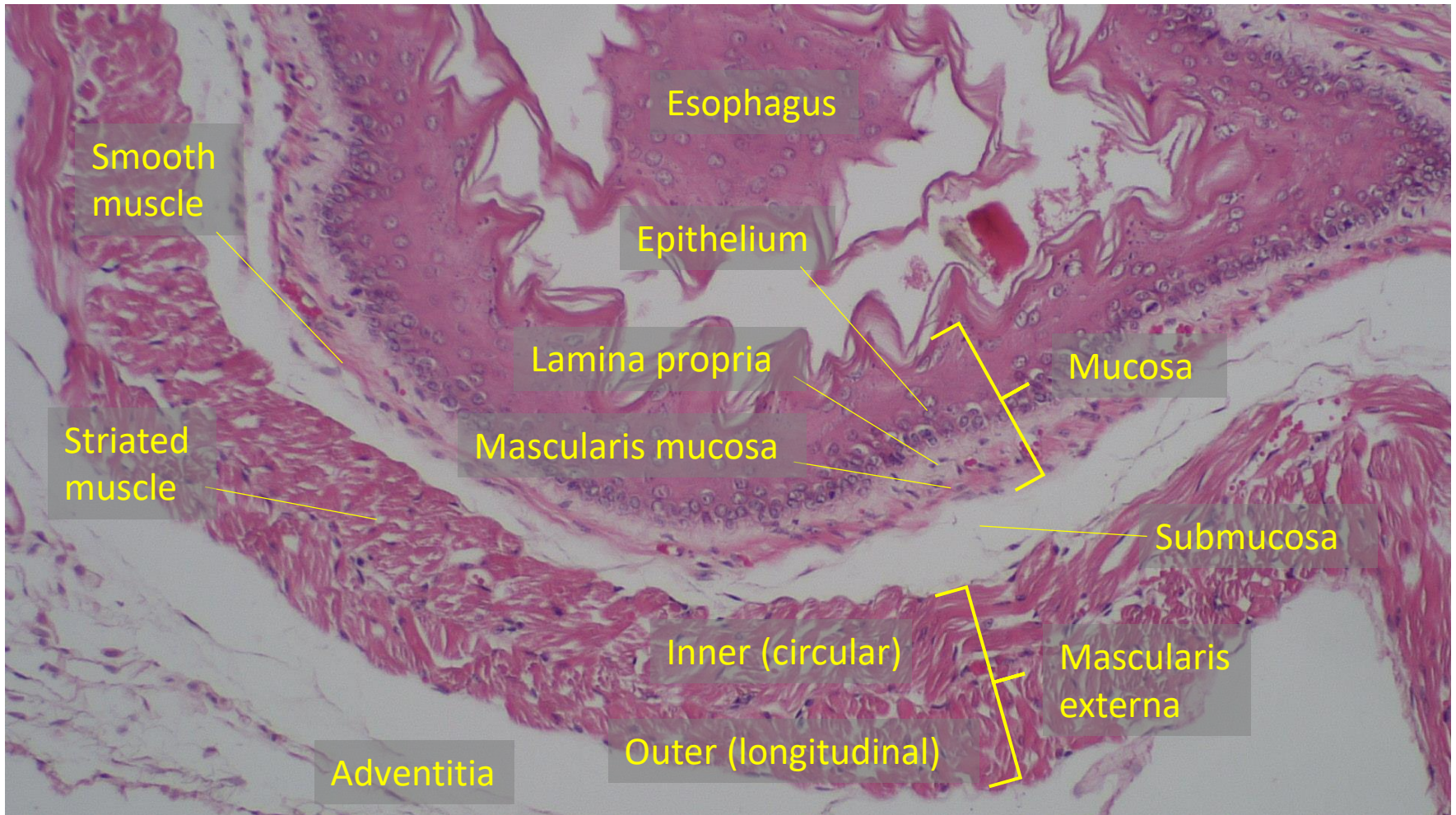

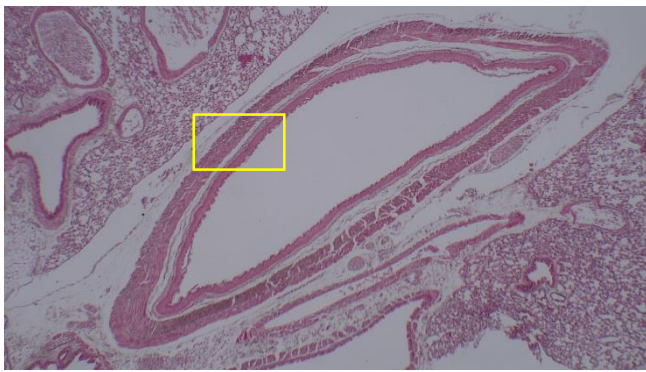

H-066, Heart, lung, **esophagus**, leg, parathyroid gland, white & brown adipose tissue, Rat, H.E.



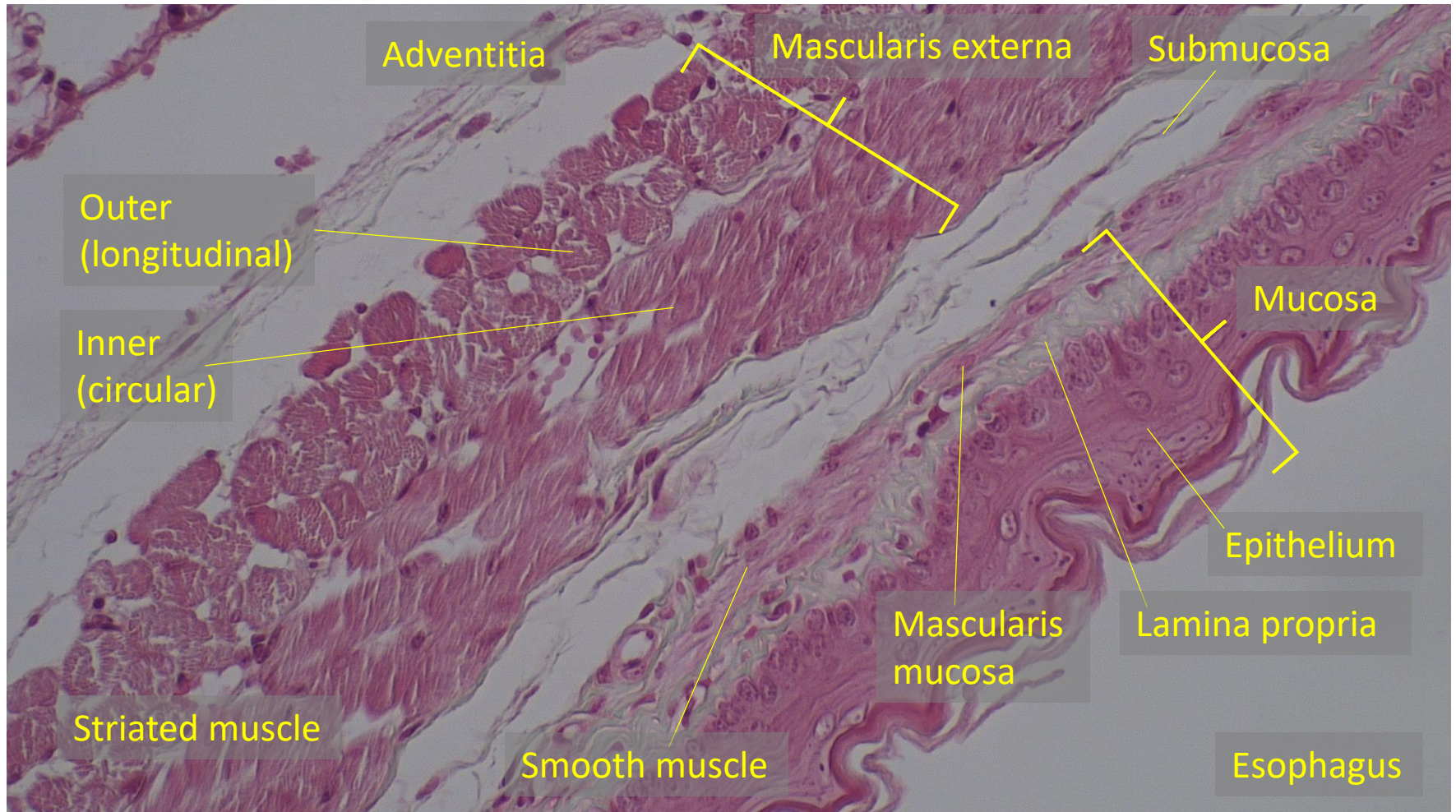

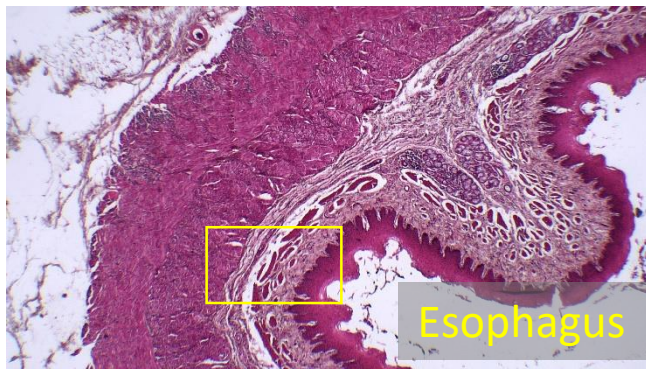

H-105, Esophagus, Pig, H.E.

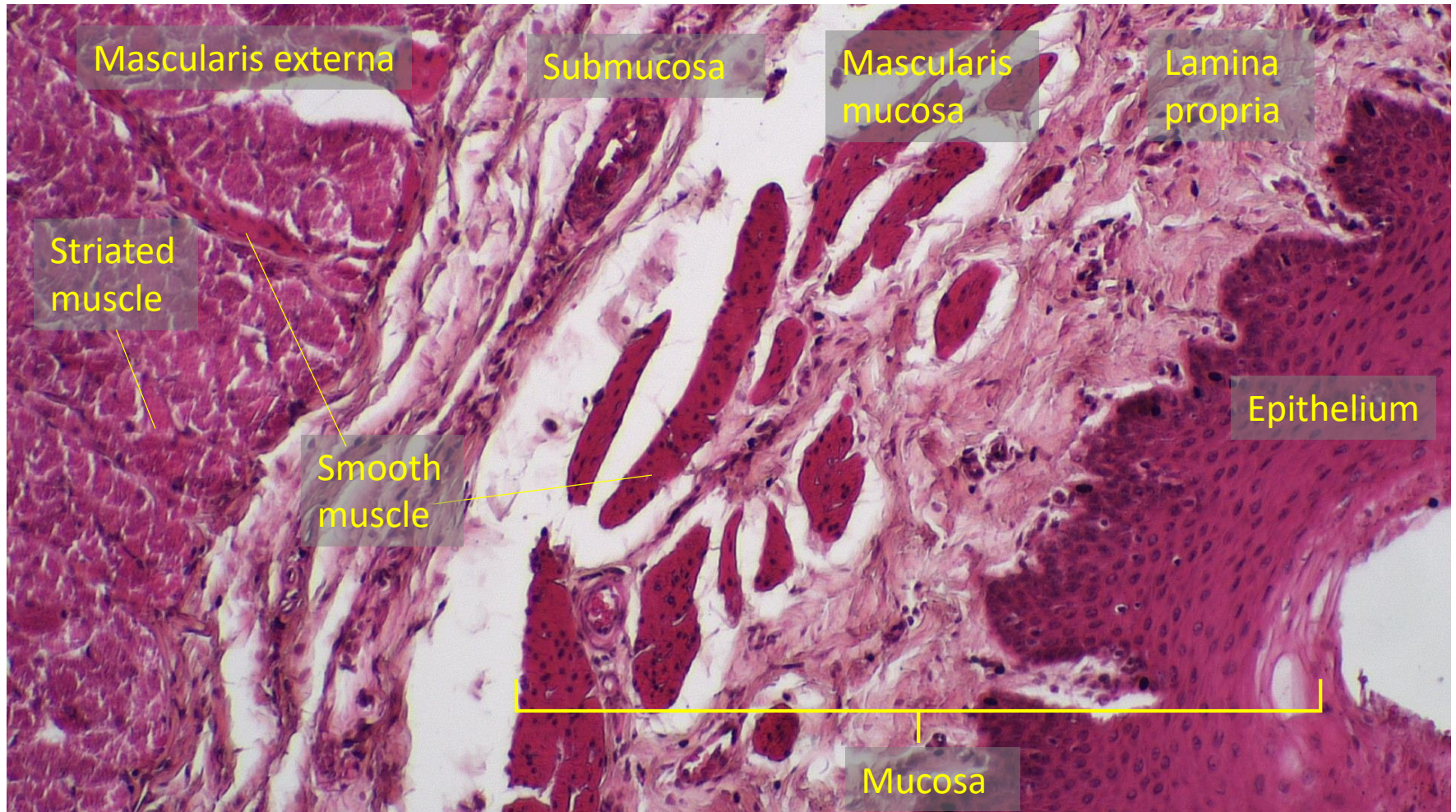

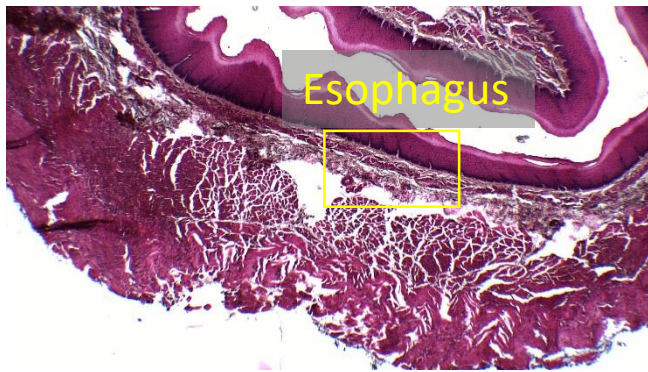

H-110, **Esophagus**, Goat, H.E.



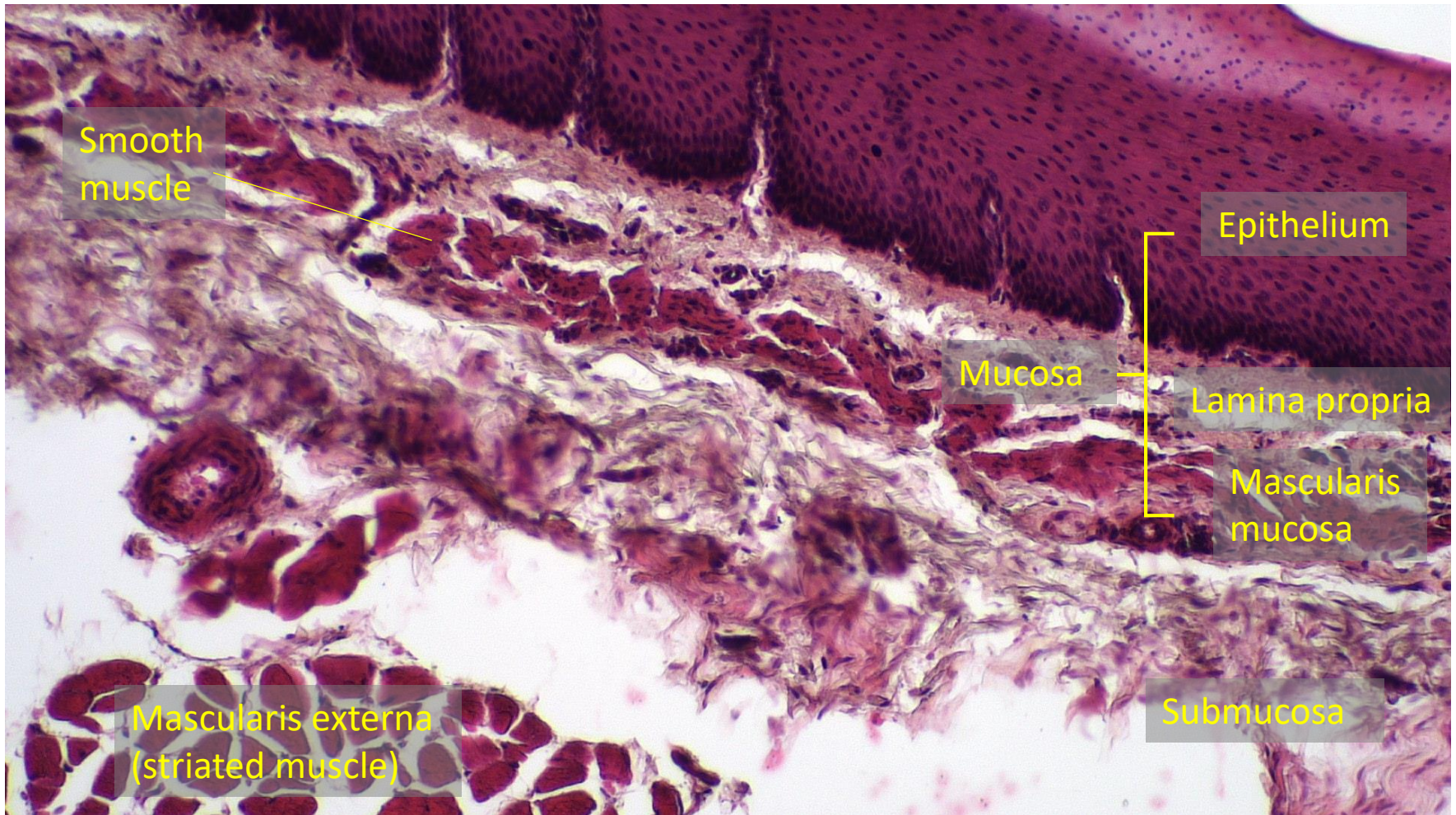

H-203, **Esophagus**,
cardia & stomach,
Pig, H.E.

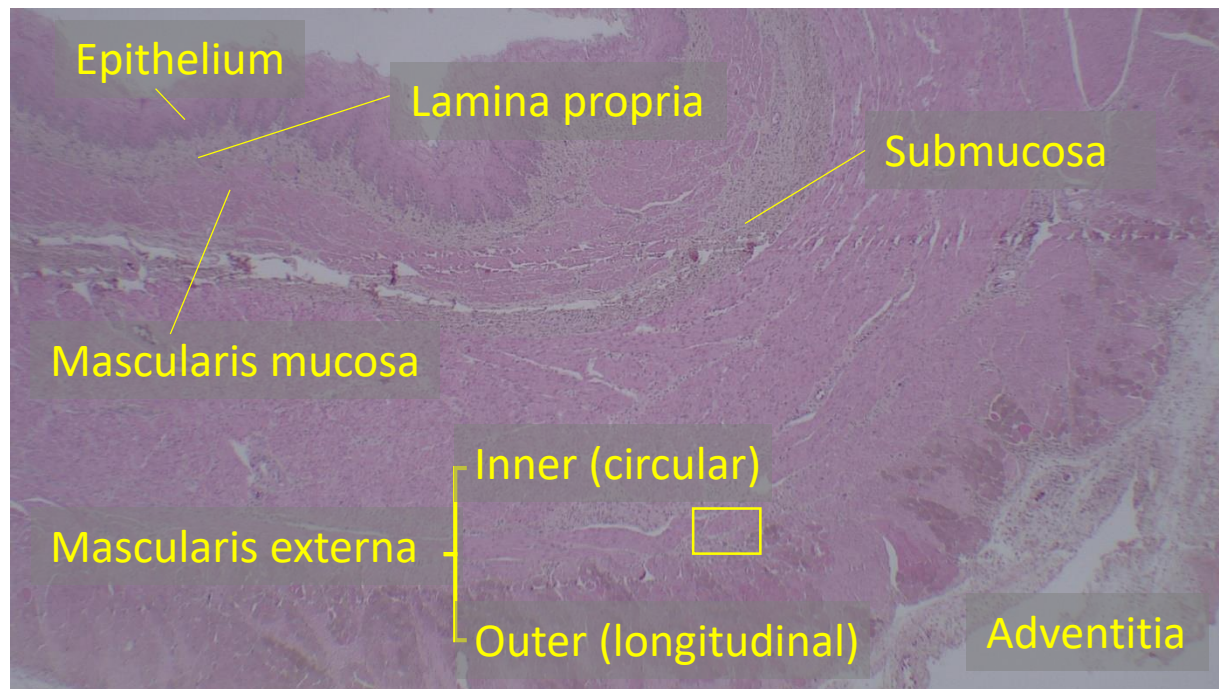

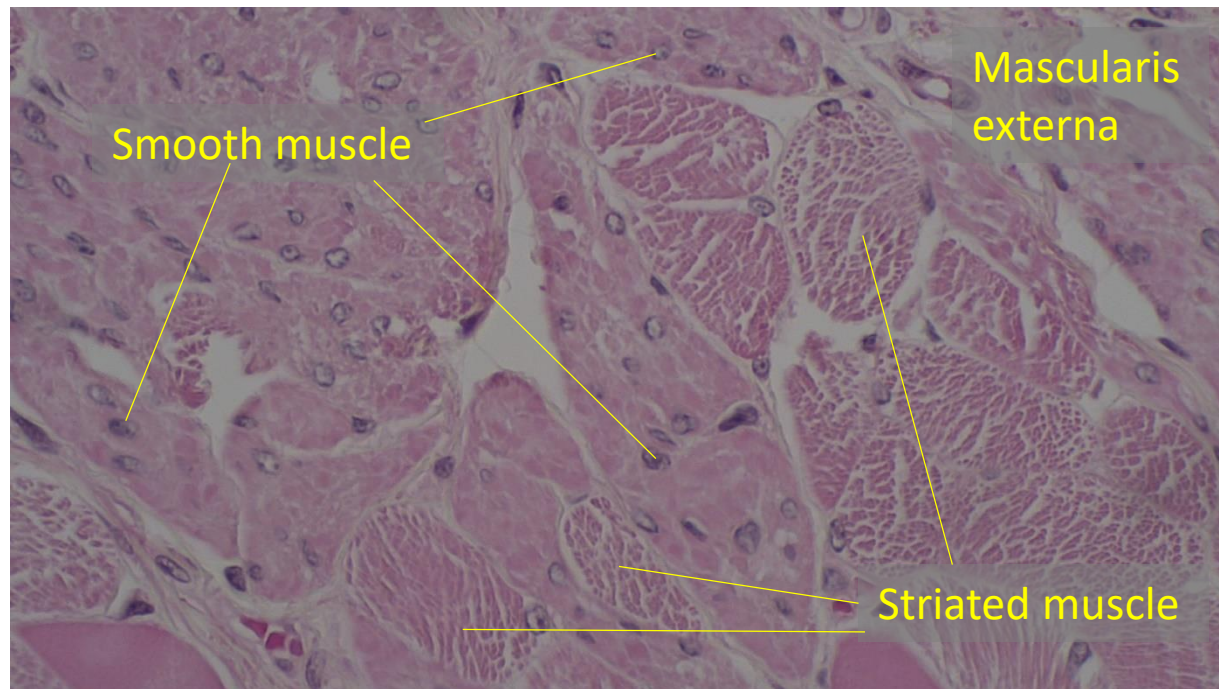

Reticulum



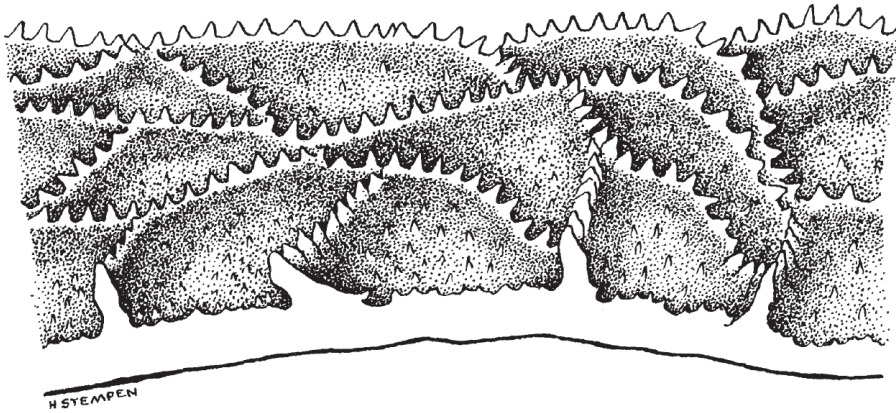

Honeycomb compartments (conical papillae)

Rumen



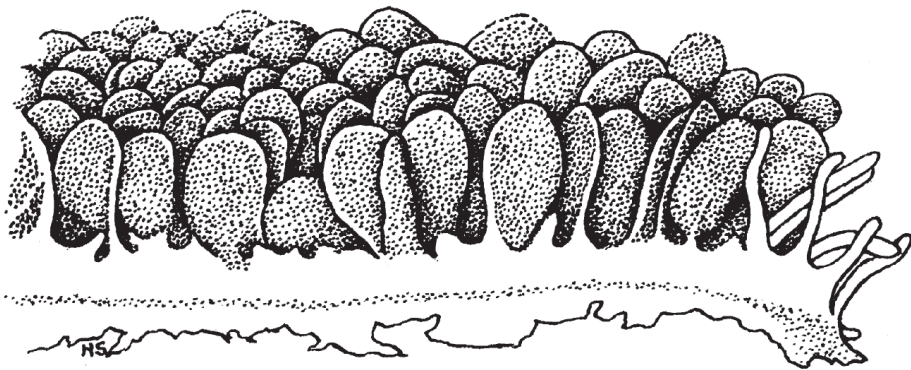

Paddle-shaped papillae

Ruminant stomach

Omasum



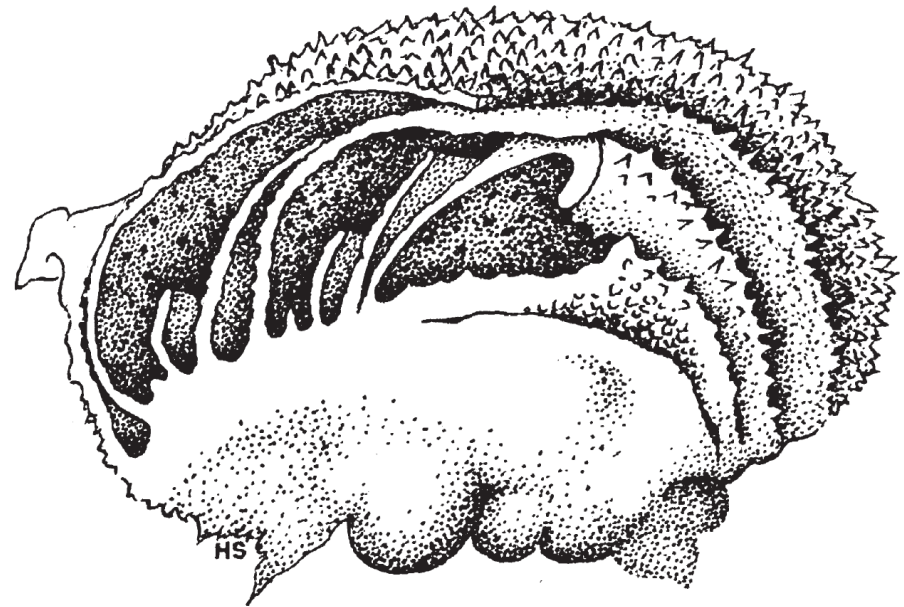

Laminae (folds) of different sizes extend from the wall (like the pages of a book)



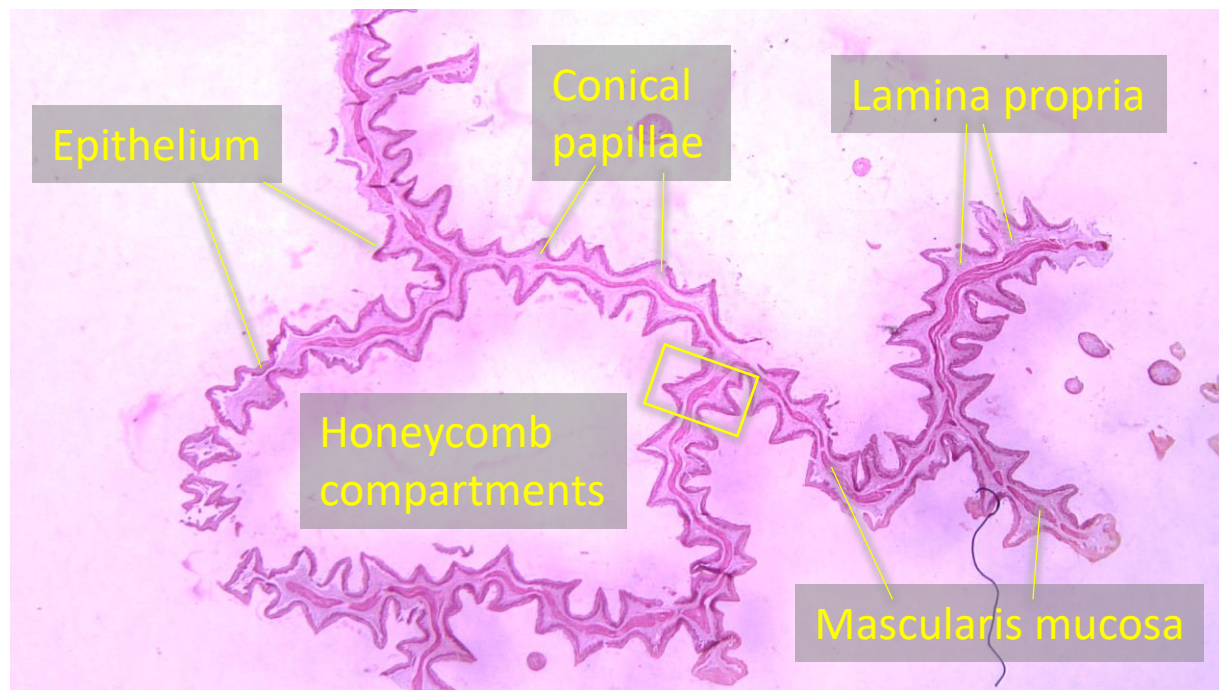

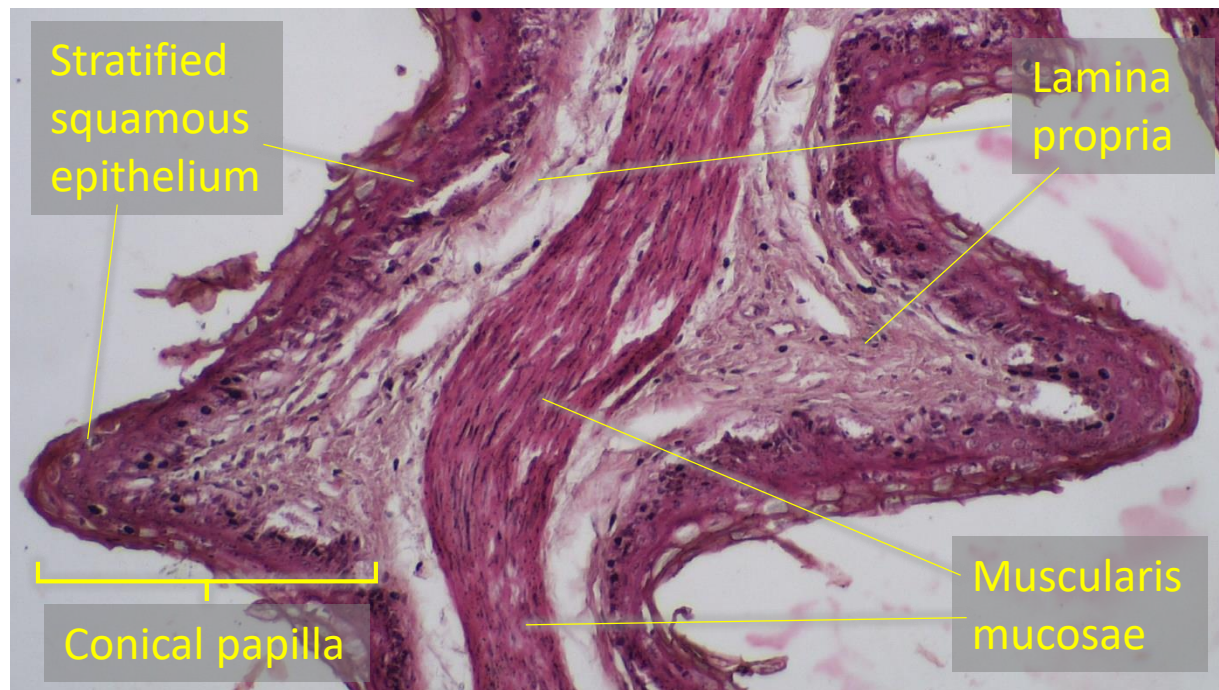

H-113, Reticulum
(c.s.), Goat, H.E.

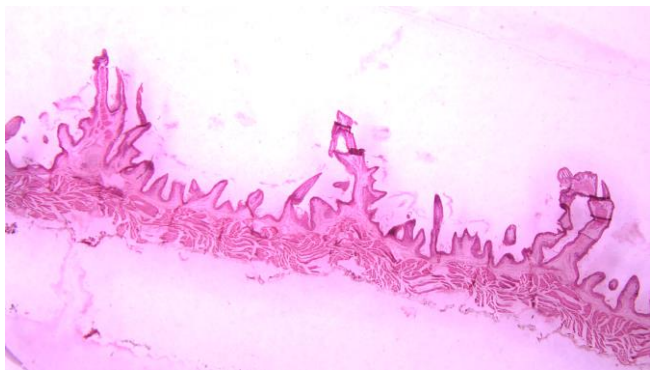

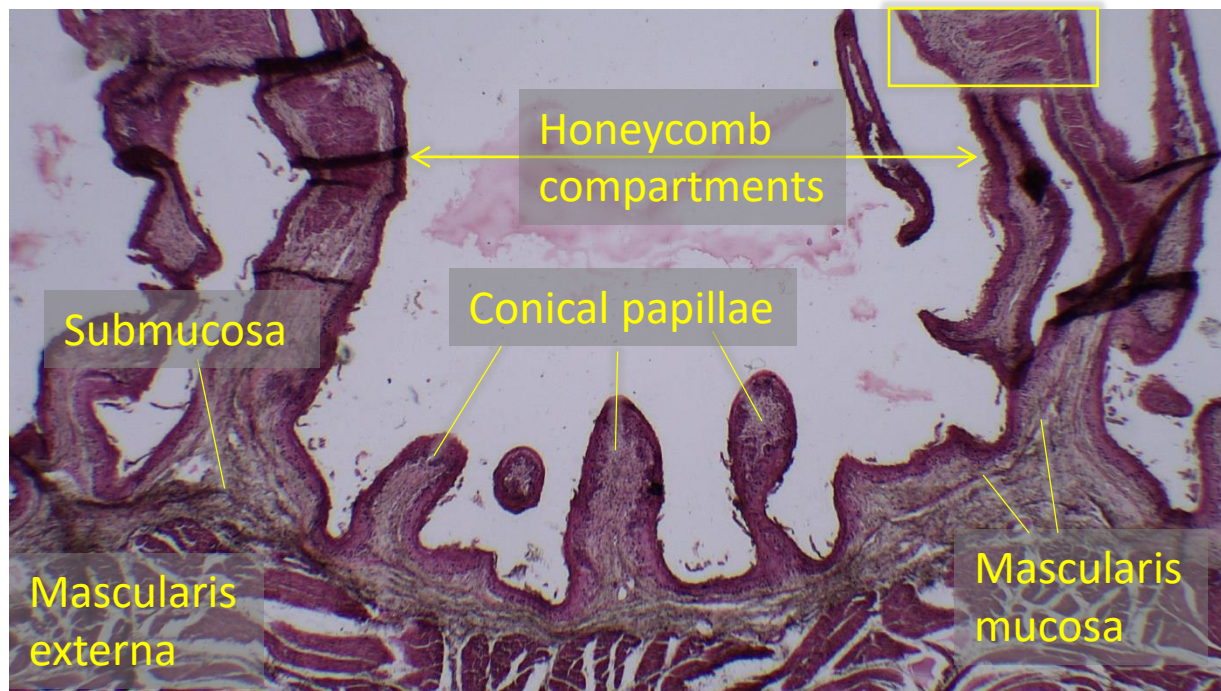

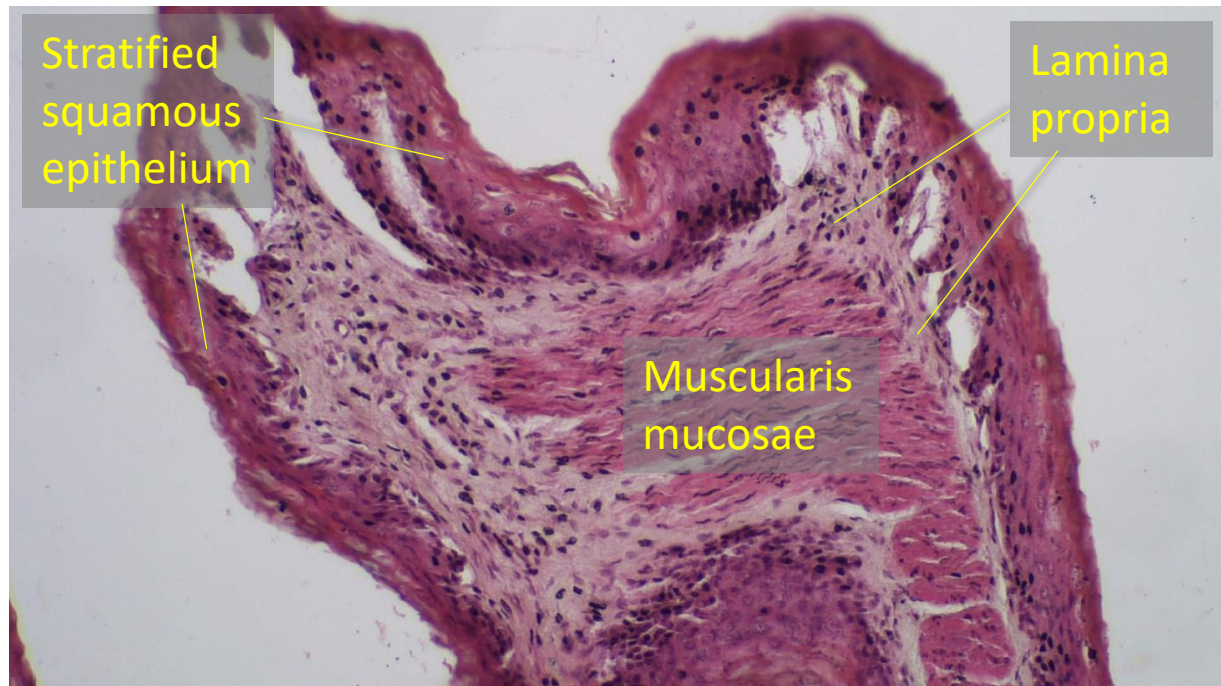

H-118, Reticulum,
Goat, H.E.

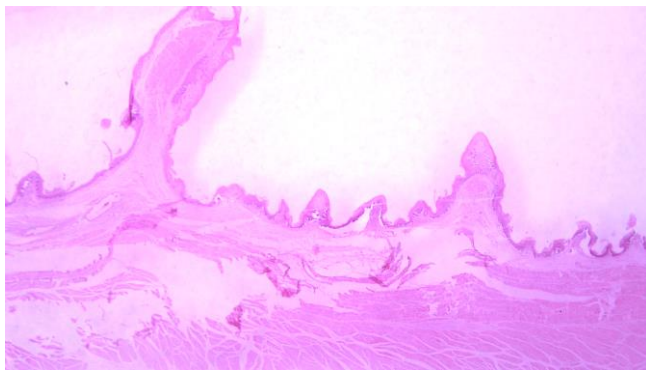

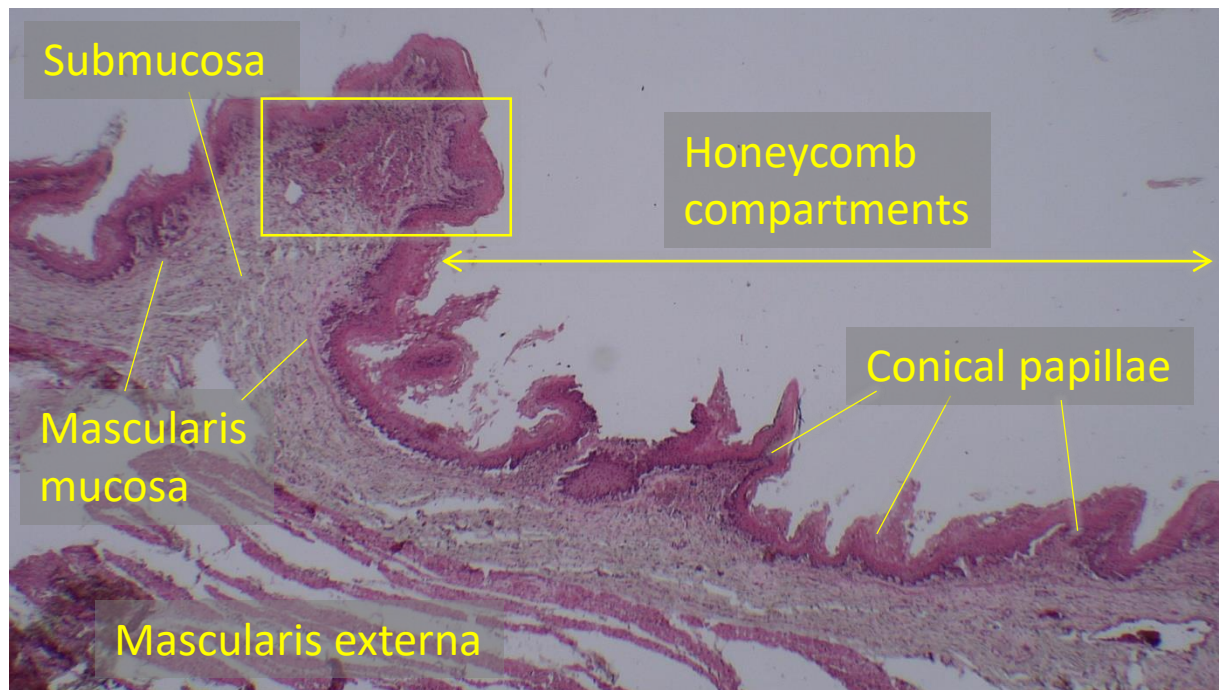

H-189, Rumen &
reticulum,
Antelope, H.E.



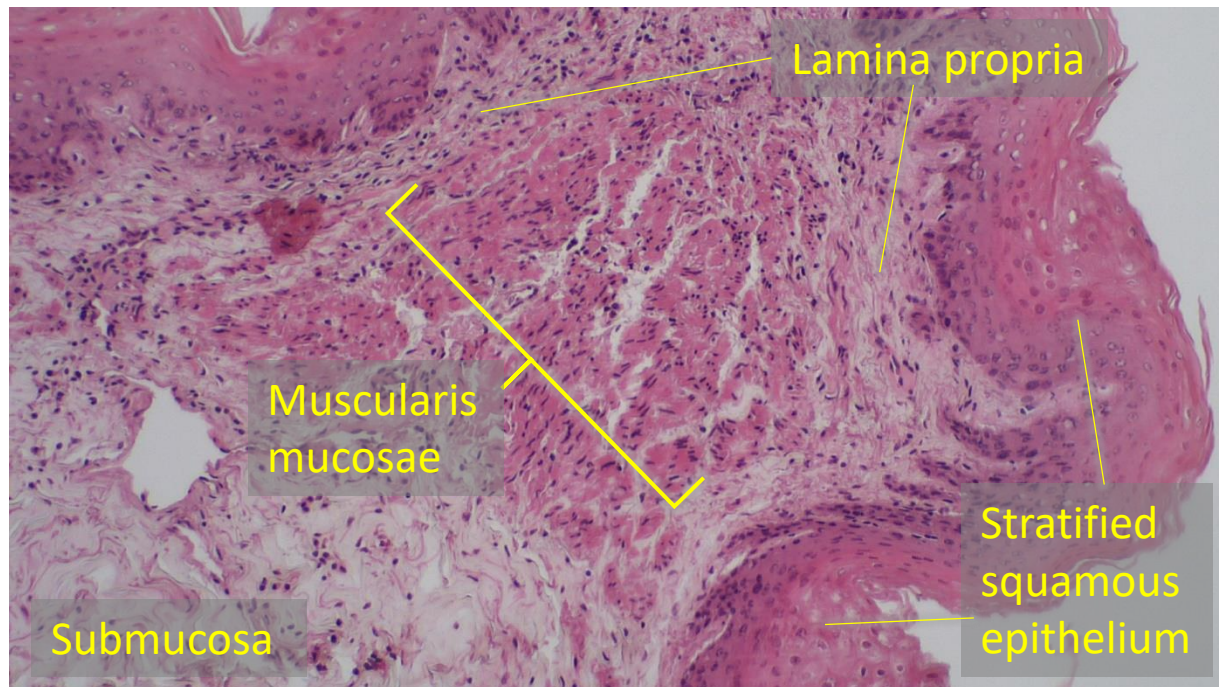

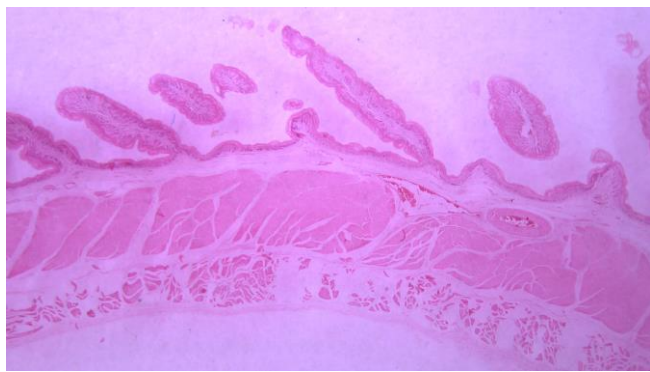

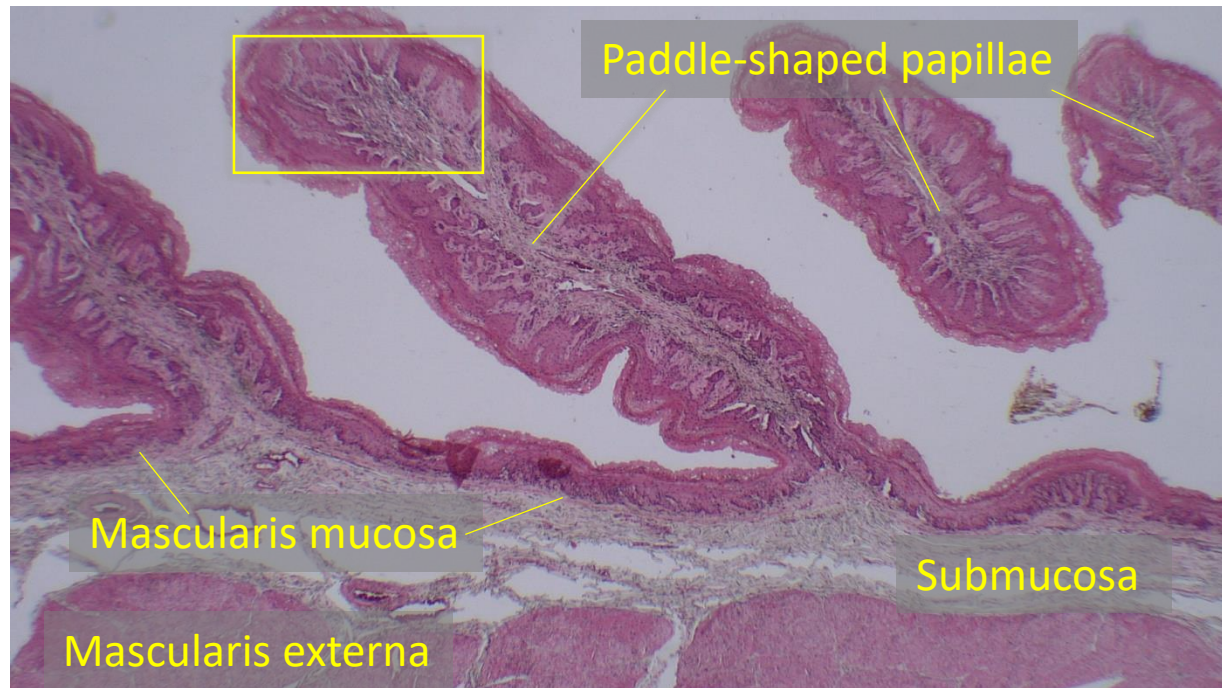

H-189, Rumen & reticulum,
Antelope, H.E.



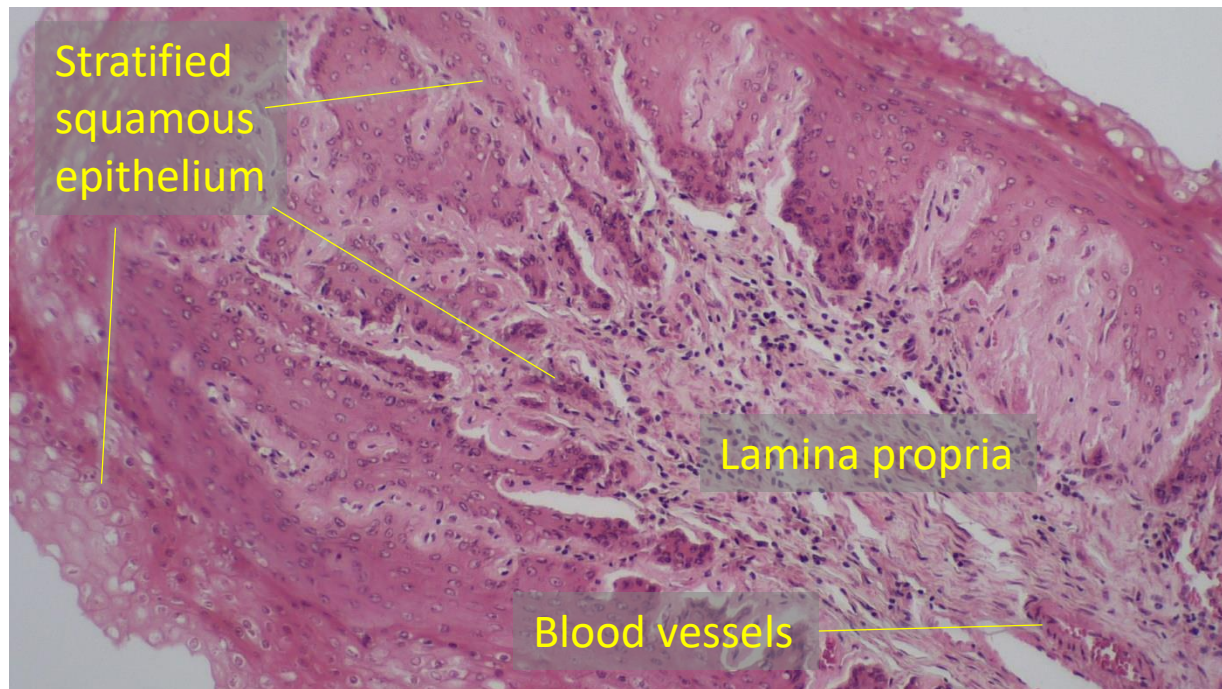

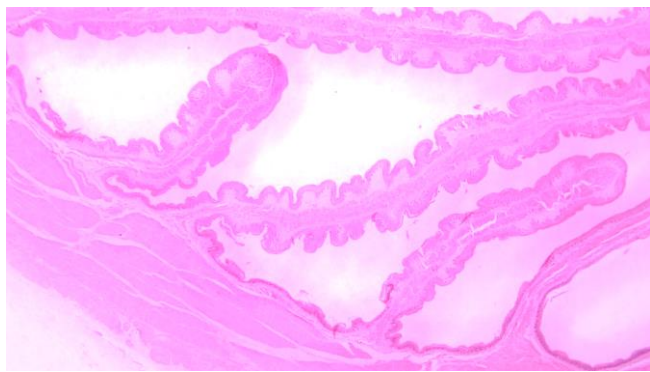

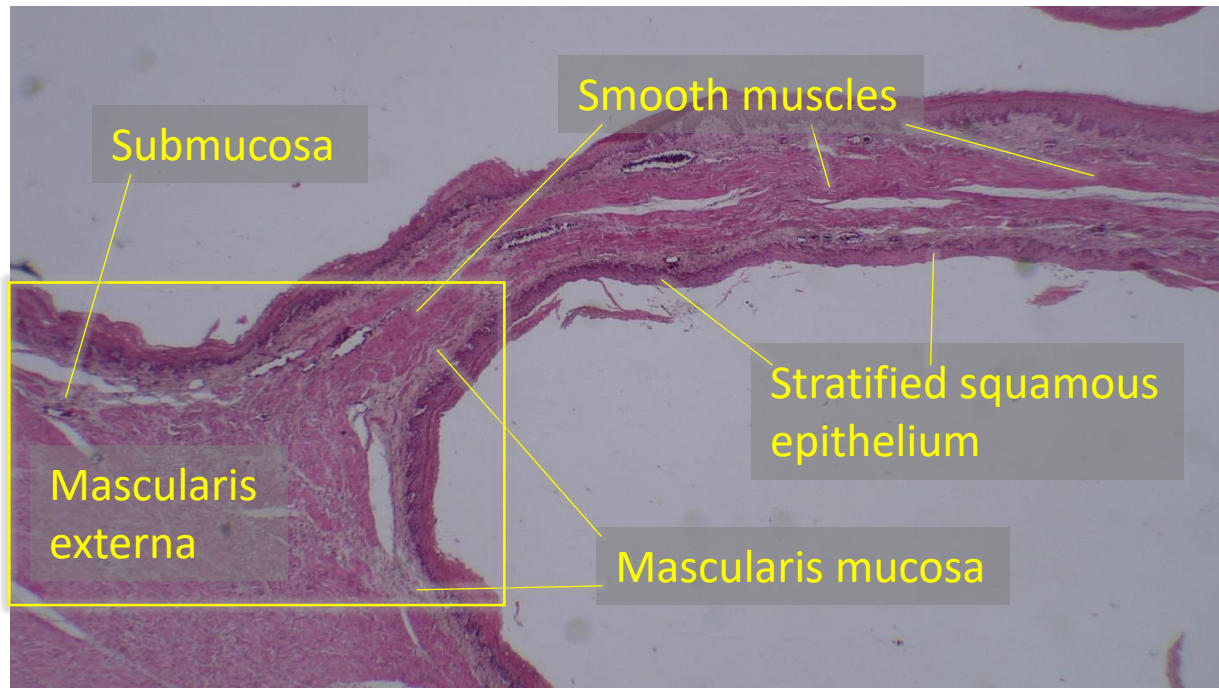

H-190, **Omasum**
& abomasum,
Antelope, H.E.



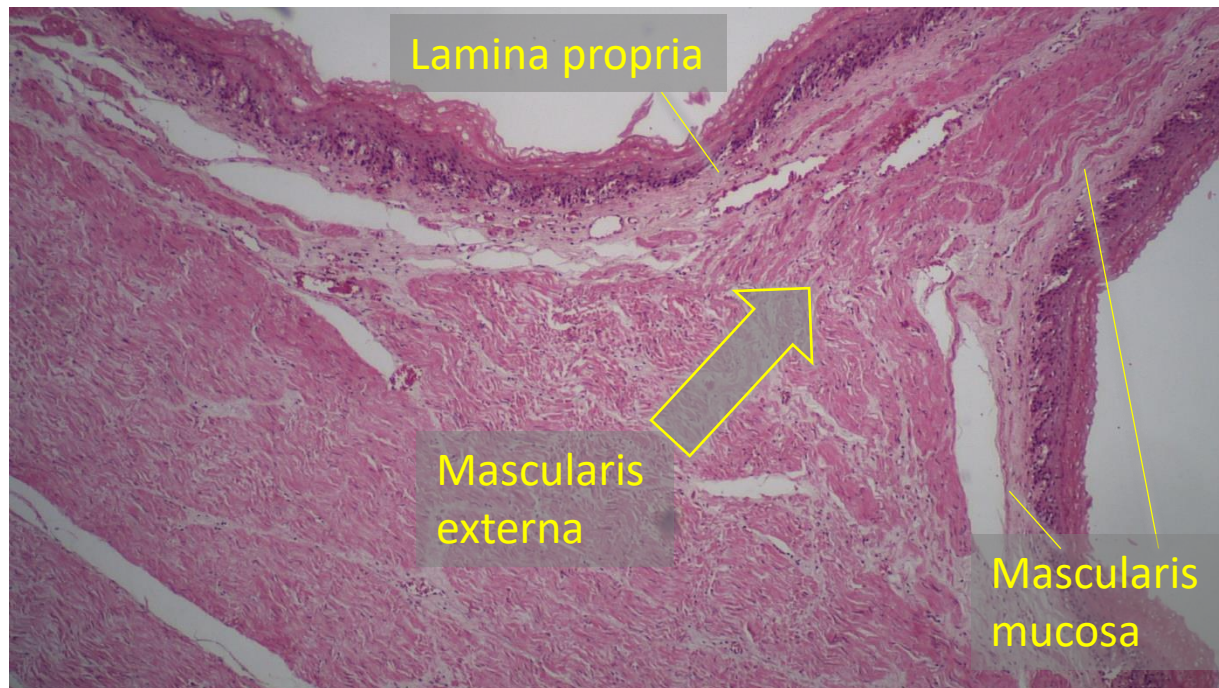

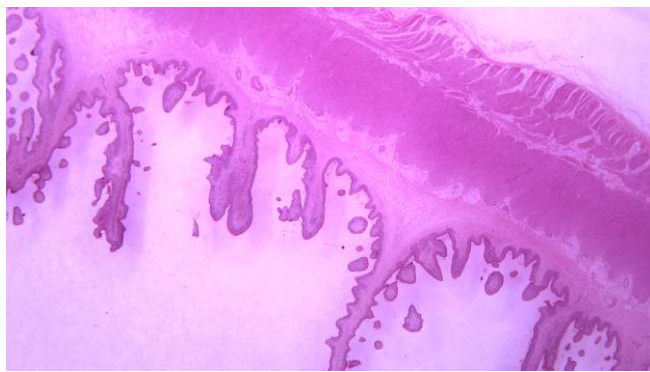

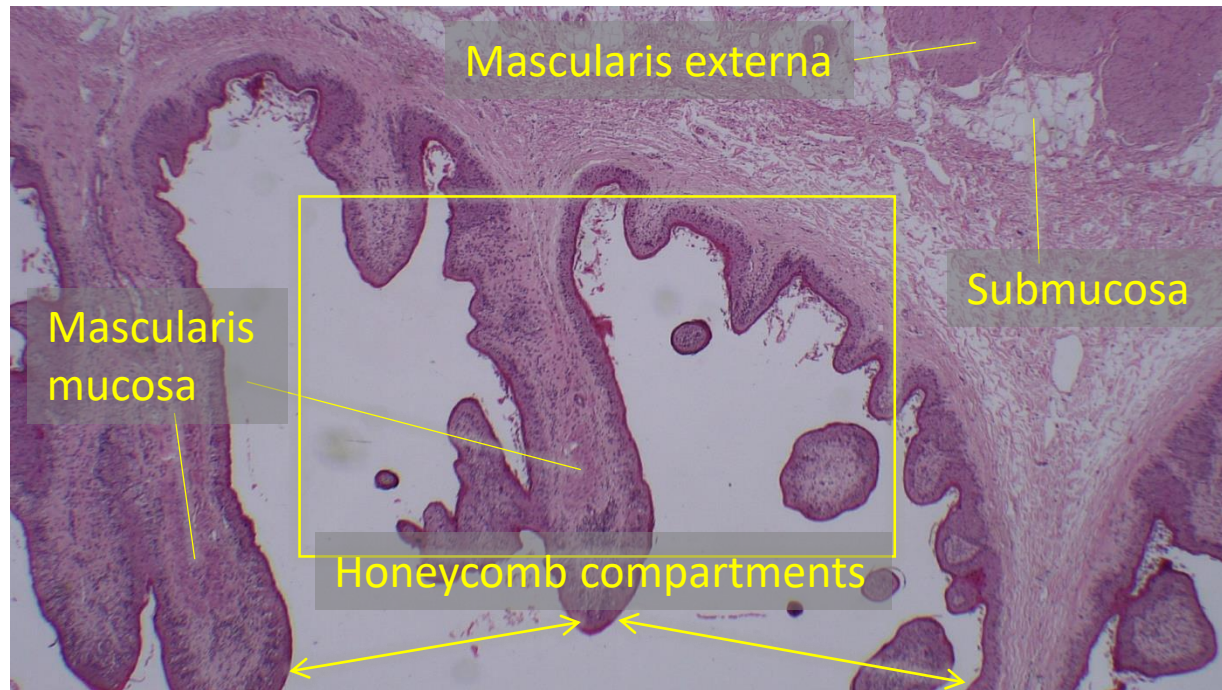

H-232, Rumen & reticulum, Bovine, H.E.





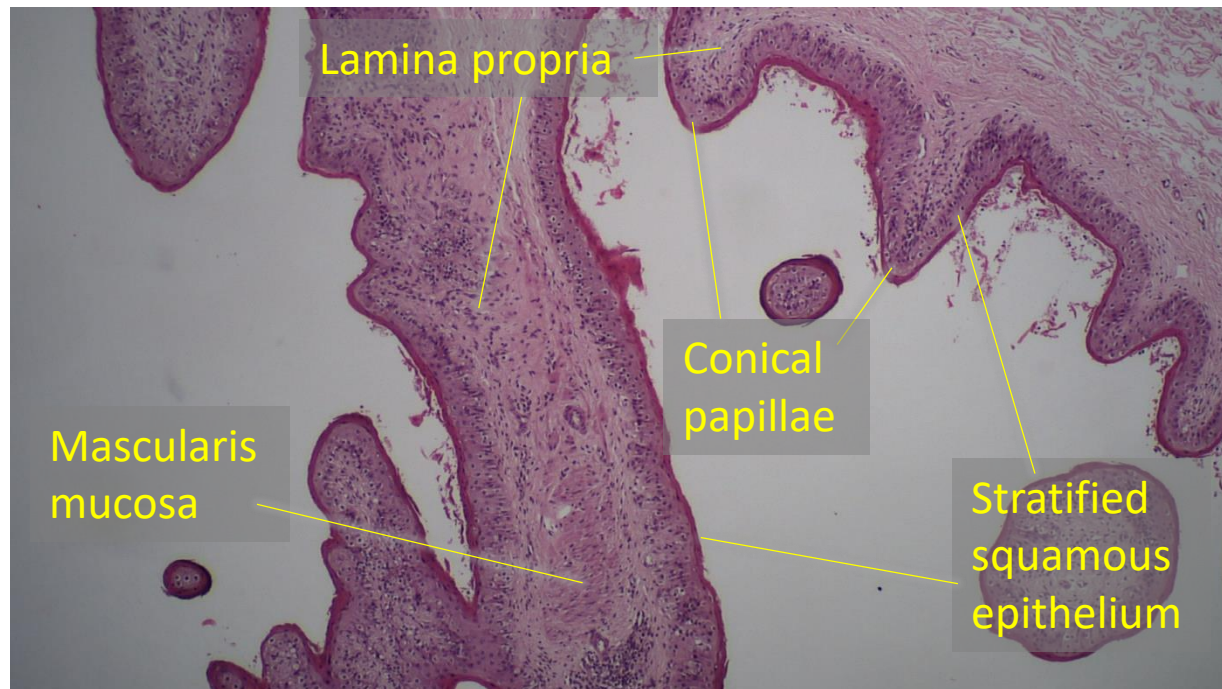

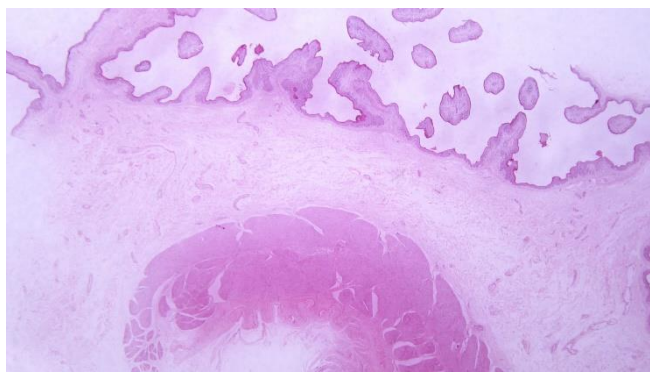

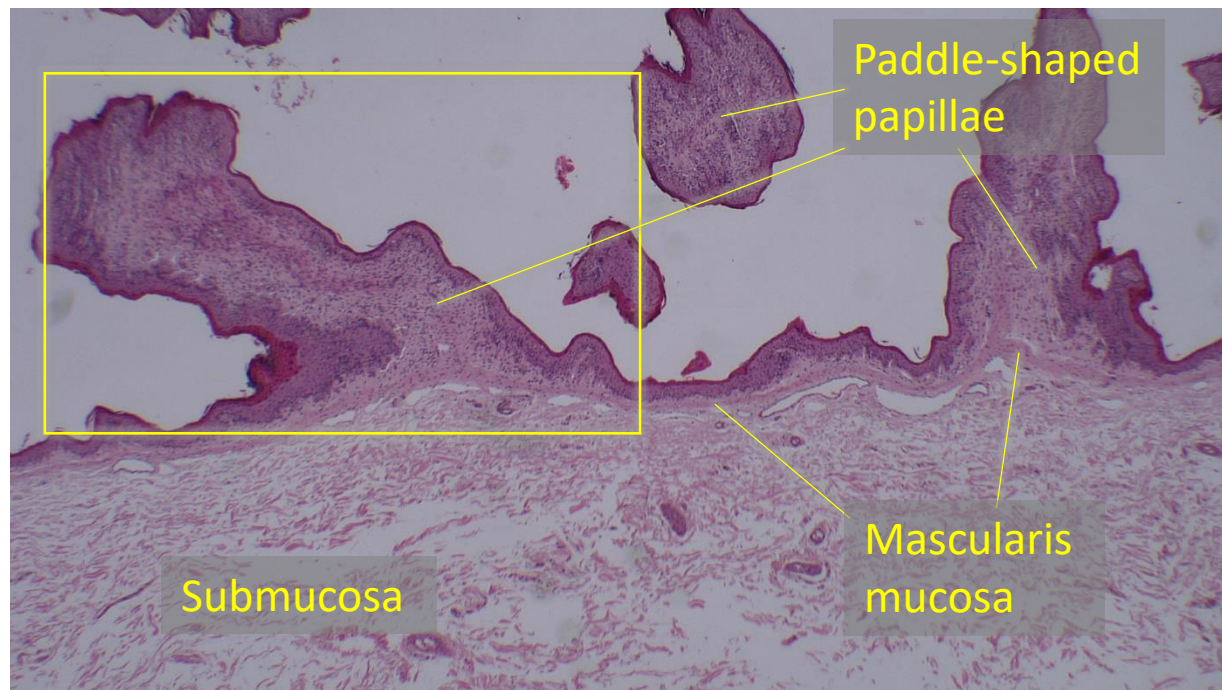

H-232, **Rumen** & reticulum, Bovine, H.E.

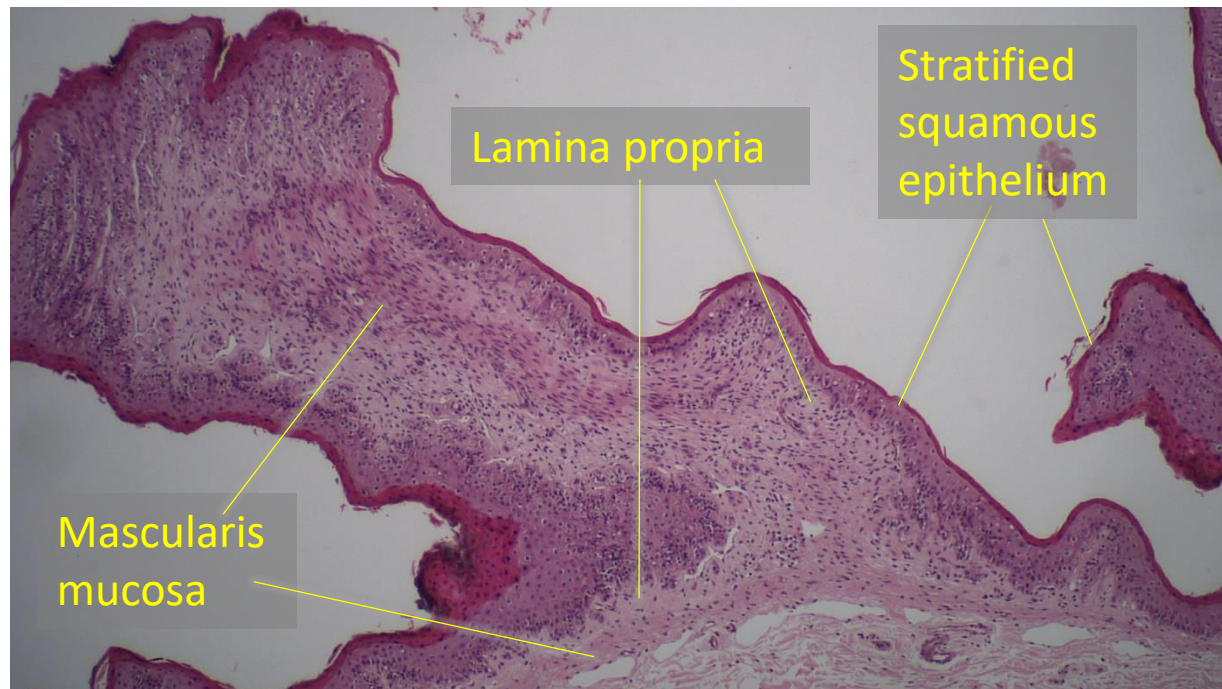

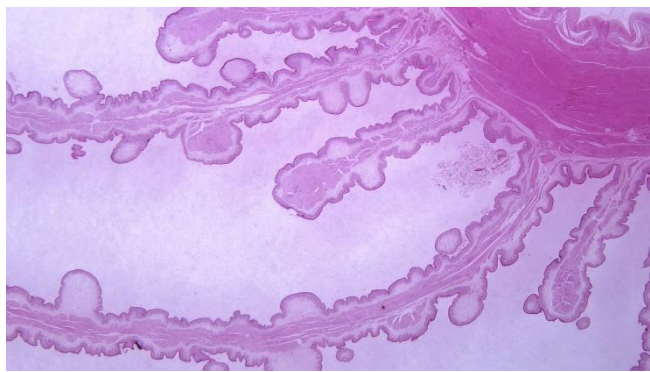

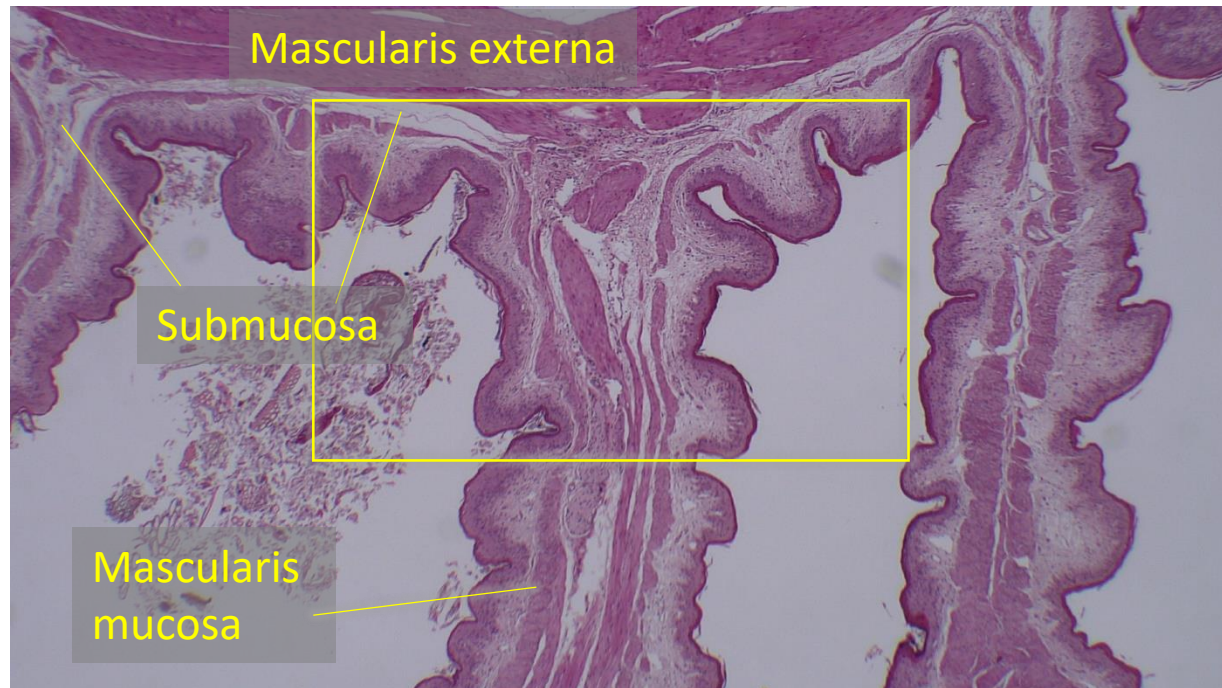

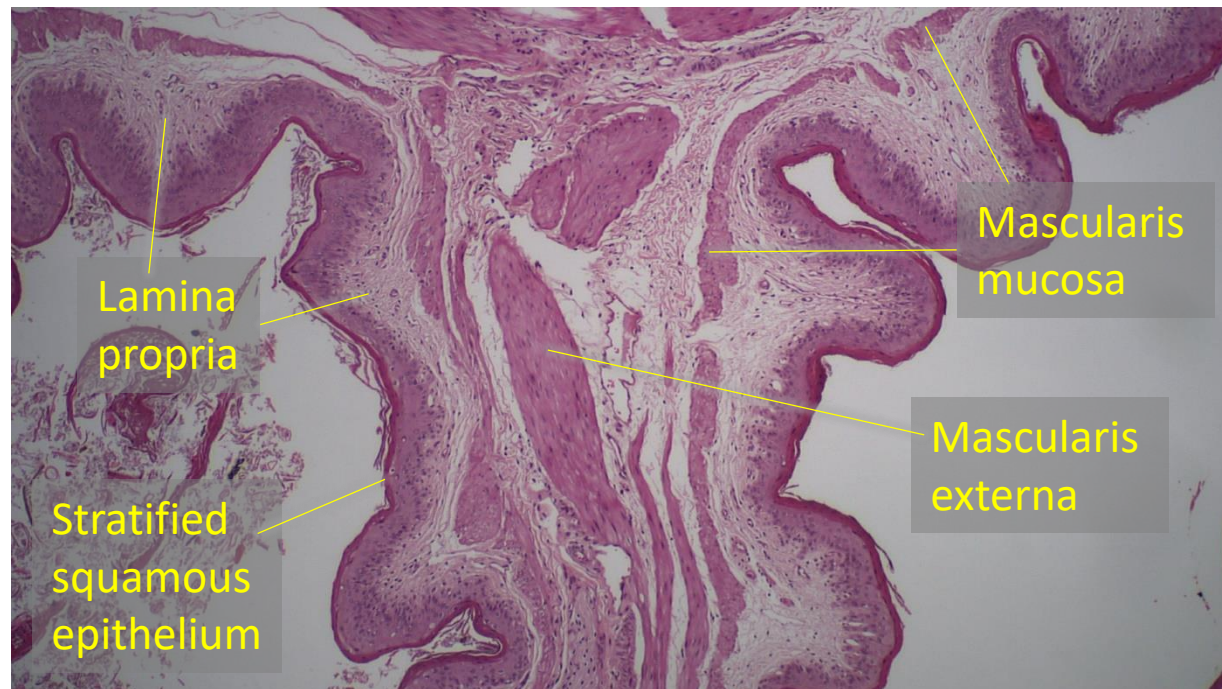

H-233, **Omasum**
& abomasum,
Bovine, H.E.



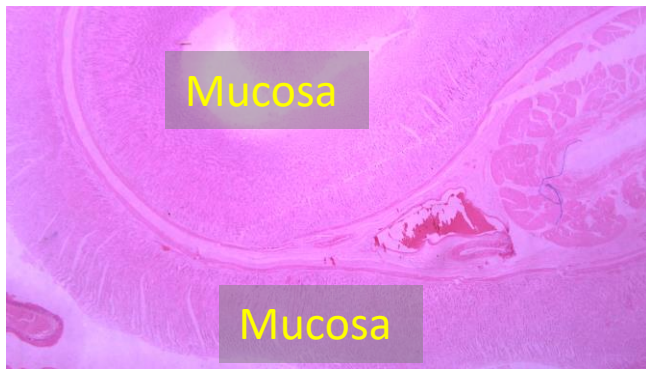

H-190, Omasum & **abomasum**,
Antelope, H.E.

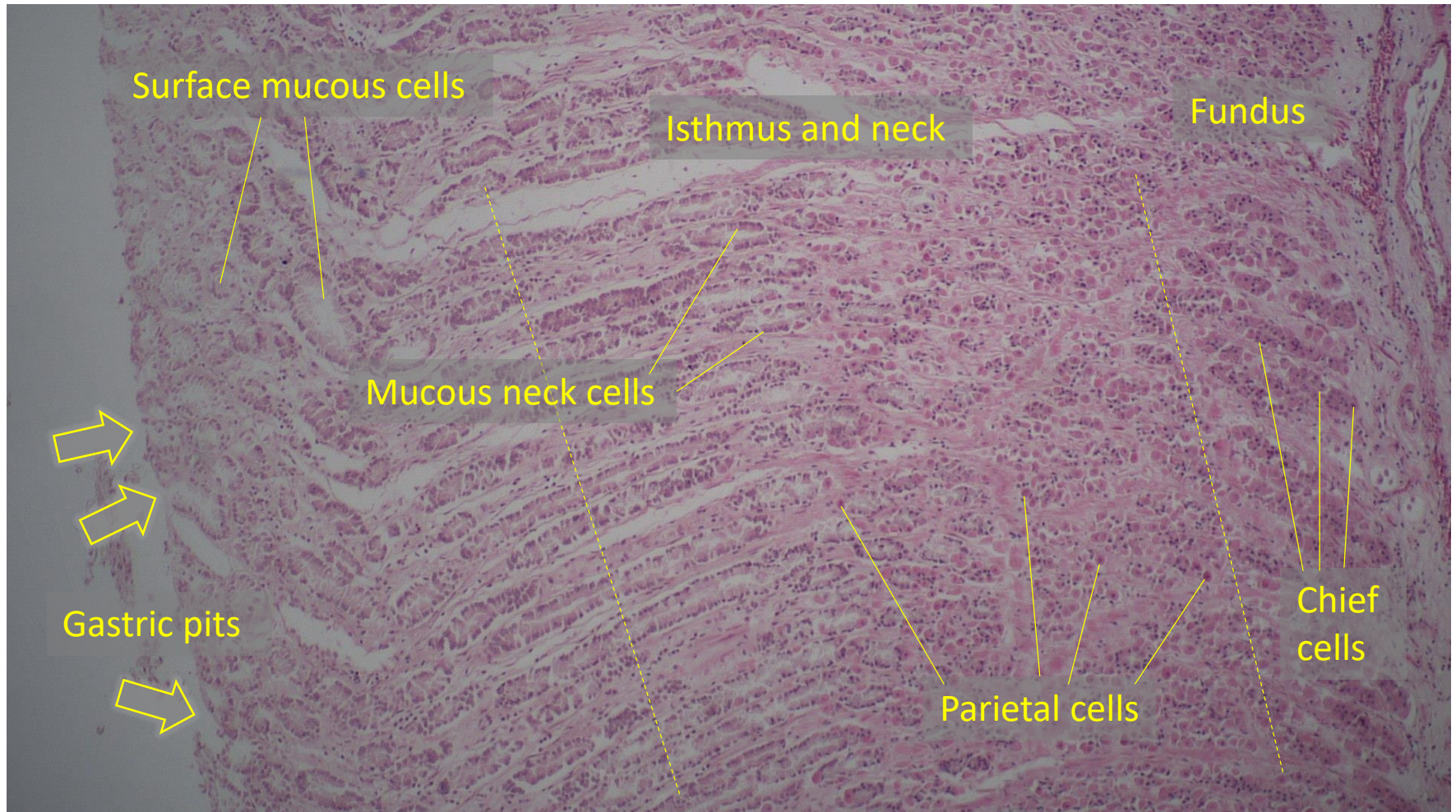

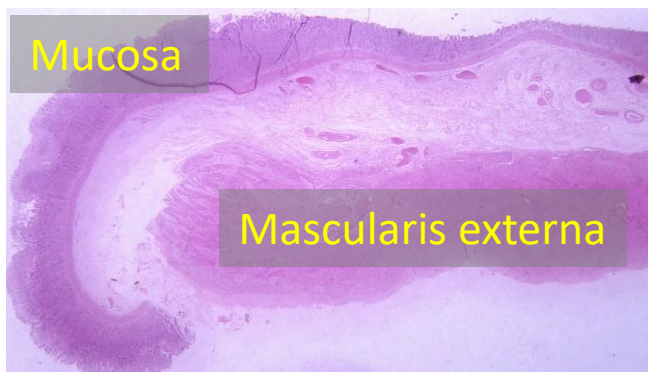

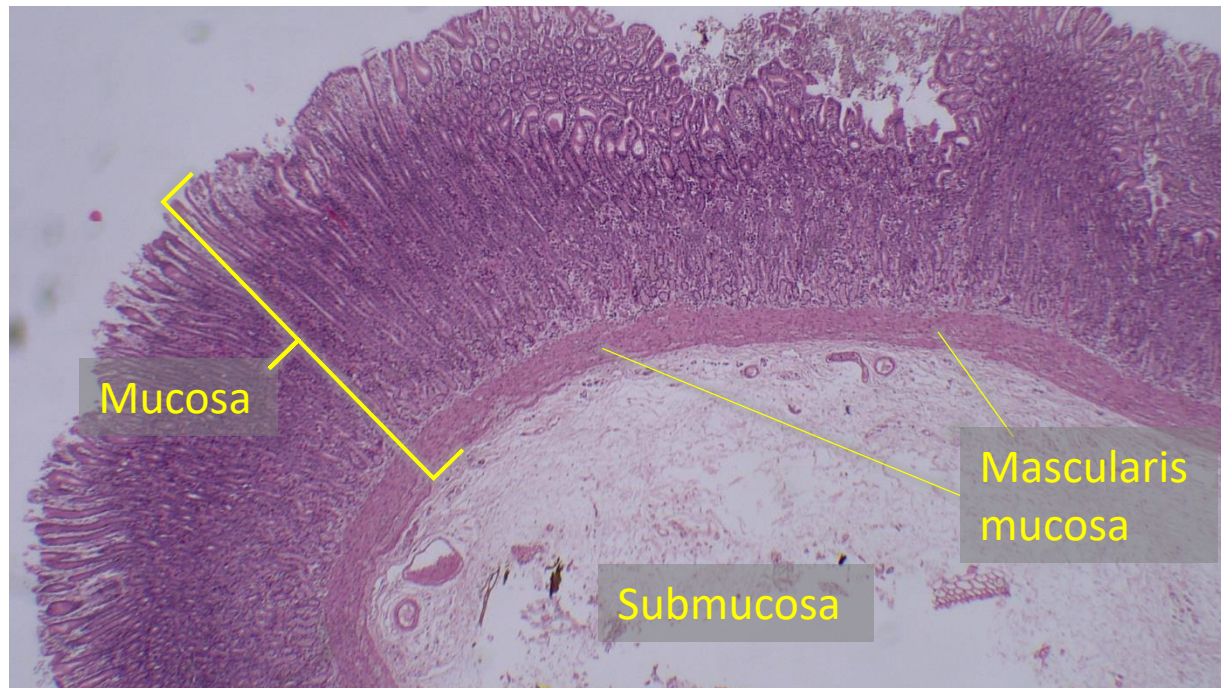

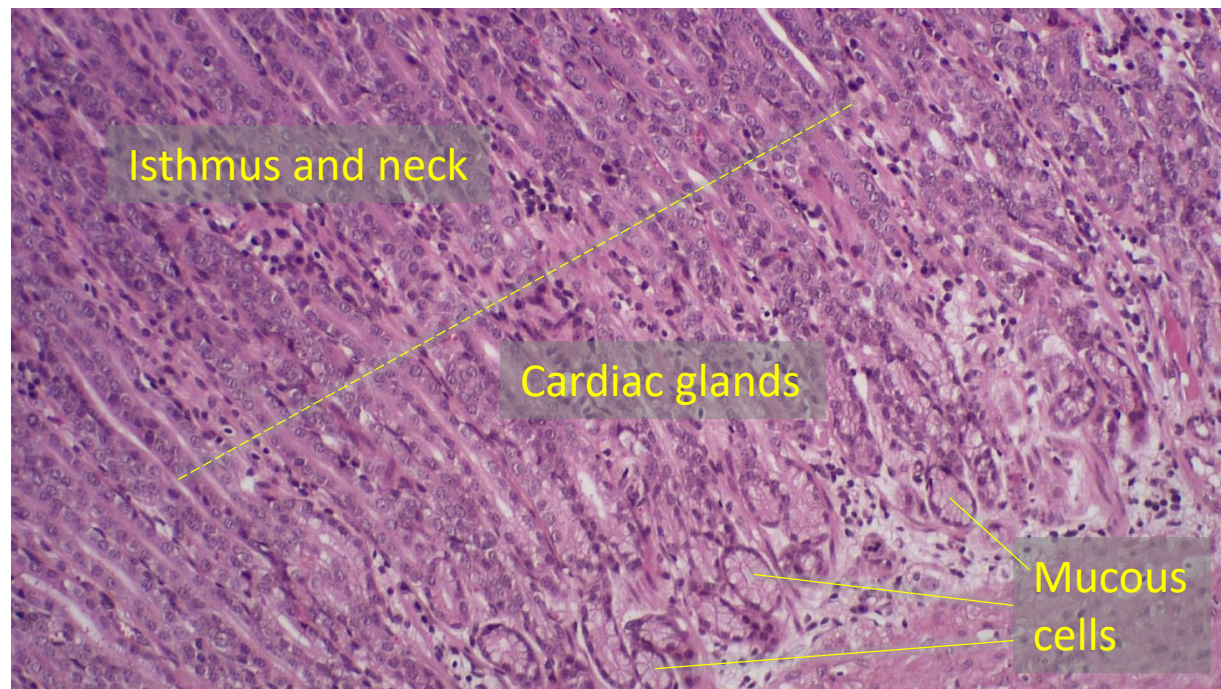

H-233, Omasum
& **abomasum**,
Bovine, H.E.

H-117, **Abomasum**, Goat, H.E.



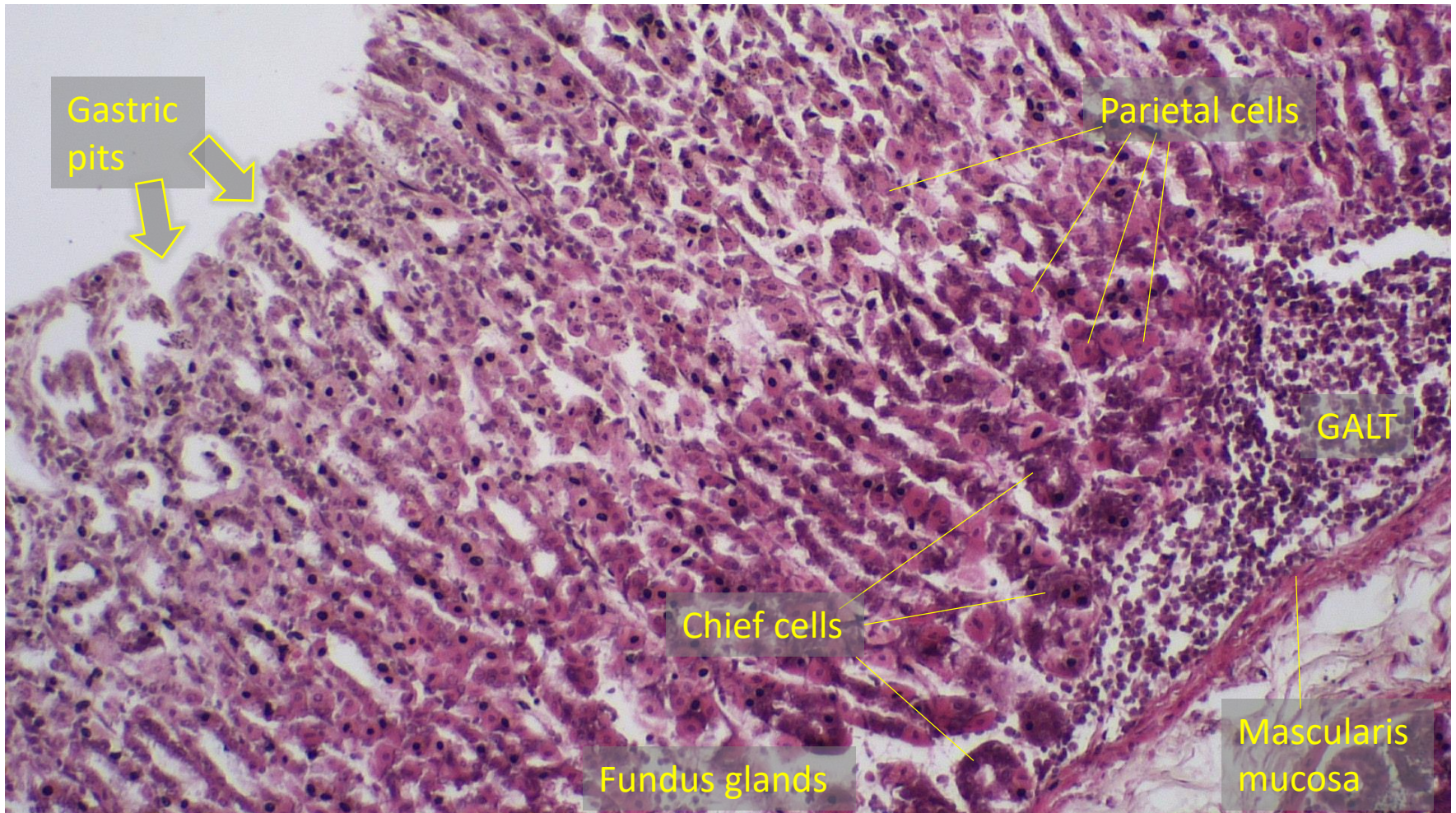

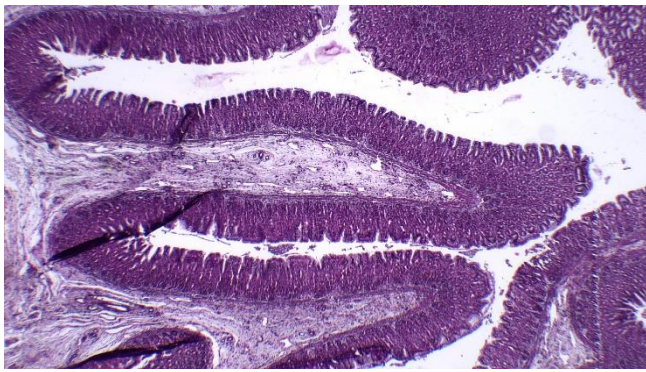

H-126, **Stomach** & duodenum, Pig,
H.E.



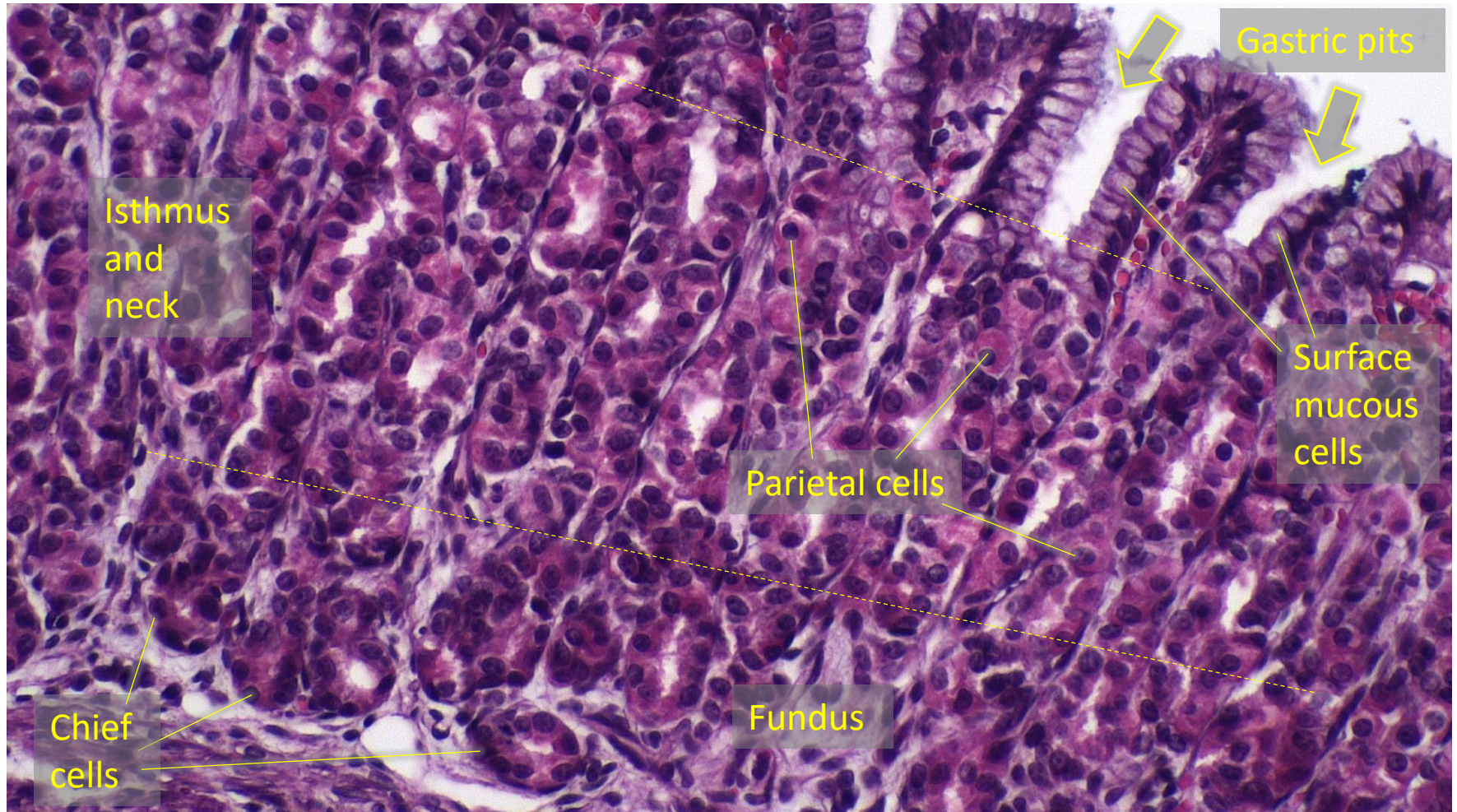

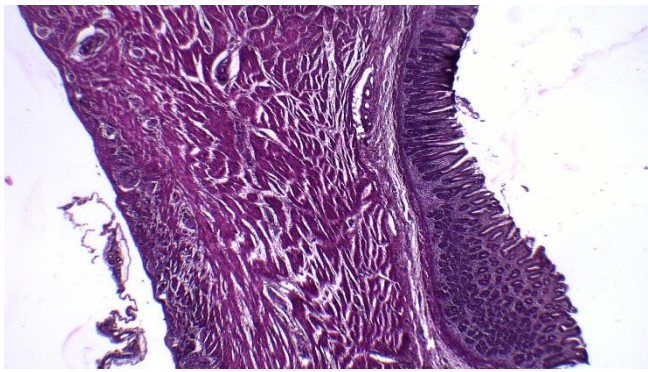

H-126, **Stomach** & duodenum, Pig,
H.E.



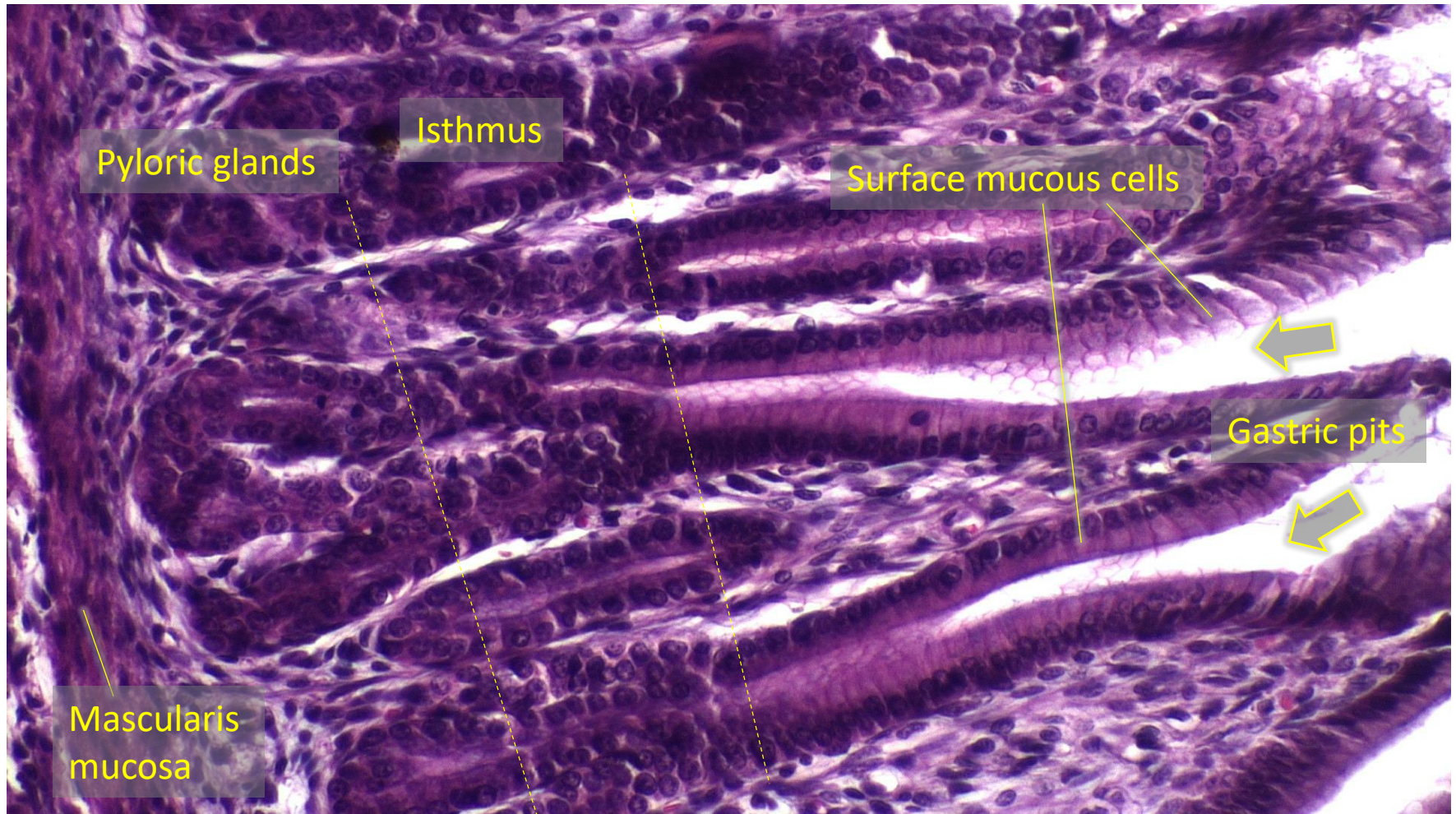

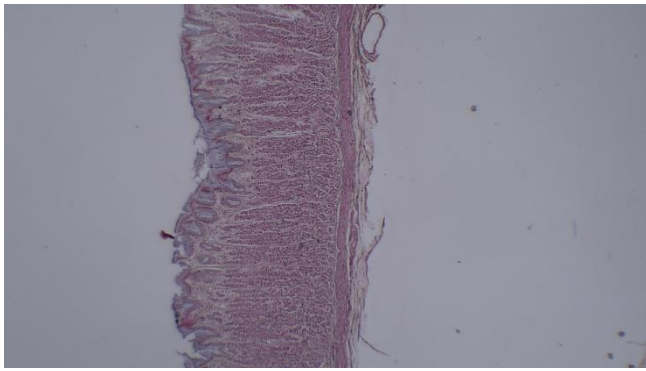

H-149, Fundus, Cat, H.E.



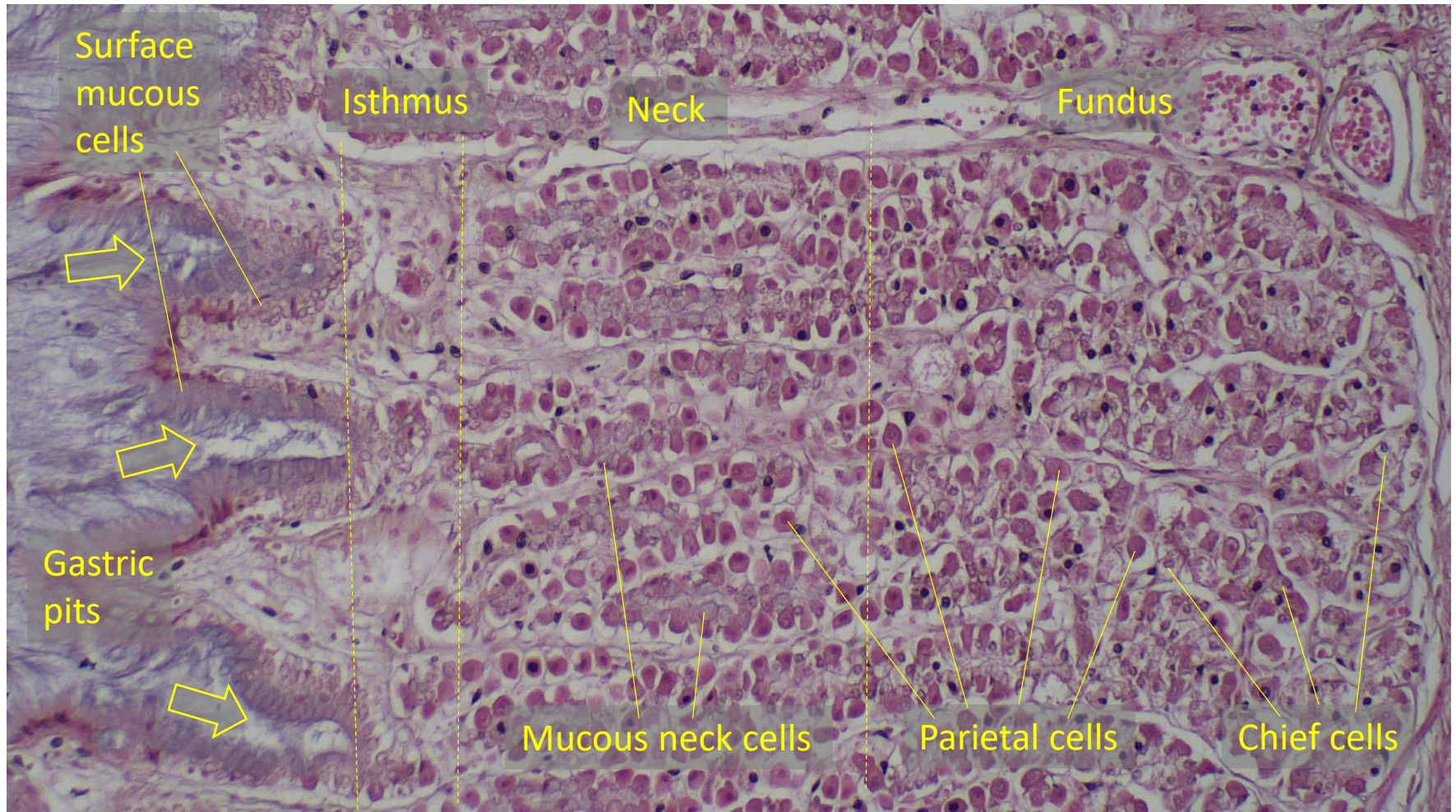

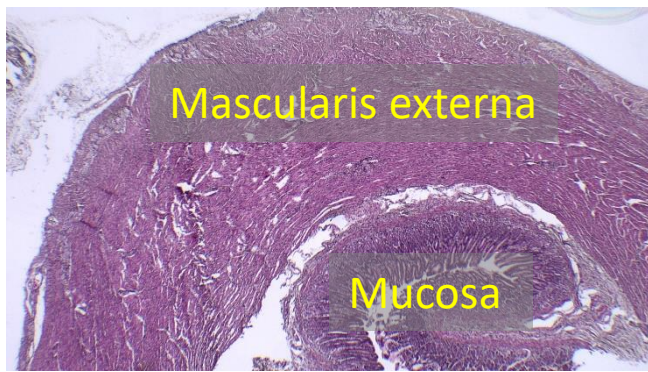

H-171, Fundus, Pig, H.E.





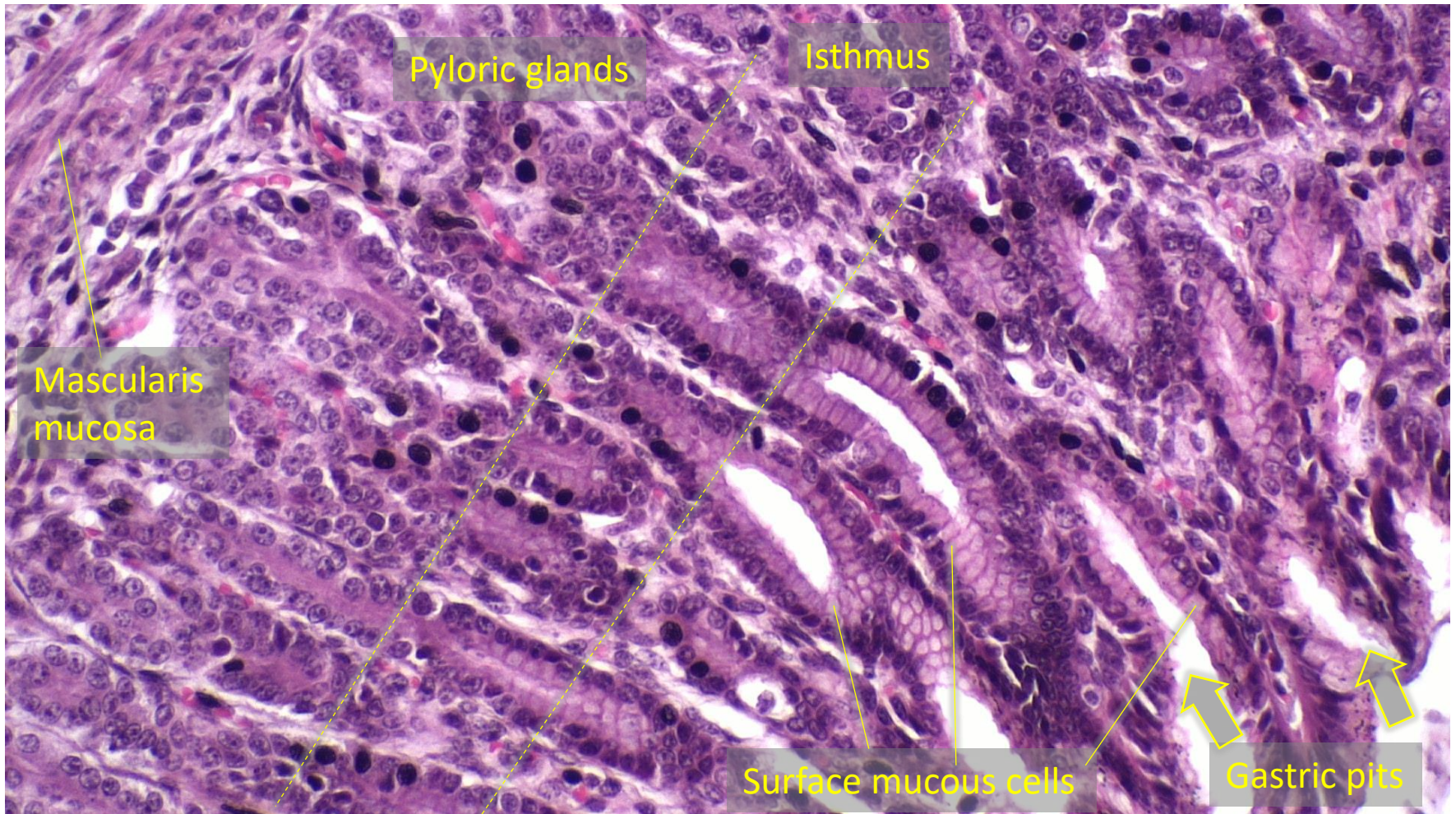

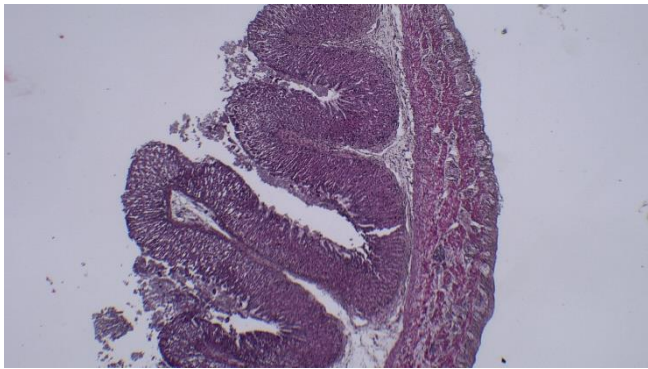

H-171, Fundus, Pig, H.E.





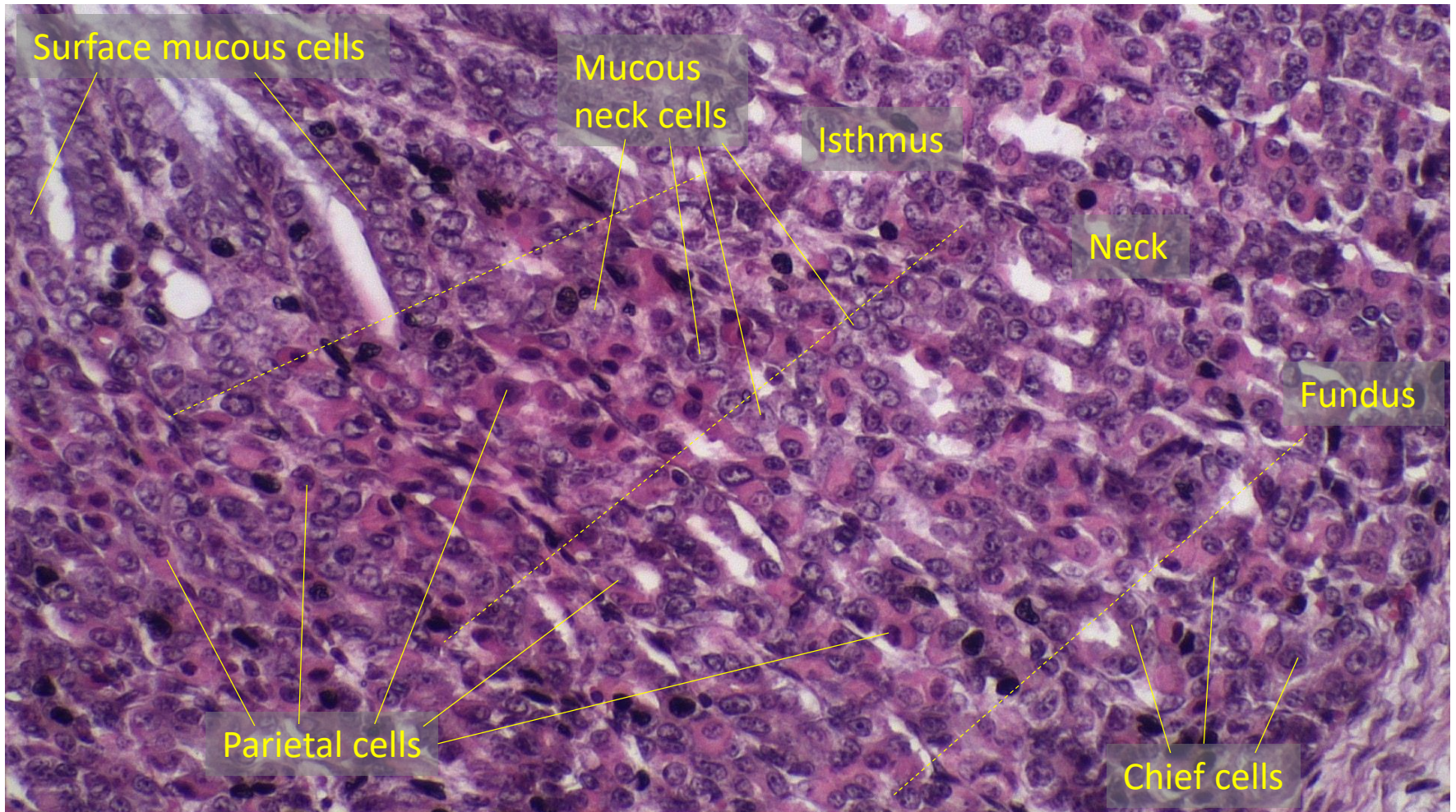

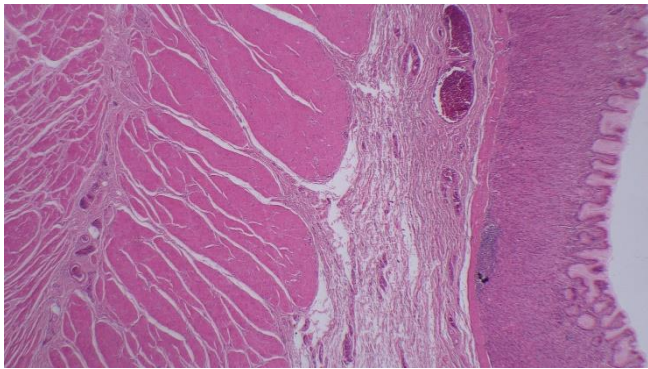

H-219, Stomach, fundic gland region & jejunum, Dog, H.E.

