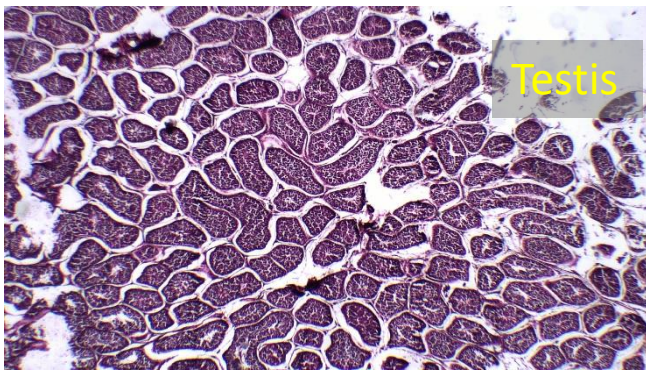
H-018, **Testis** and epididymis,
Monkey, H.E.



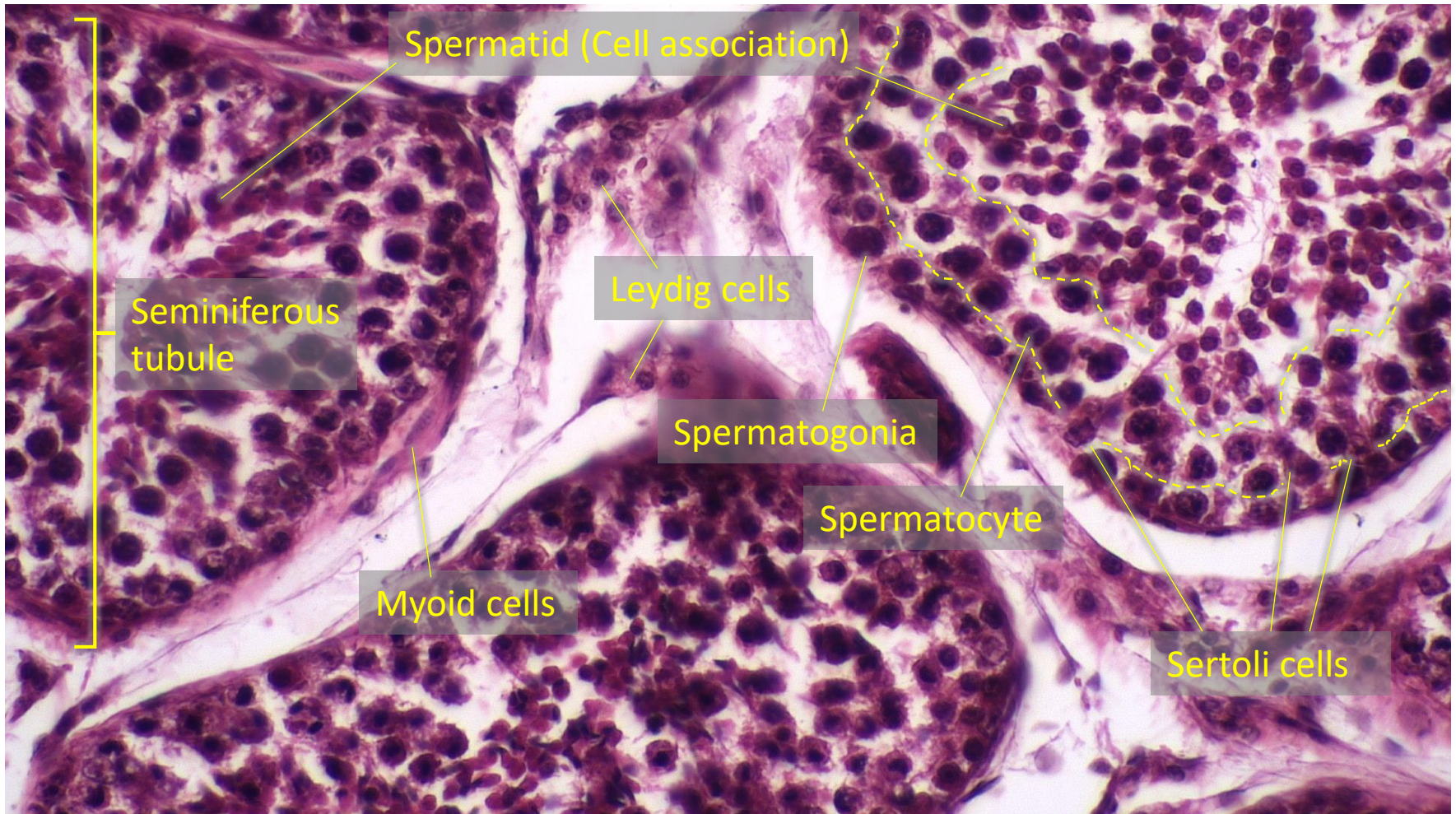

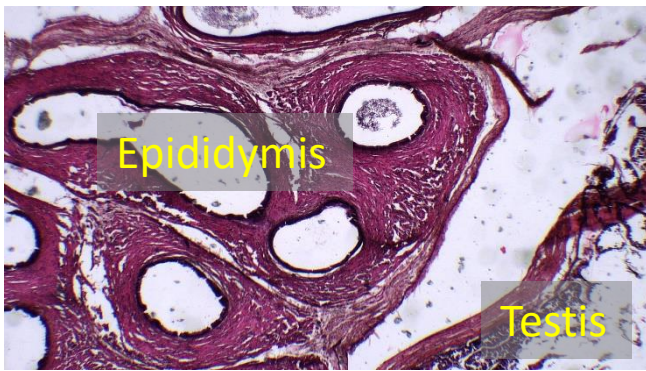

H-018, Testis and epididymis, Monkey, H.E.



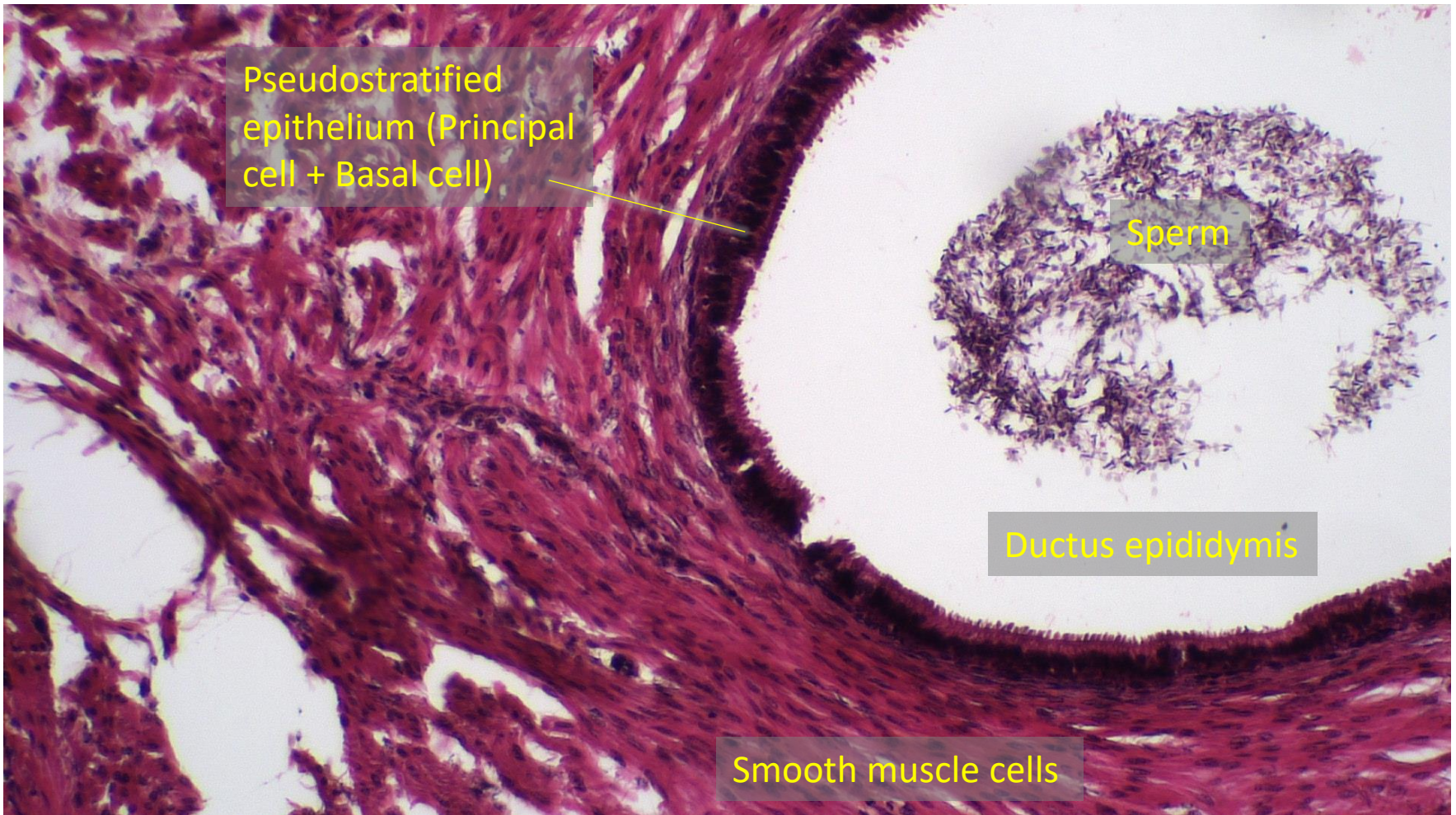

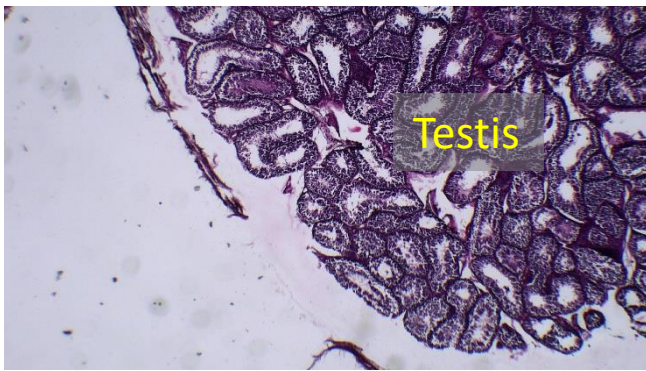

H-067, **Testis** and epididymis,
Rabbit, H.E.



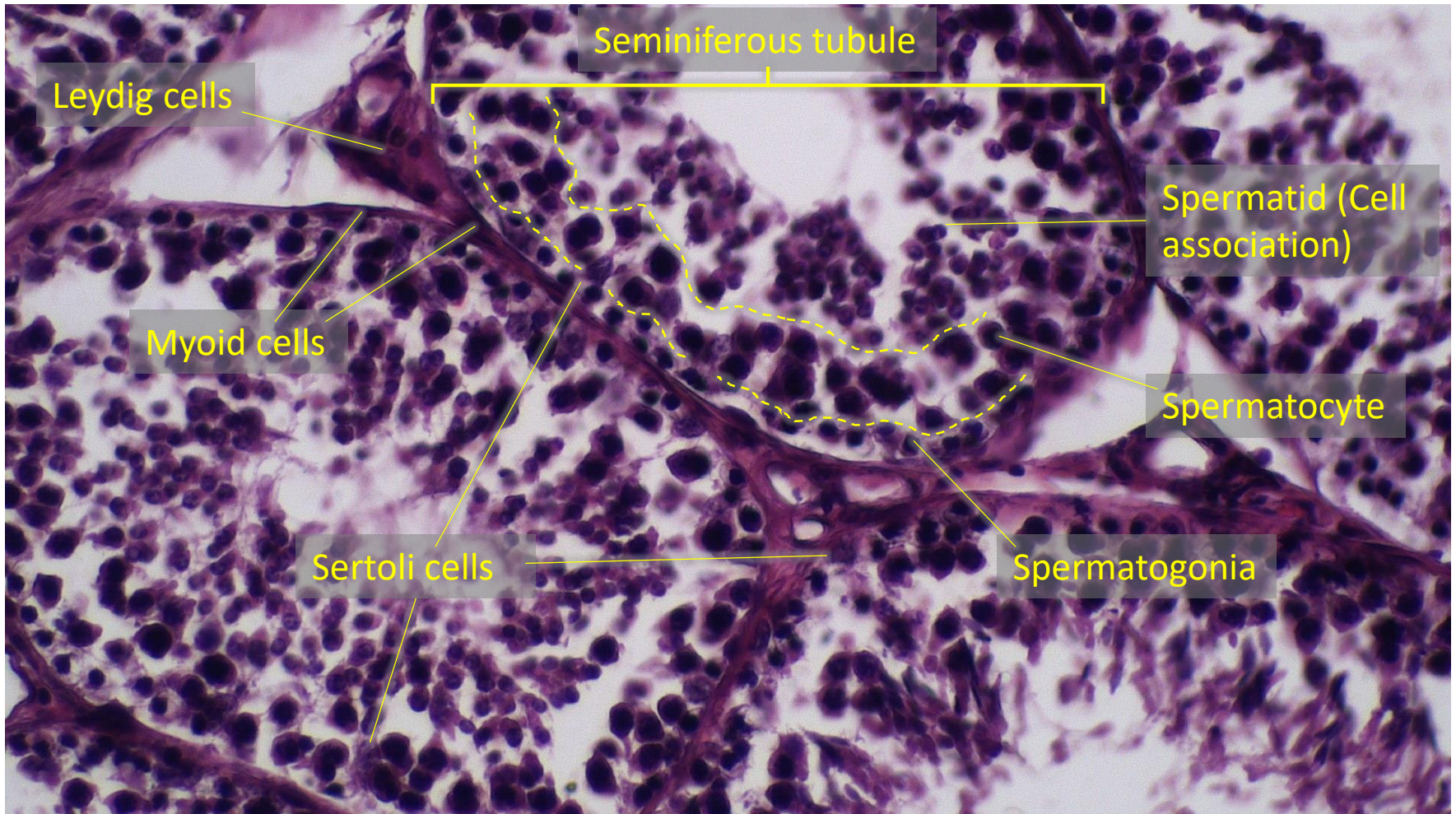

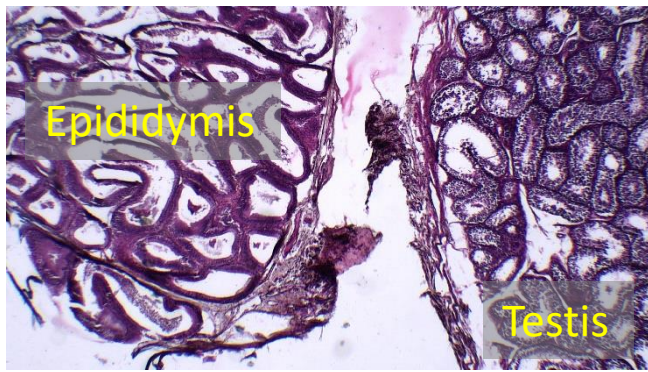

H-067, Testis and epididymis,
Rabbit, H.E.



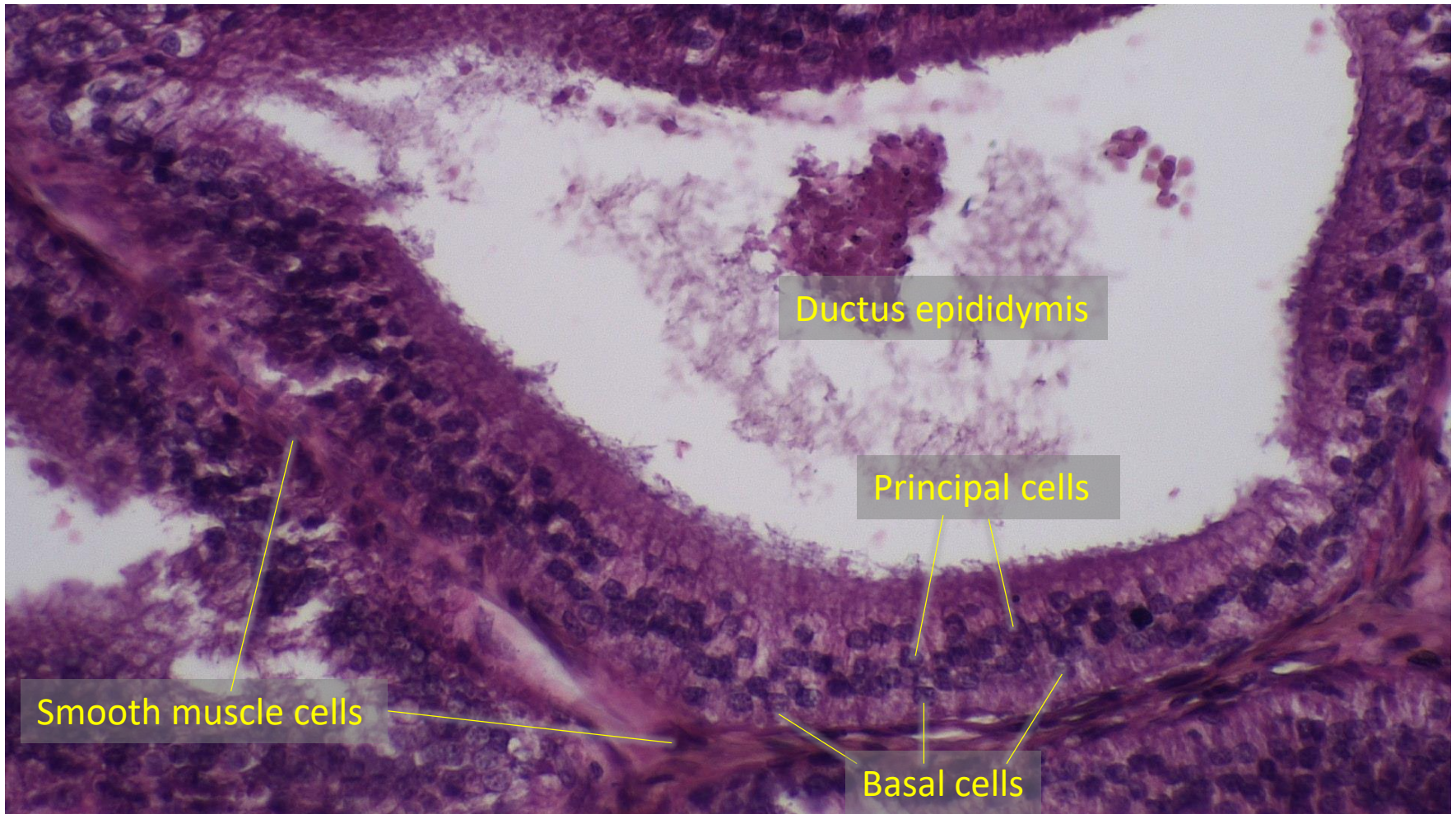

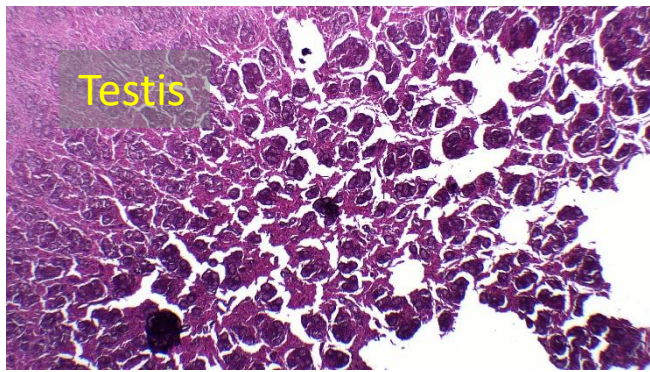

H-130, **Testis** and epididymis, Cat,
H.E.





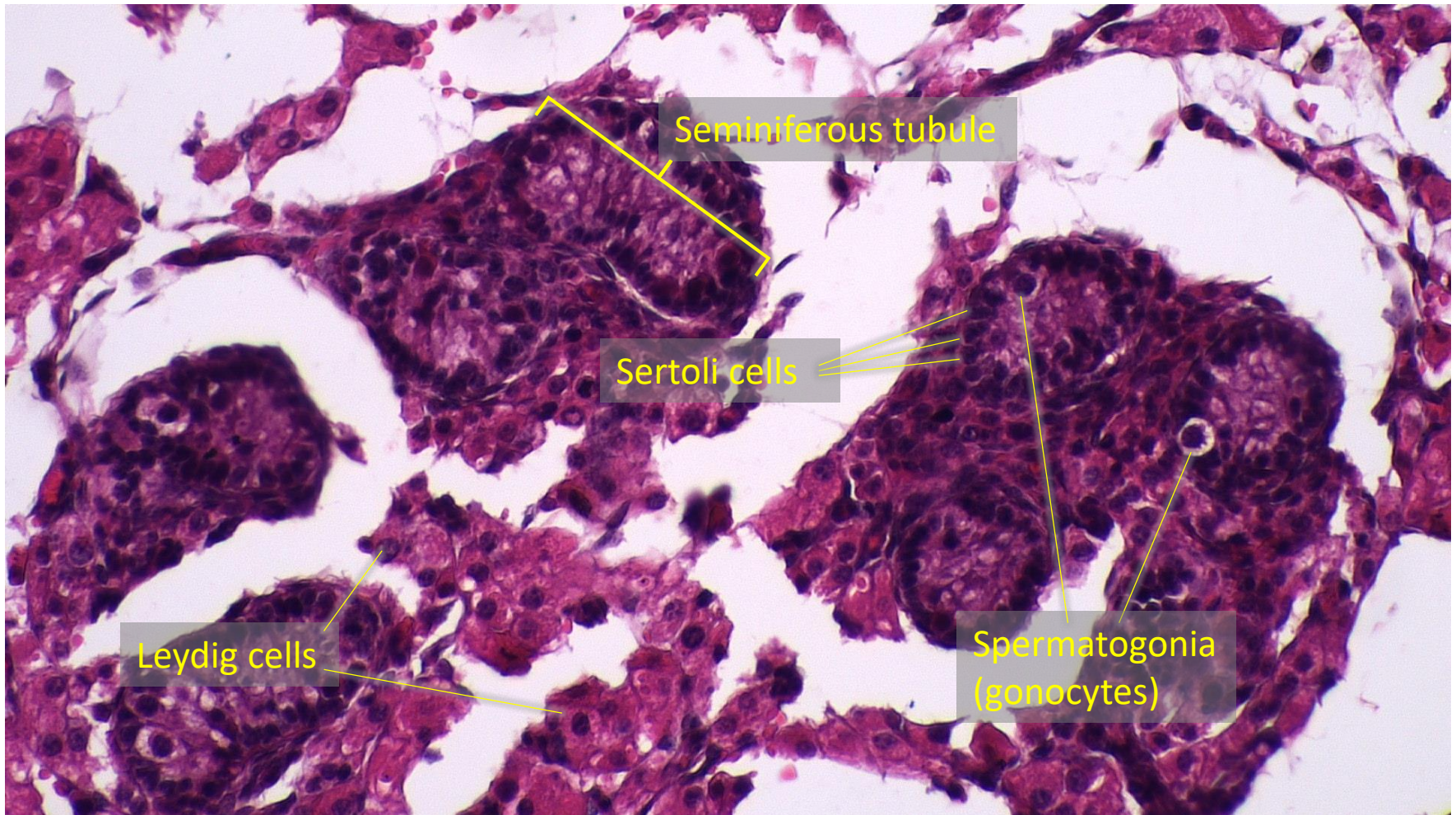

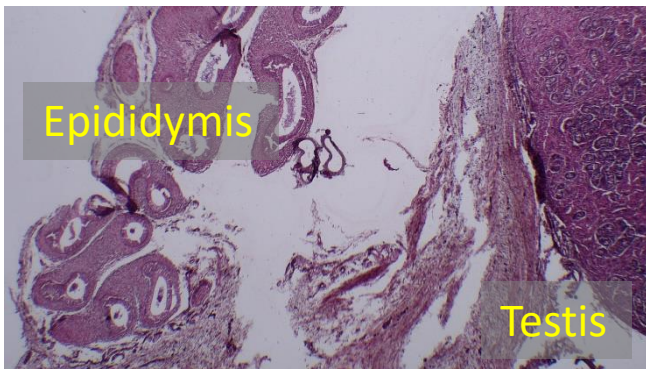

H-130, Testis and epididymis, Cat,
H.E.

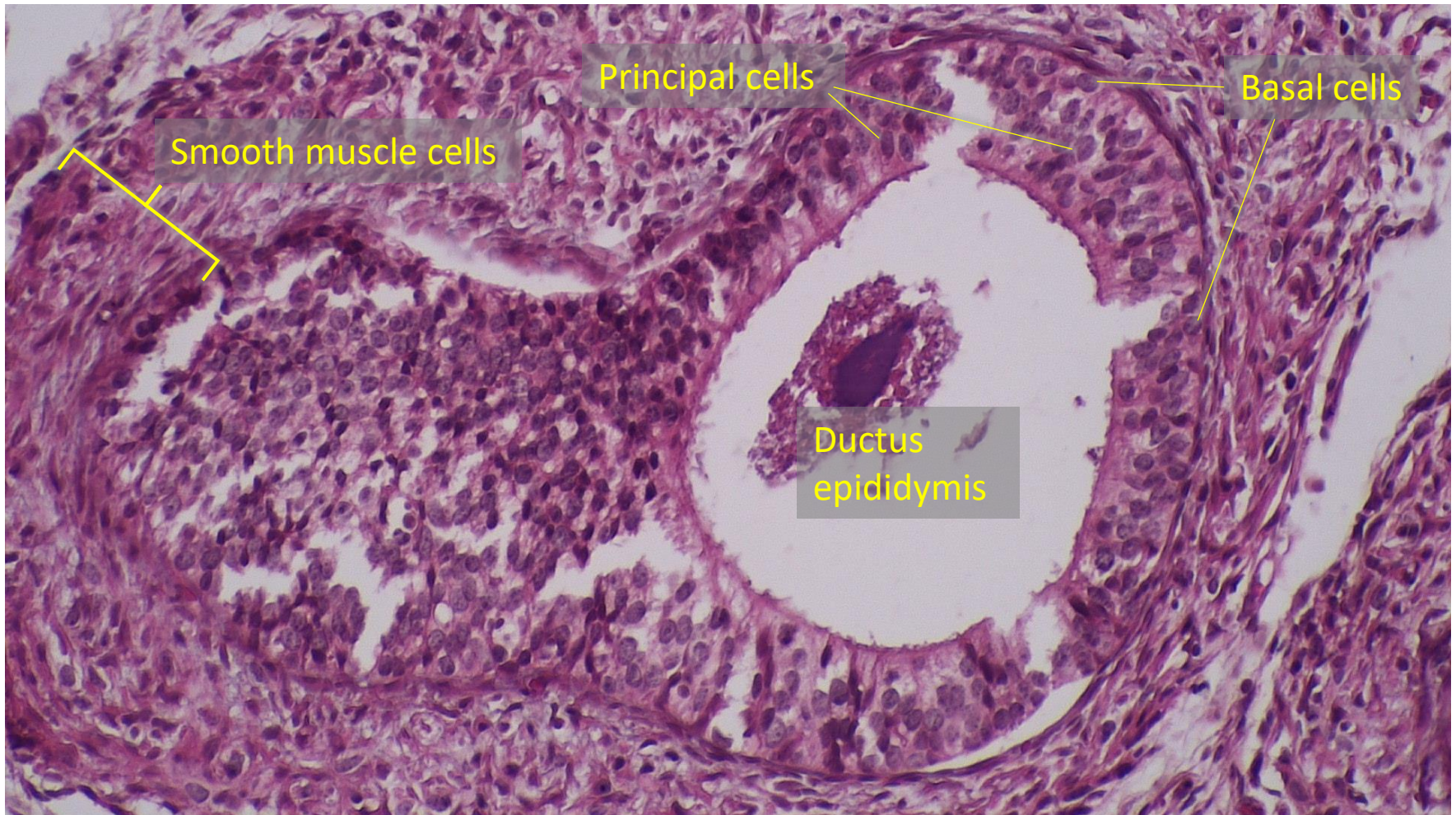

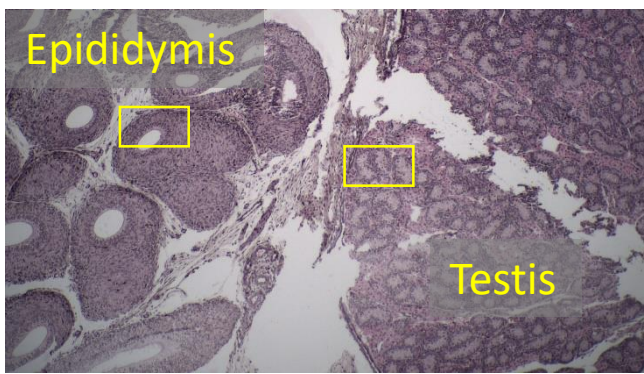

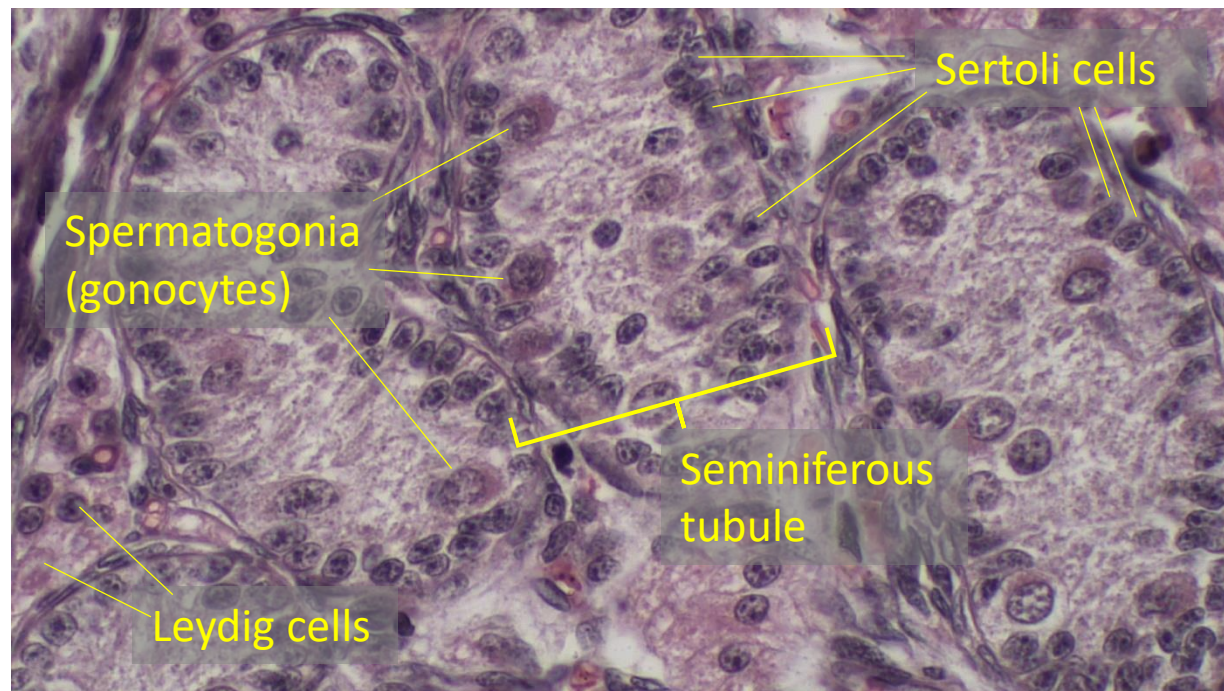

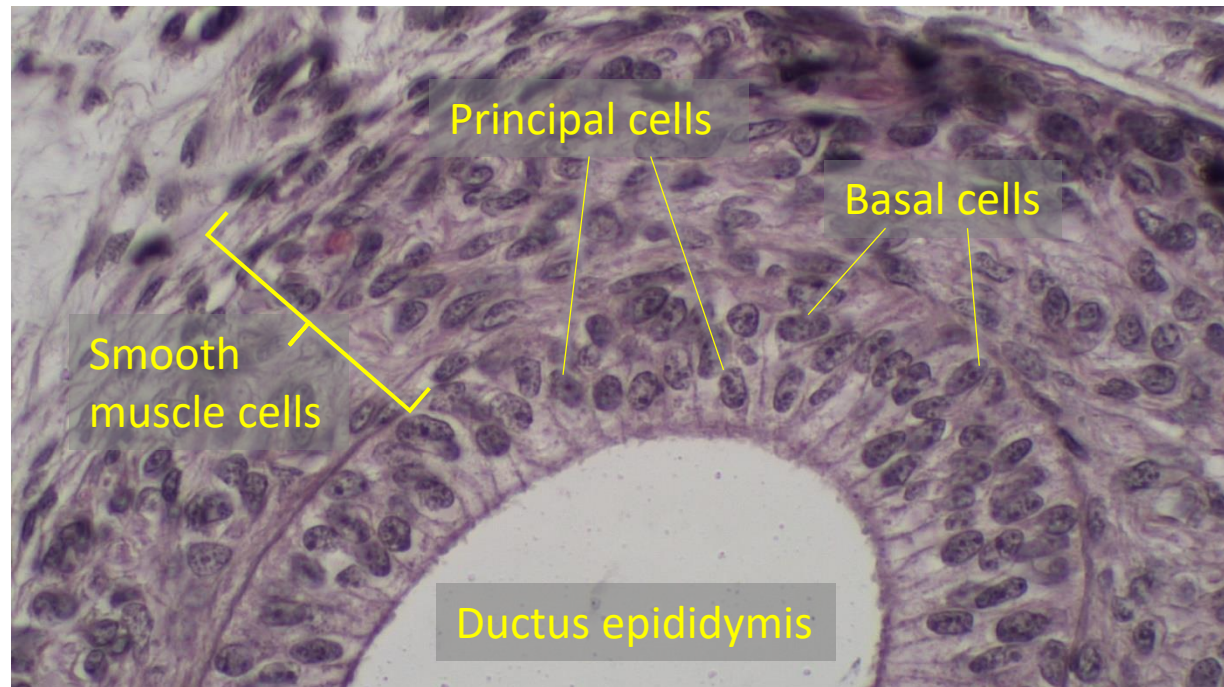

H-164, **Testis**
(newborn), Cat,
H.E.

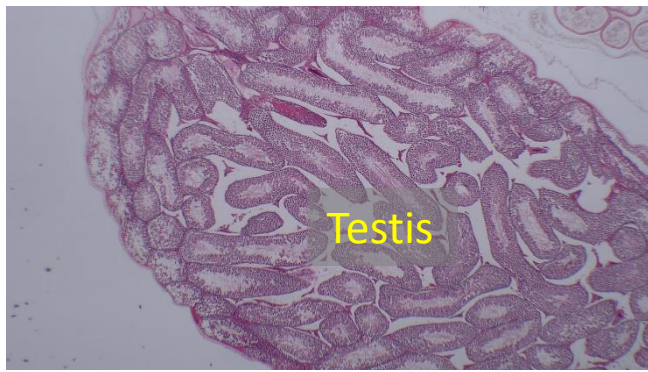

H-195, **Testis**, epididymis, urinary bladder, ductus deferens, thymus & skin, Rat, H.E.



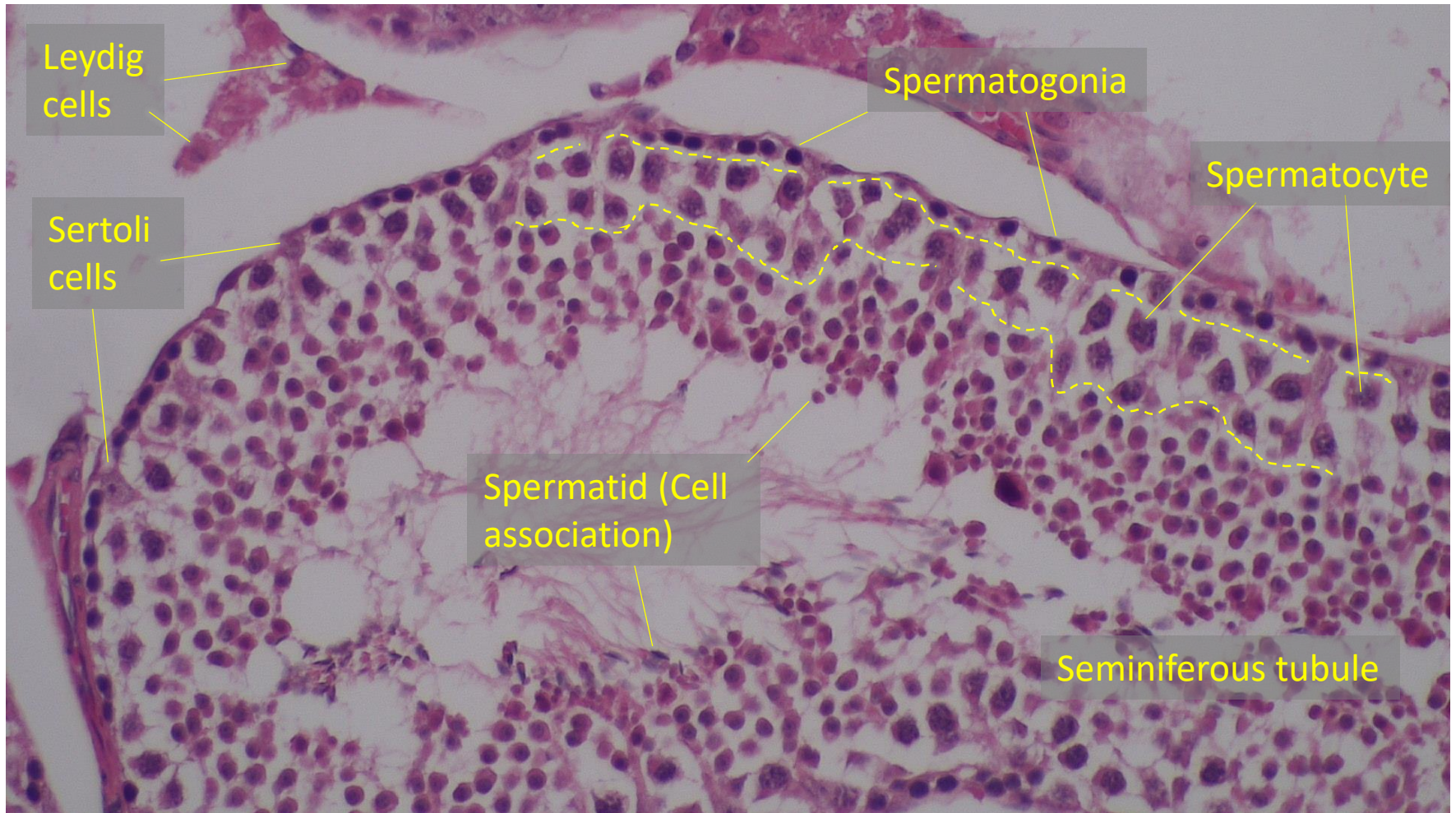

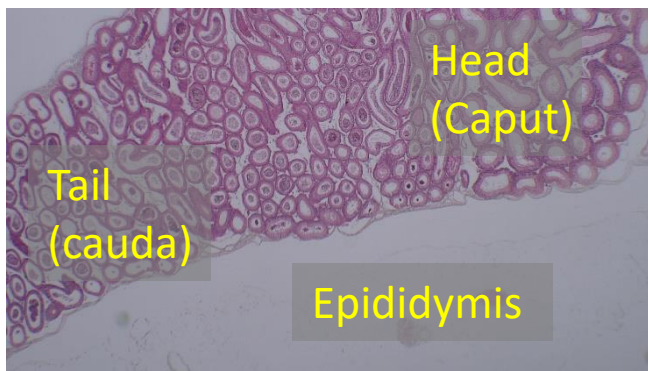

H-195, Testis, **epididymis**, urinary bladder, ductus deferens, thymus & skin, Rat, H.E.



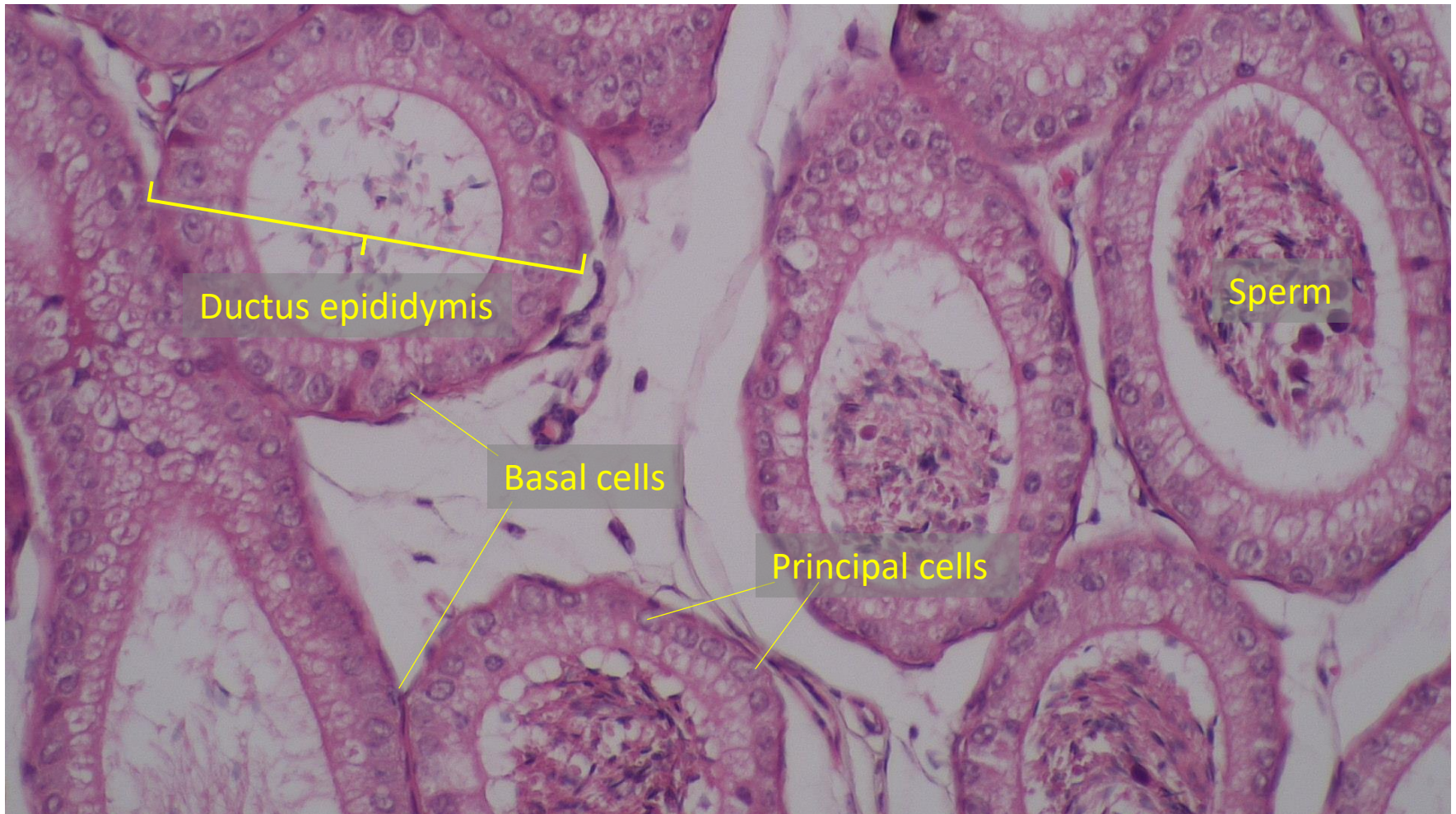

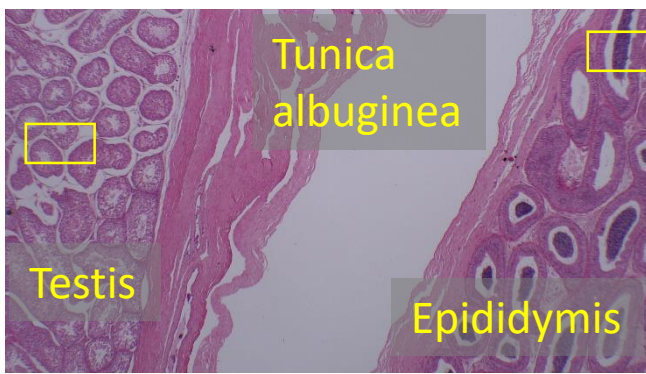

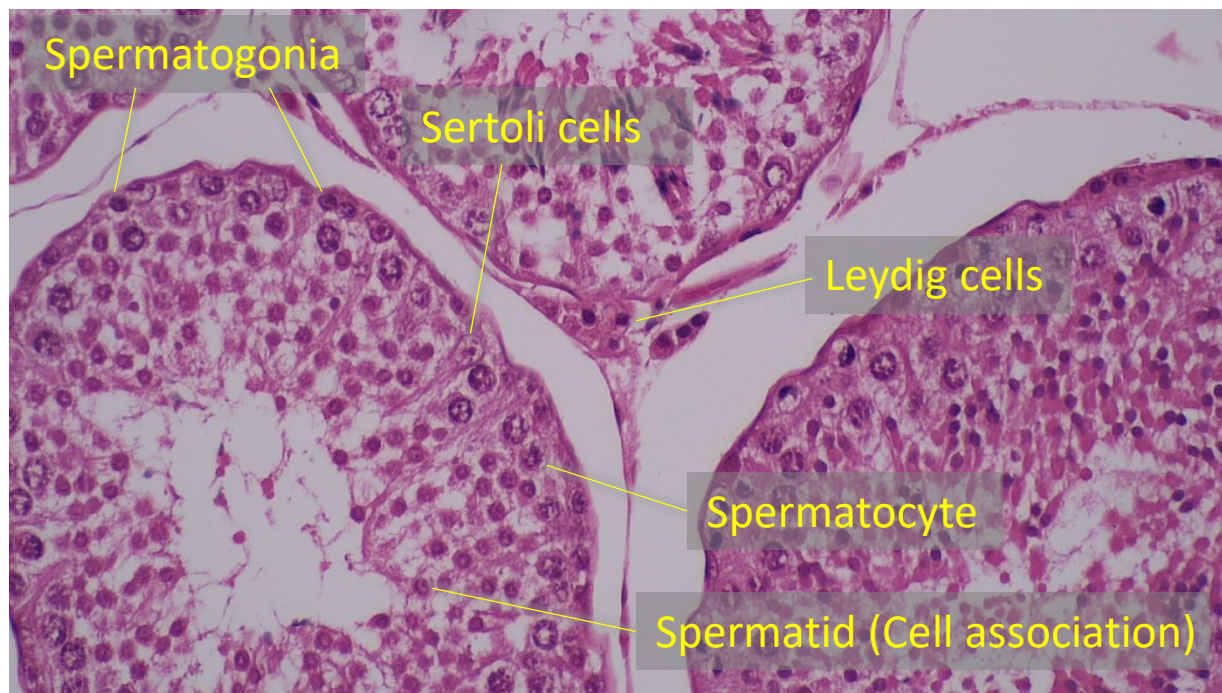

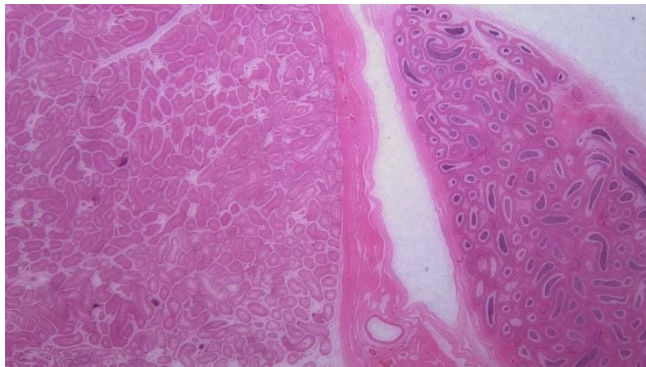

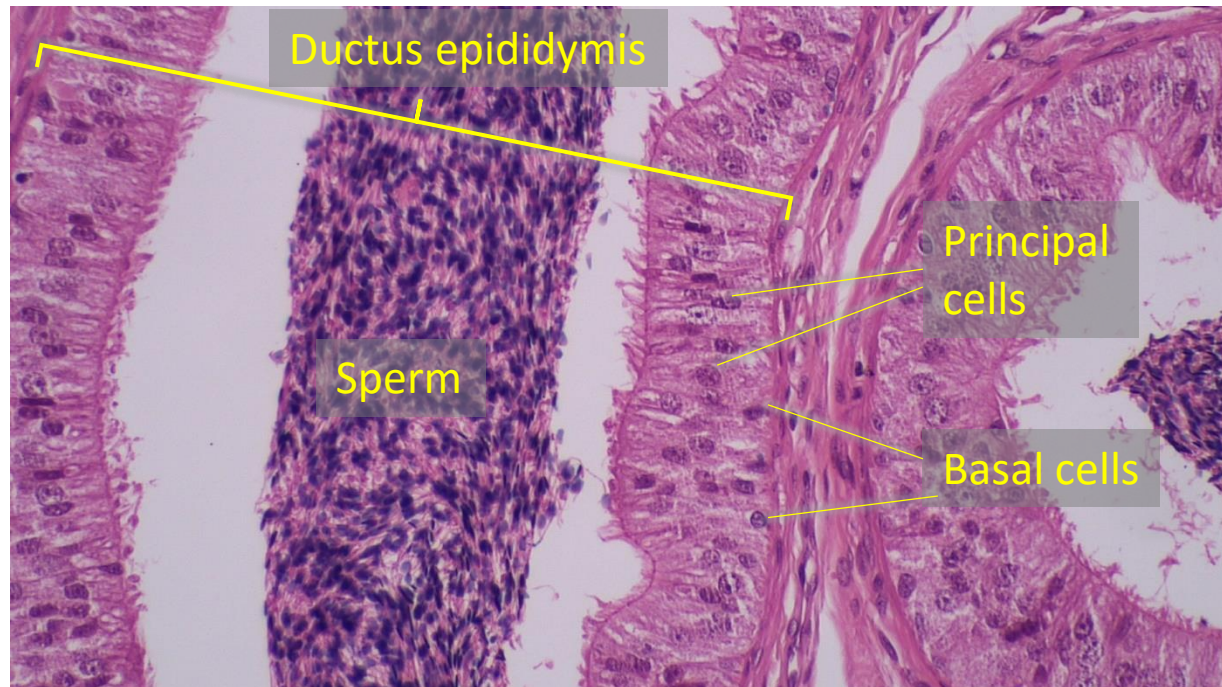

H-226, Testis & epididymis, Dog, H.E.



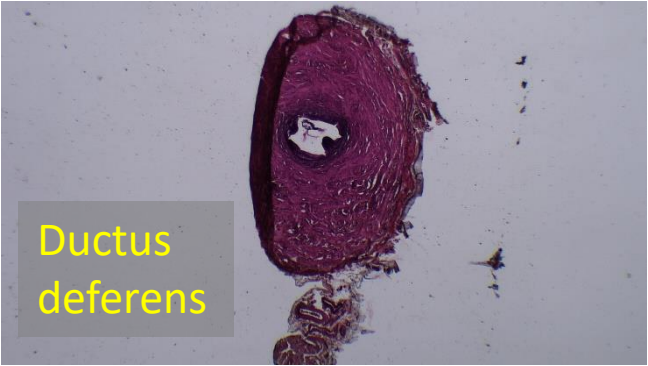

Ductus
deferens

H-027, Ductus deferens, Dog, H.E.



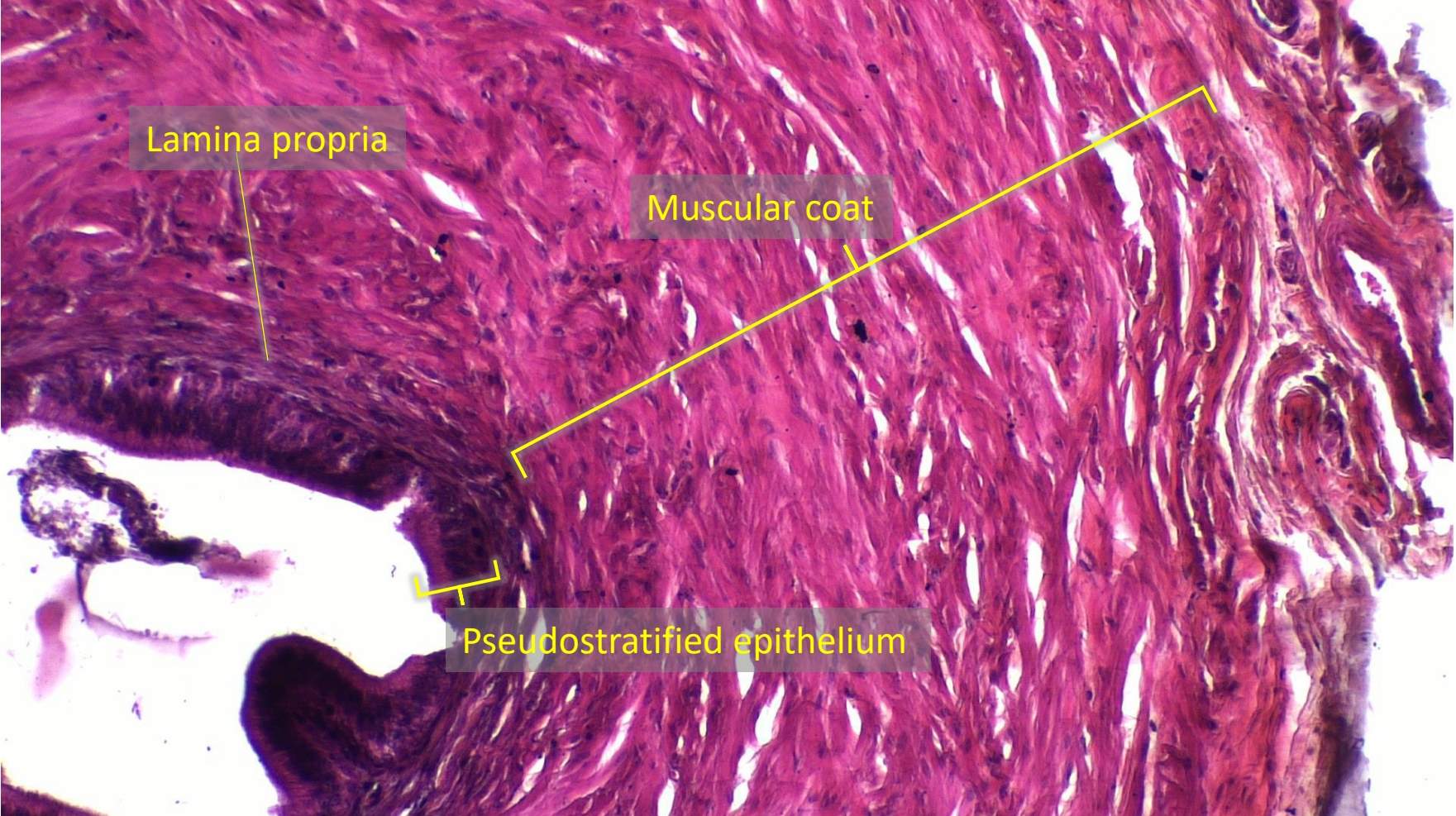

Lamina propria

Muscular coat

Pseudostratified epithelium

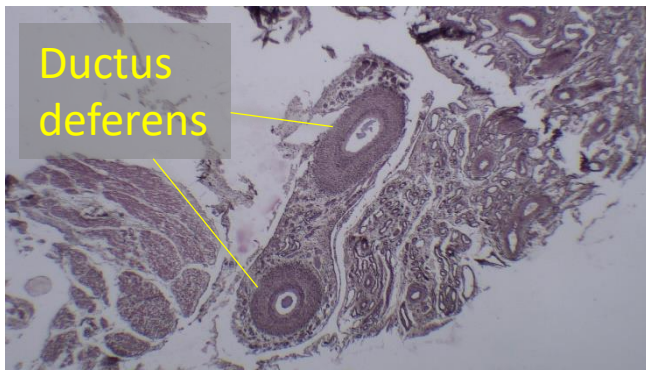

H-164, Testis (newborn), Cat, H.E.





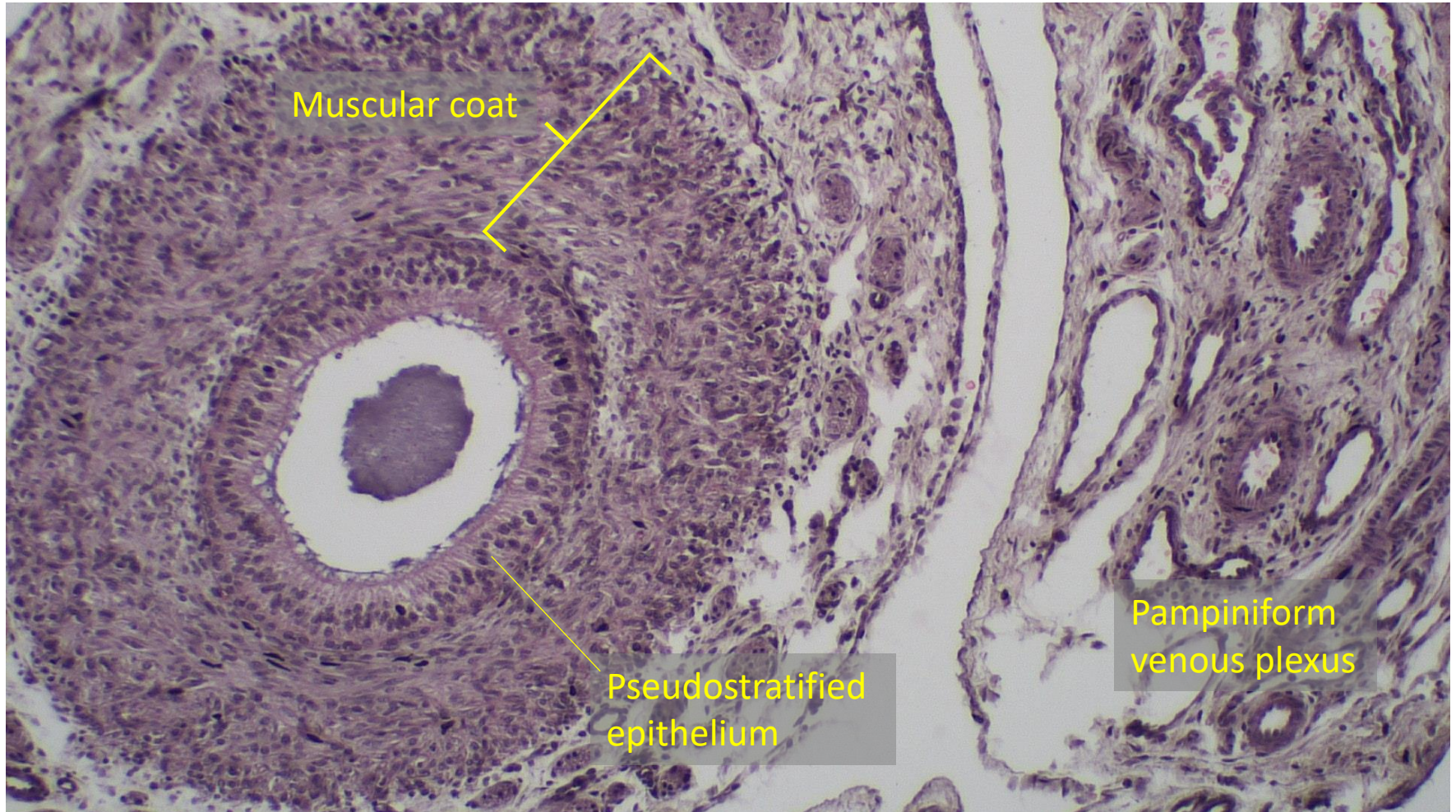

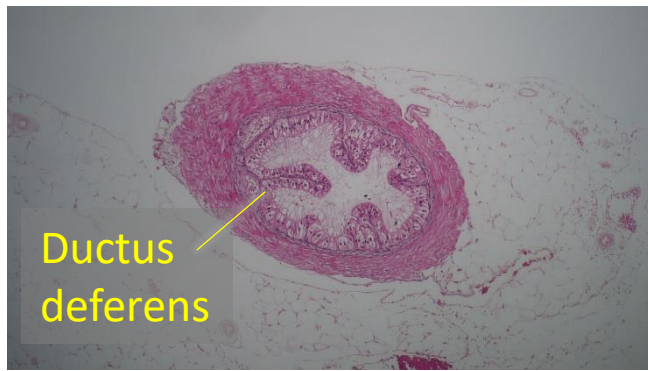

H-195, Testis, epididymis, urinary bladder, **ductus deferens**, thymus & skin, Rat, H.E.



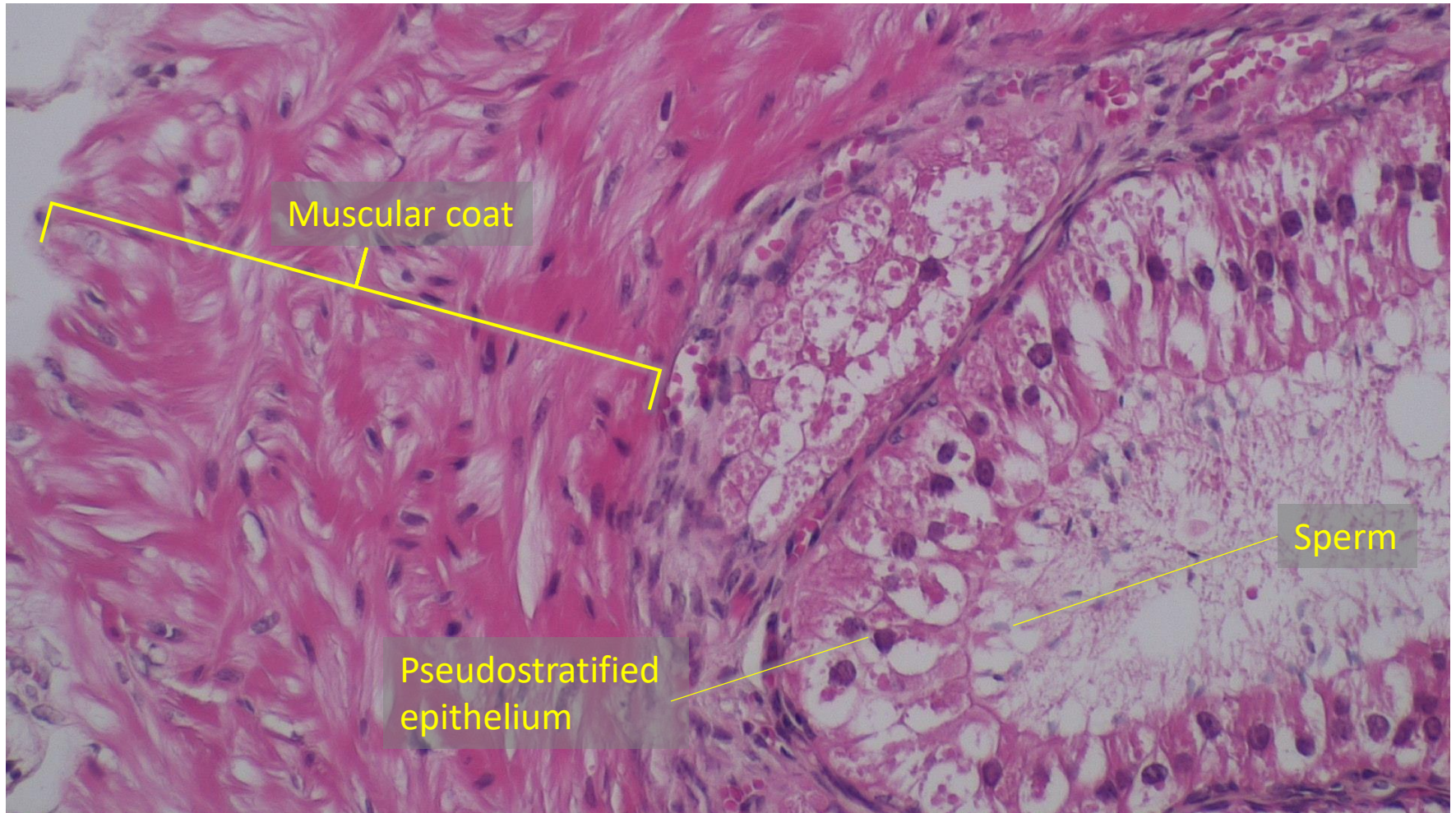

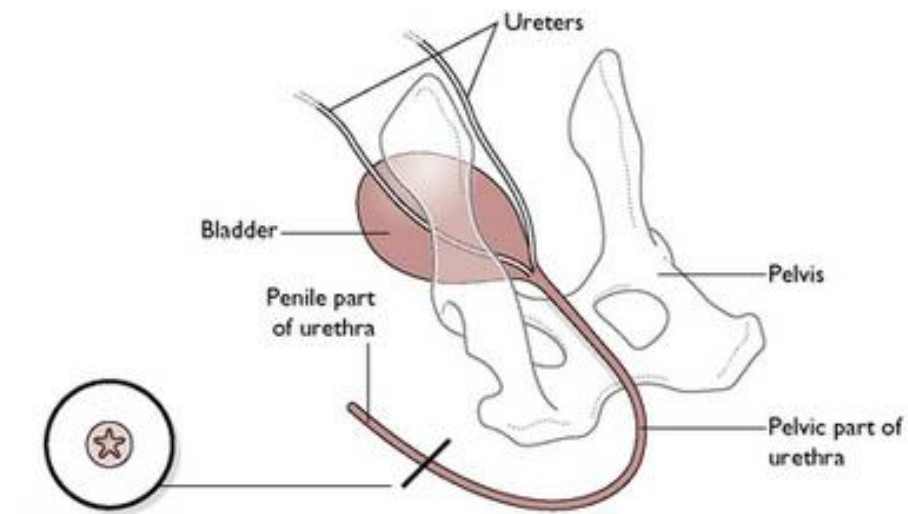

T.S. of the urethra

A

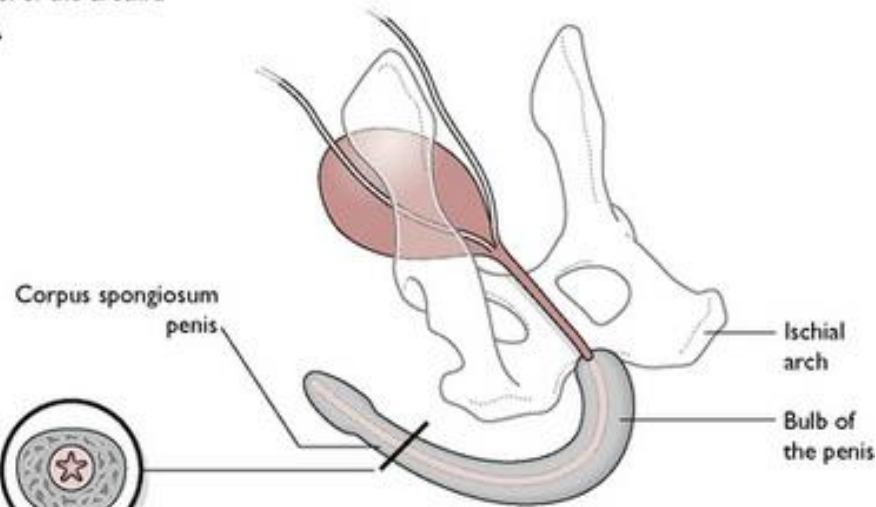

Corpus spongiosum penis surrounding the urethra

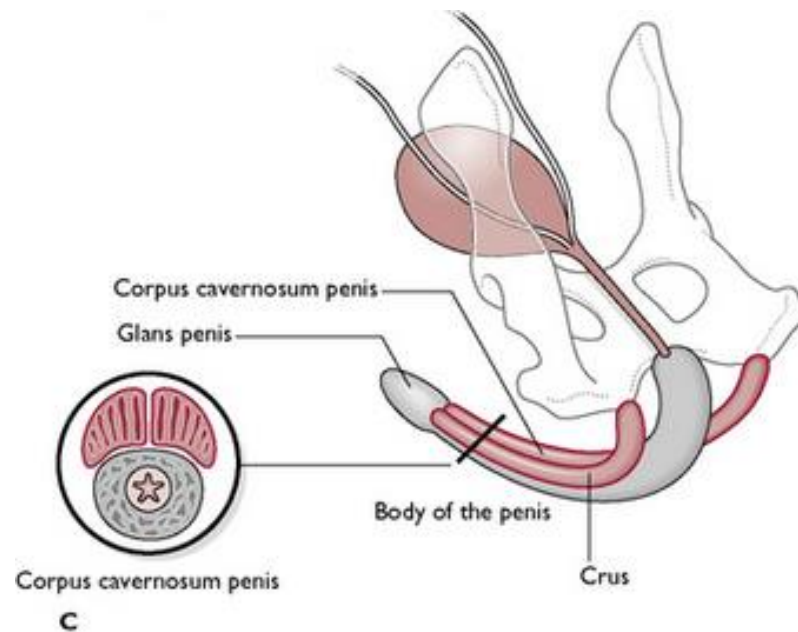

Corpus cavernosum penis

C

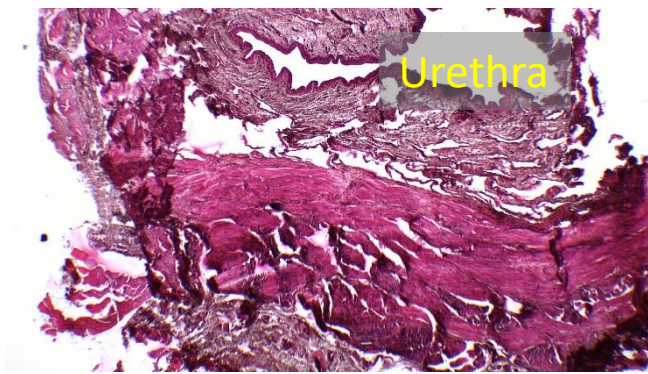

H-073, Urethra, Dog, H.E.

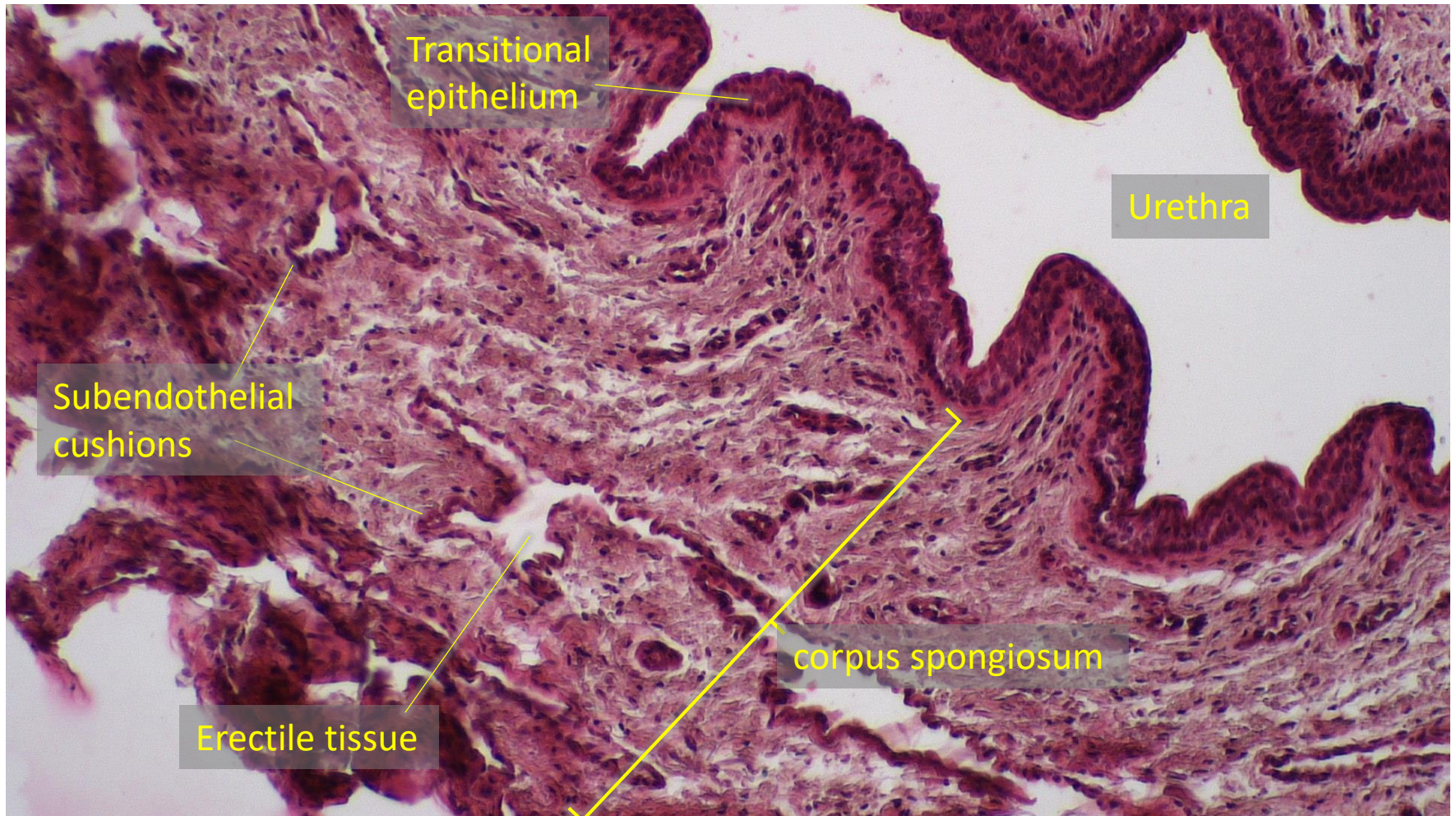

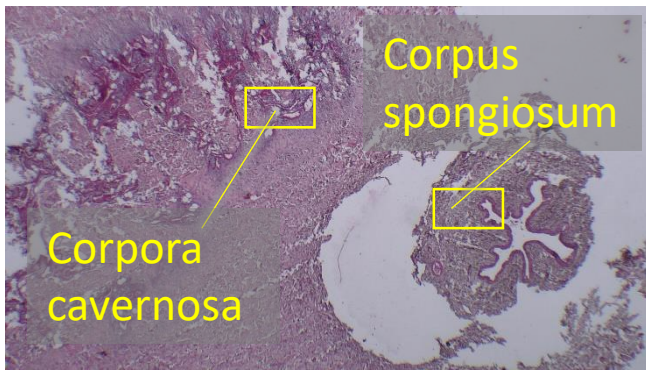

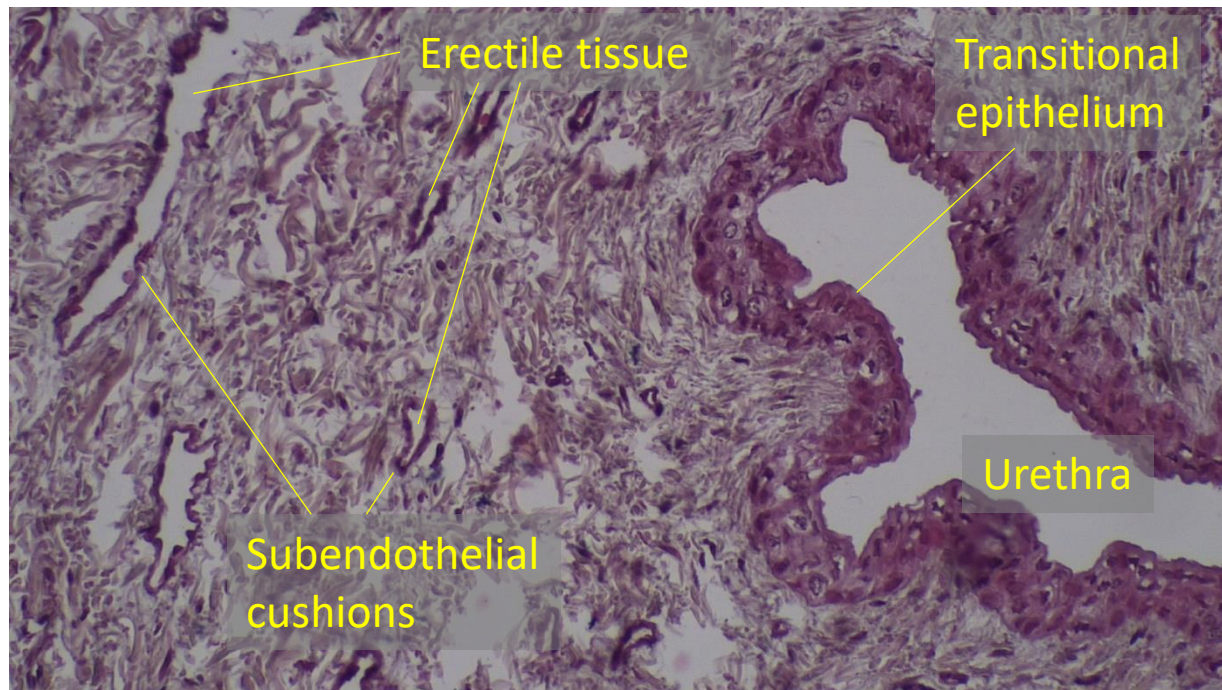

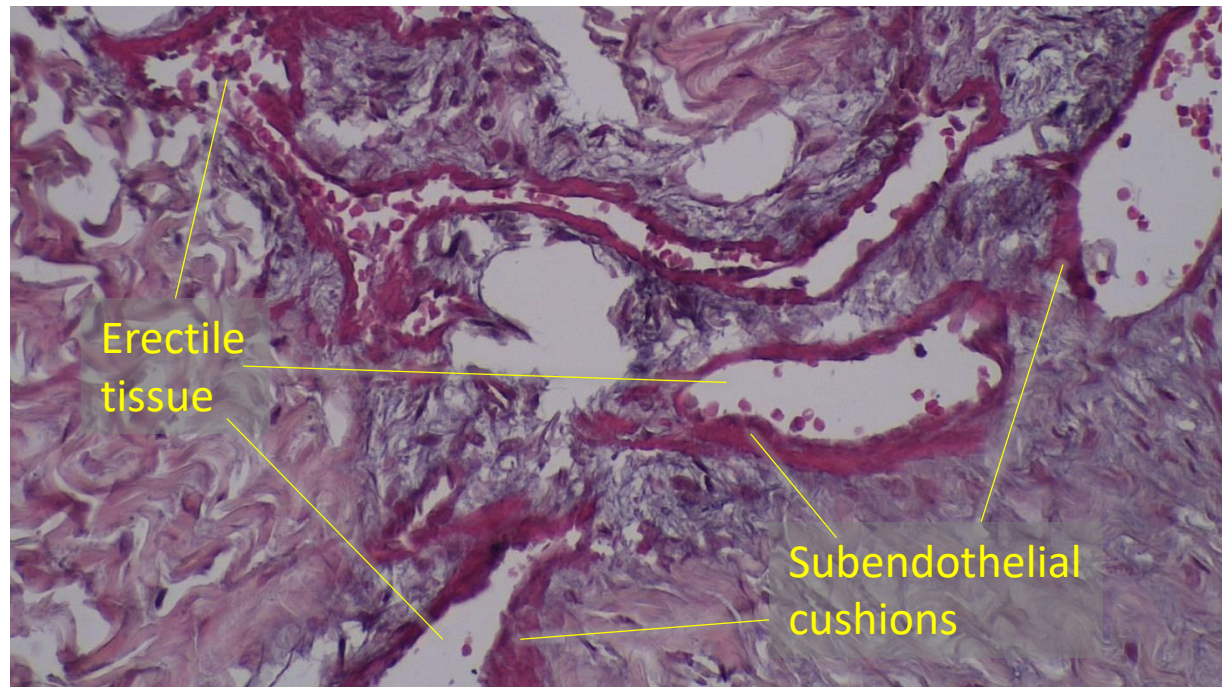

H-077, Aorta,
parathyroid gl. &
penis, Dog, H.E.

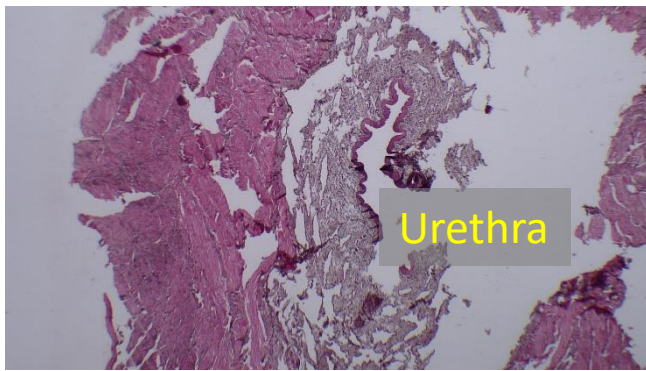

H-078, Urethra, Dog, H.E.



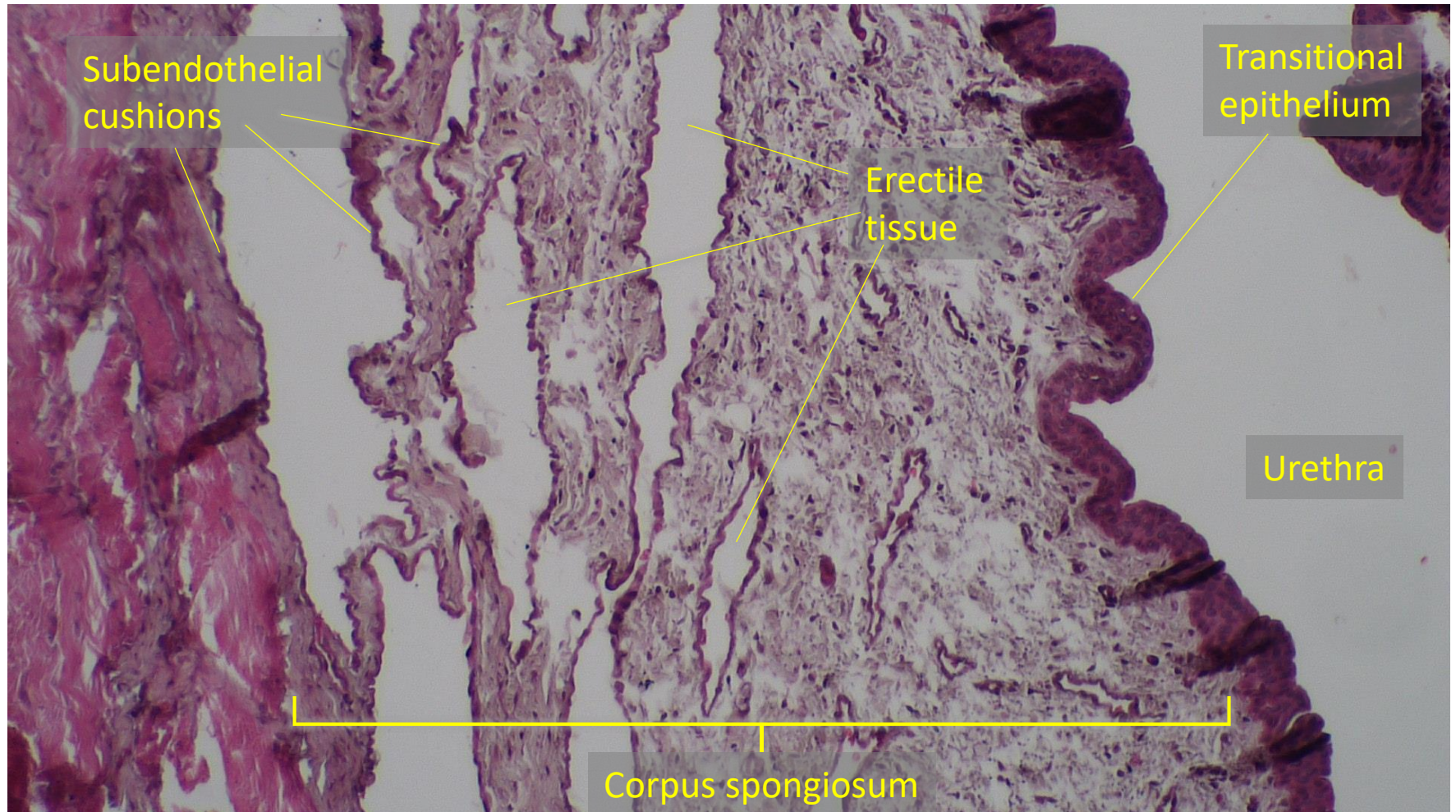

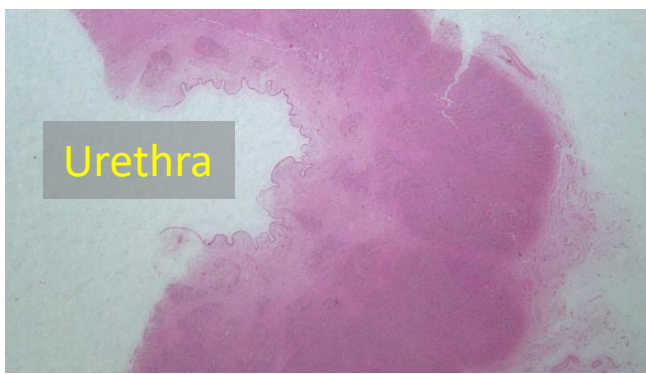

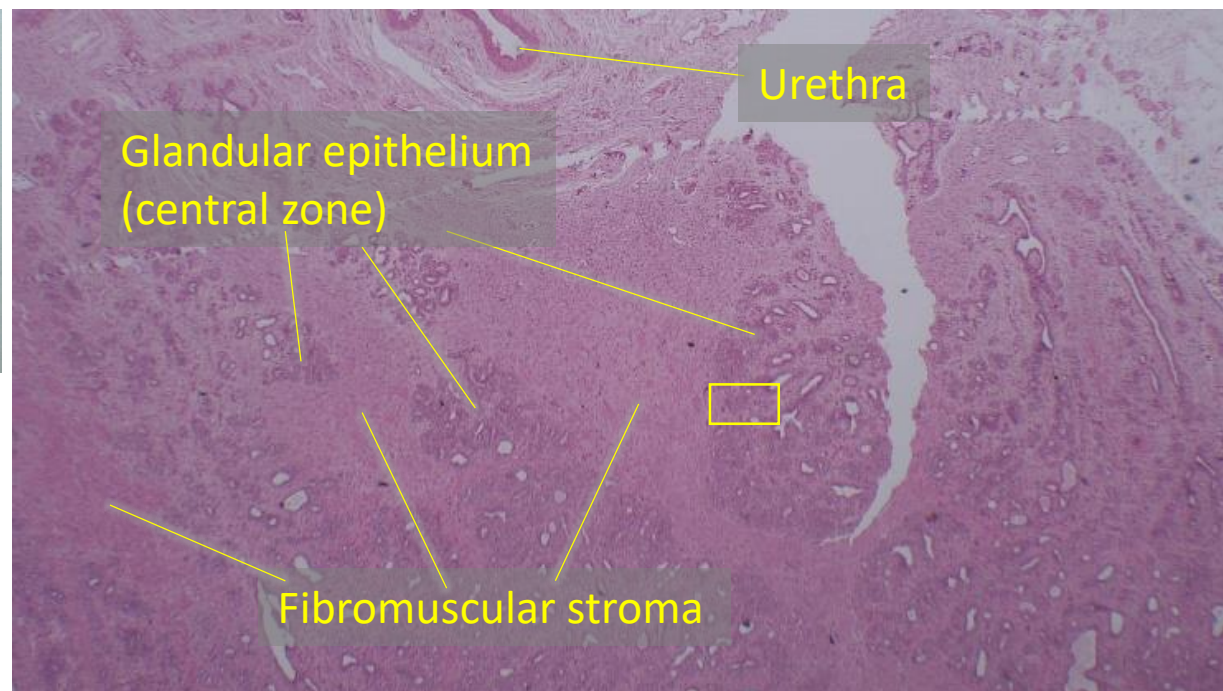

H-227, Prostate
gland & urinary
bladder, Dog, H.E.

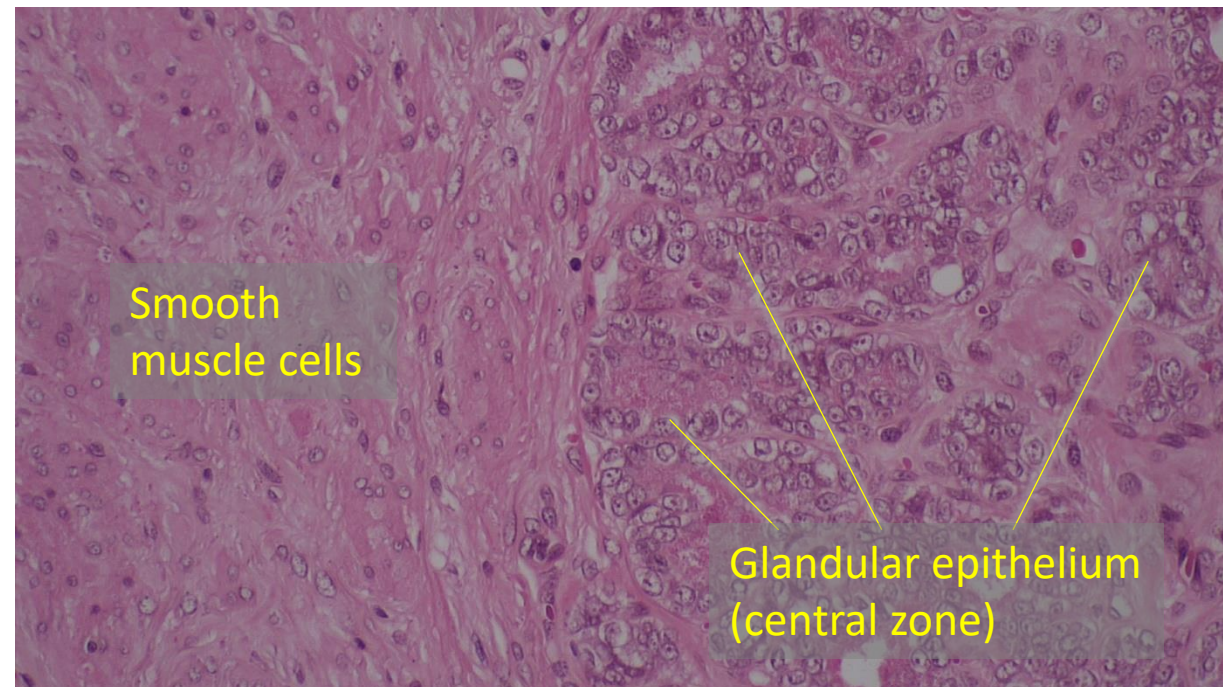

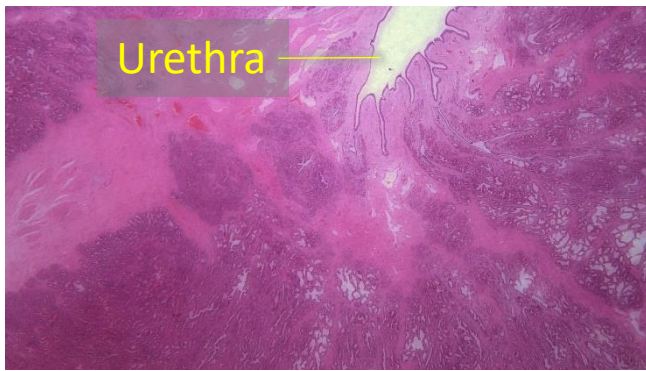

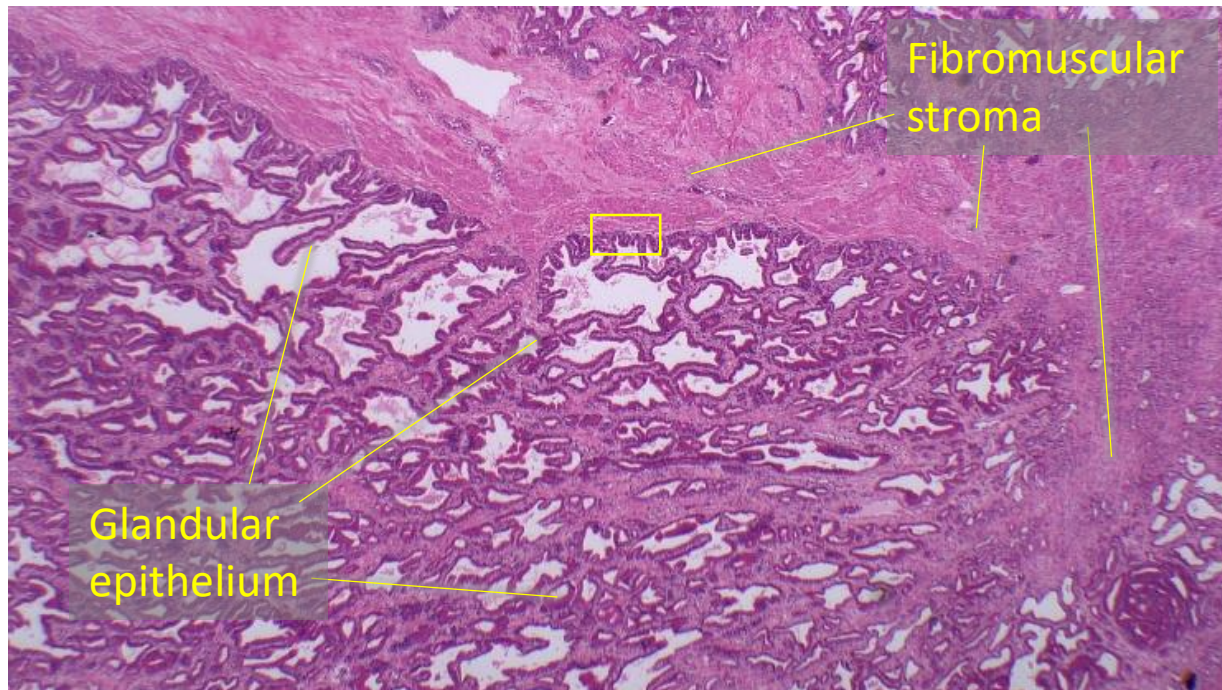

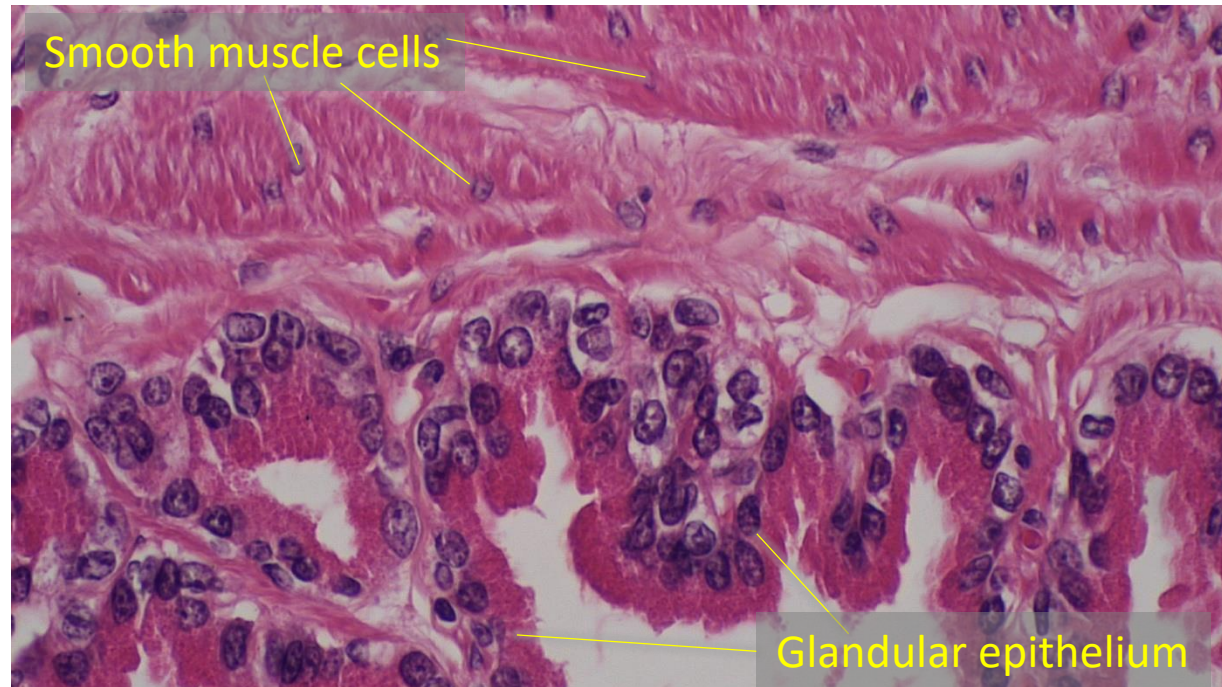

H-228, prostate
gl., Dog, H.E.



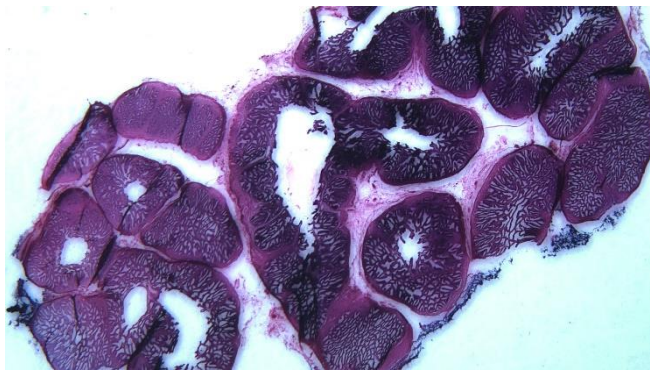

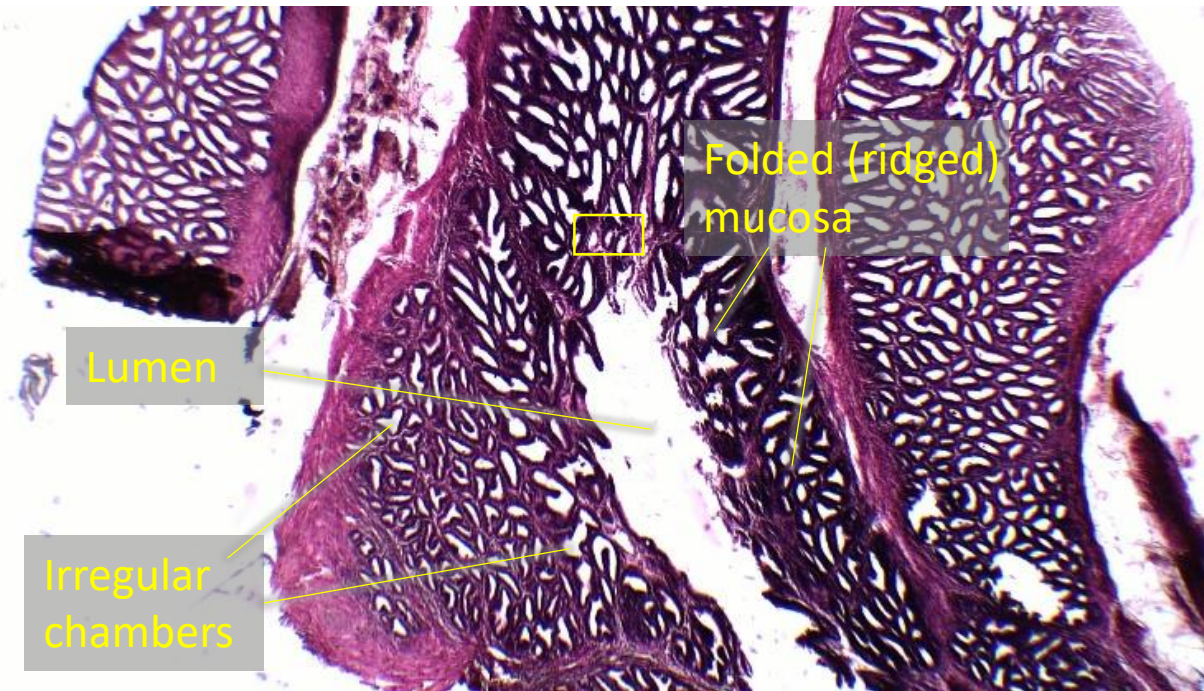

H-036, **Seminal vesicle**, Monkey, H.E.





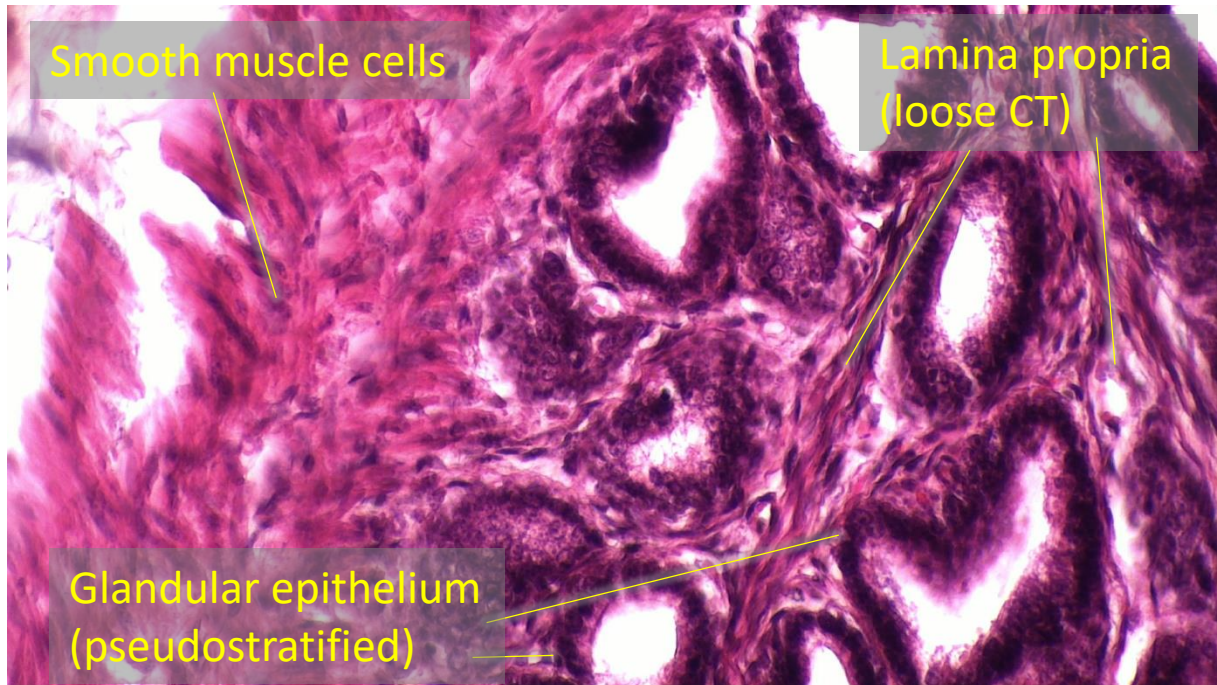

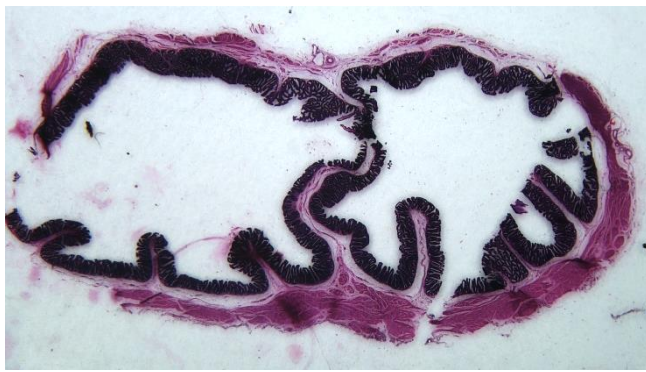

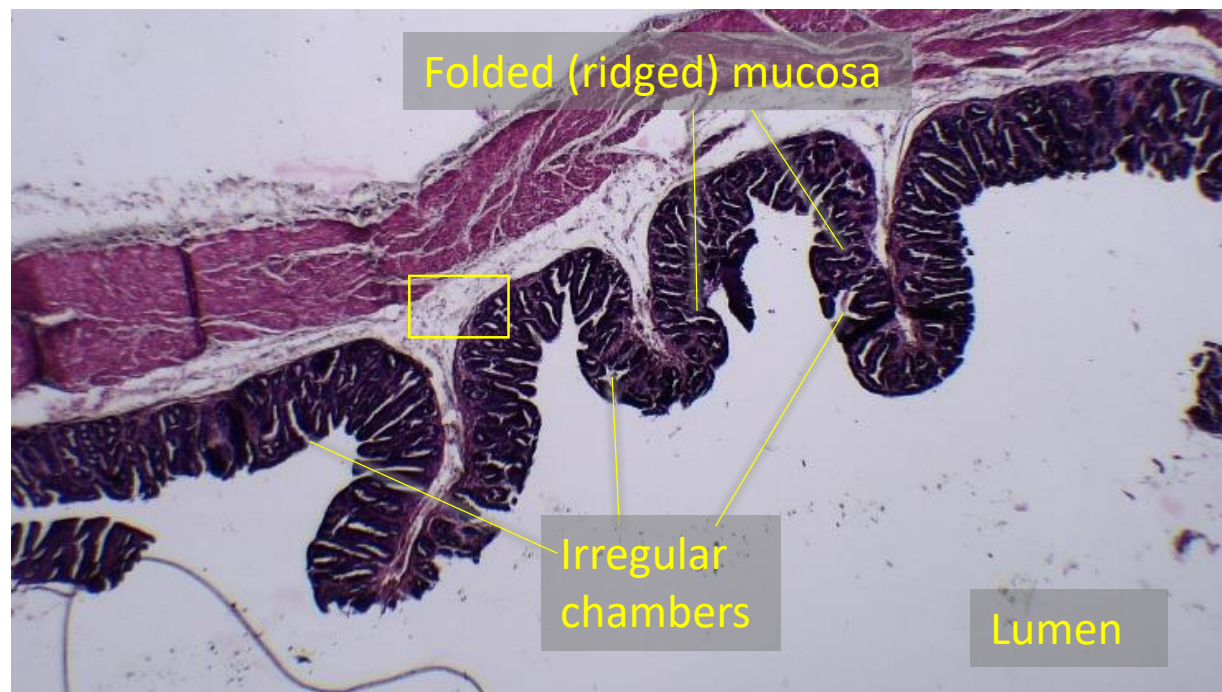

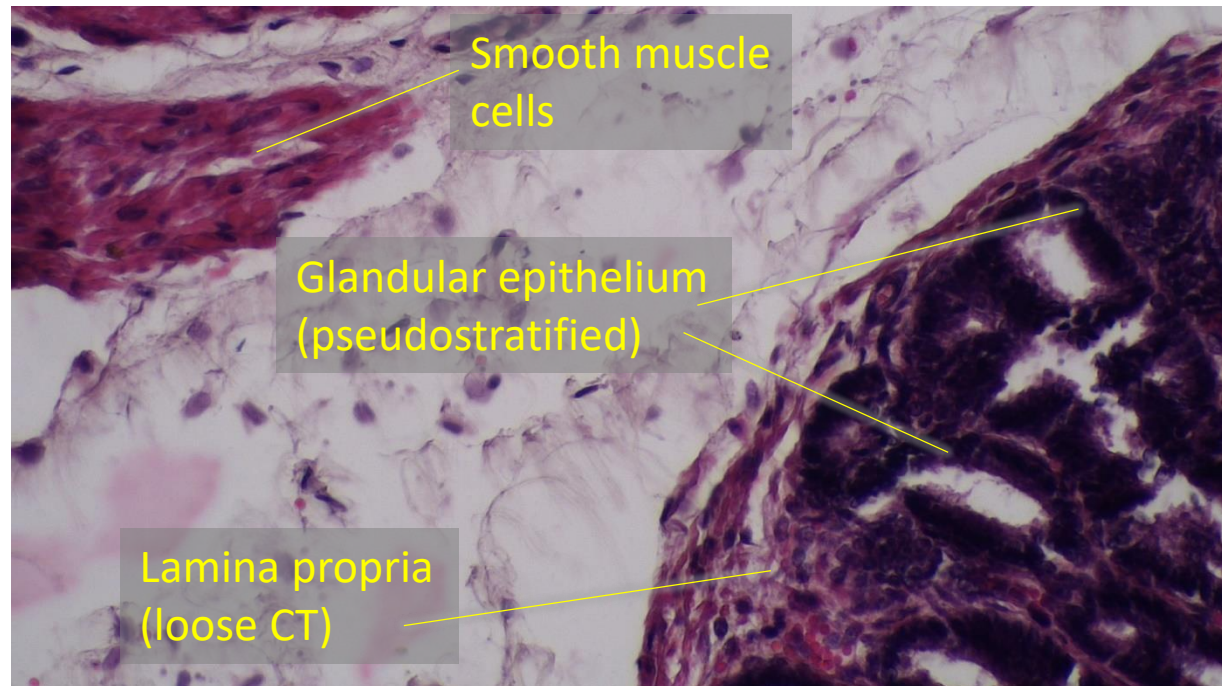

H-063, **Seminal vesicle**, Rabbit, H.E.

H-138, Seminal
vesicle, kidney,
testis & skull, Rat,
H.E.

