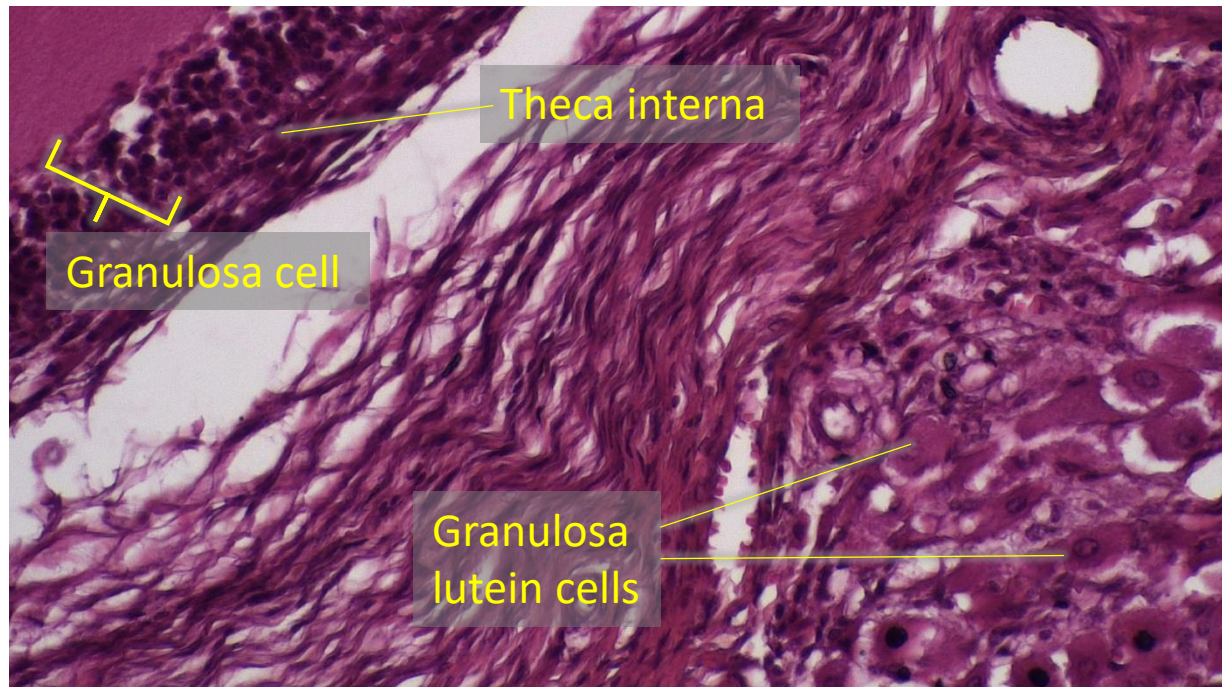
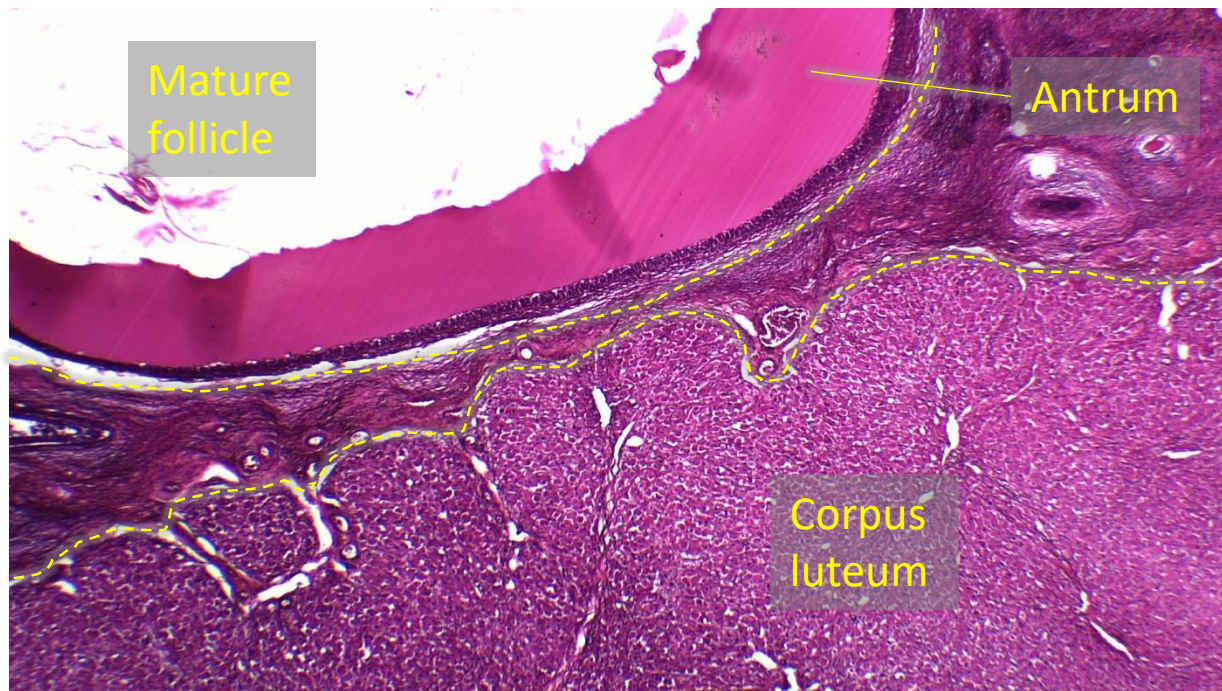
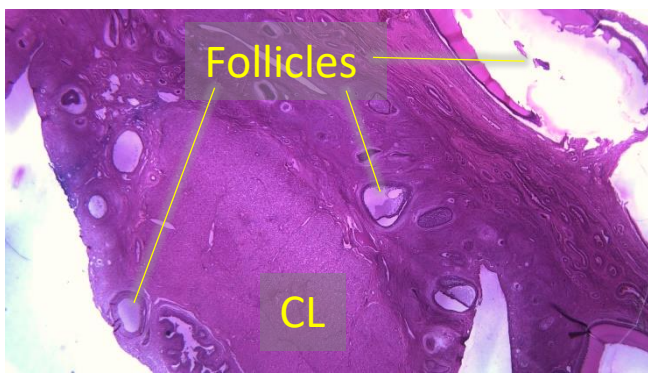
H-009, Ovary, Pig,
H.E.

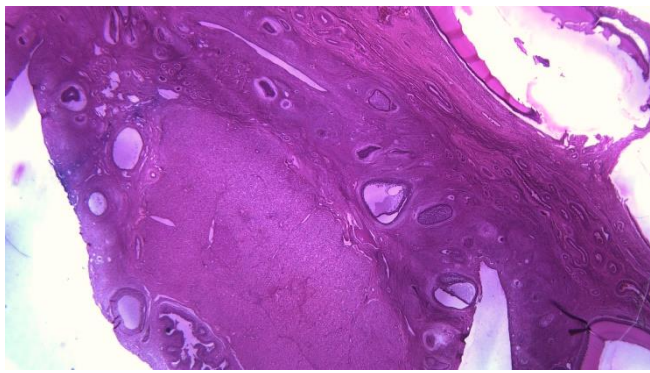

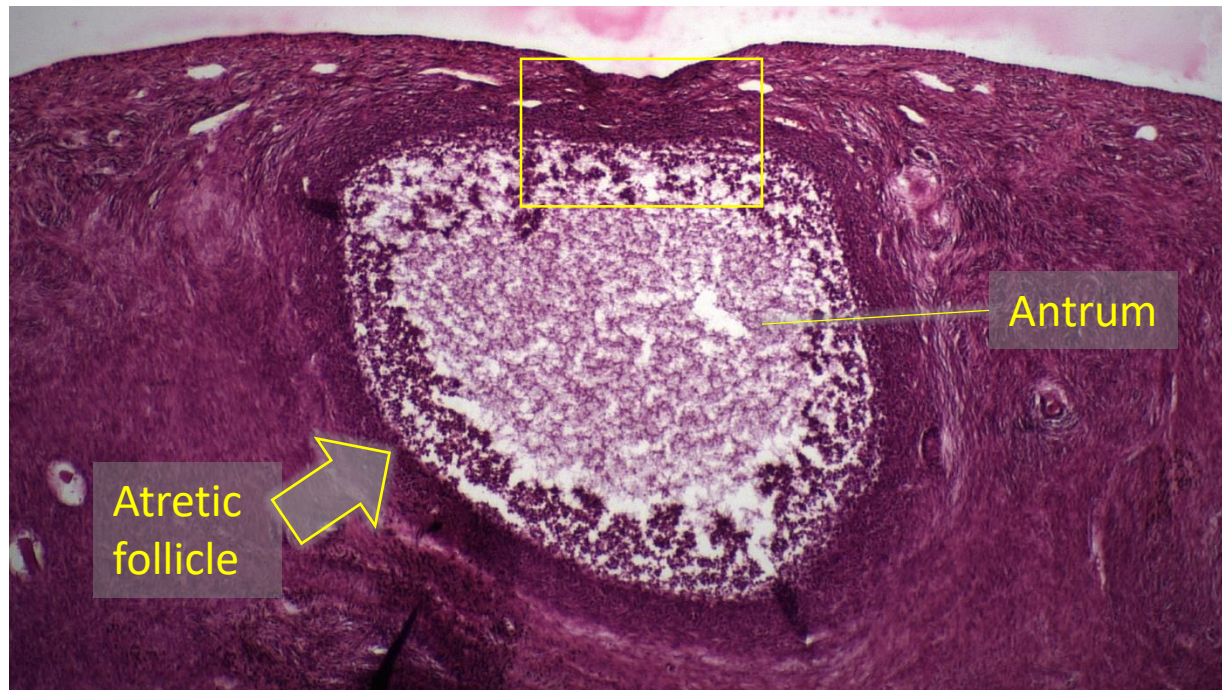

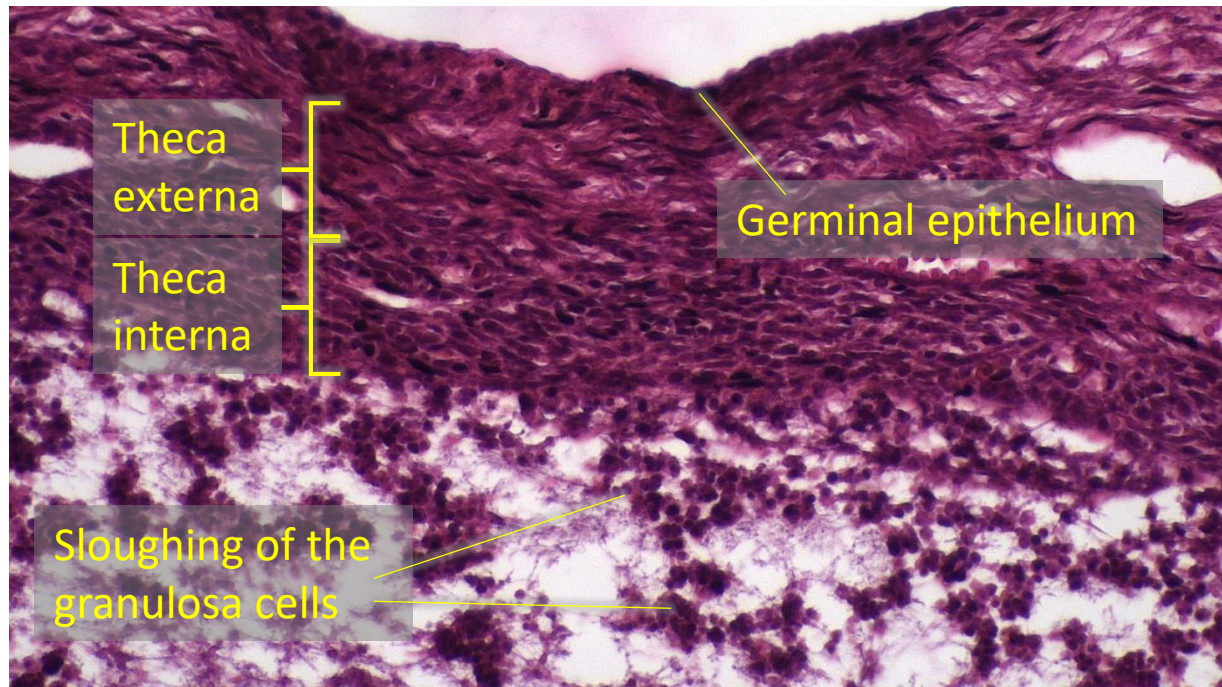

H-009, Ovary, Pig,
H.E.

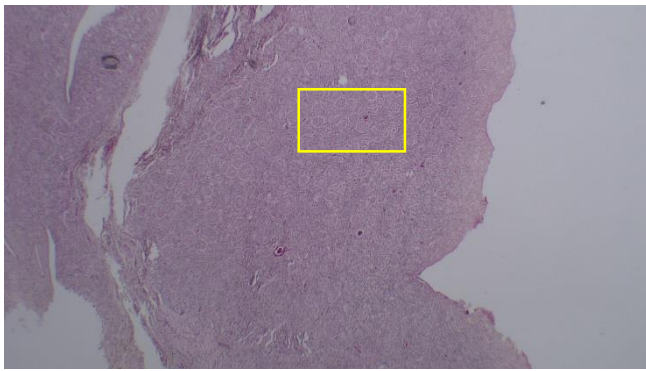

H-208, **Ovary**, uterus, cervix & lymph node of intestine, Pig, H.E.

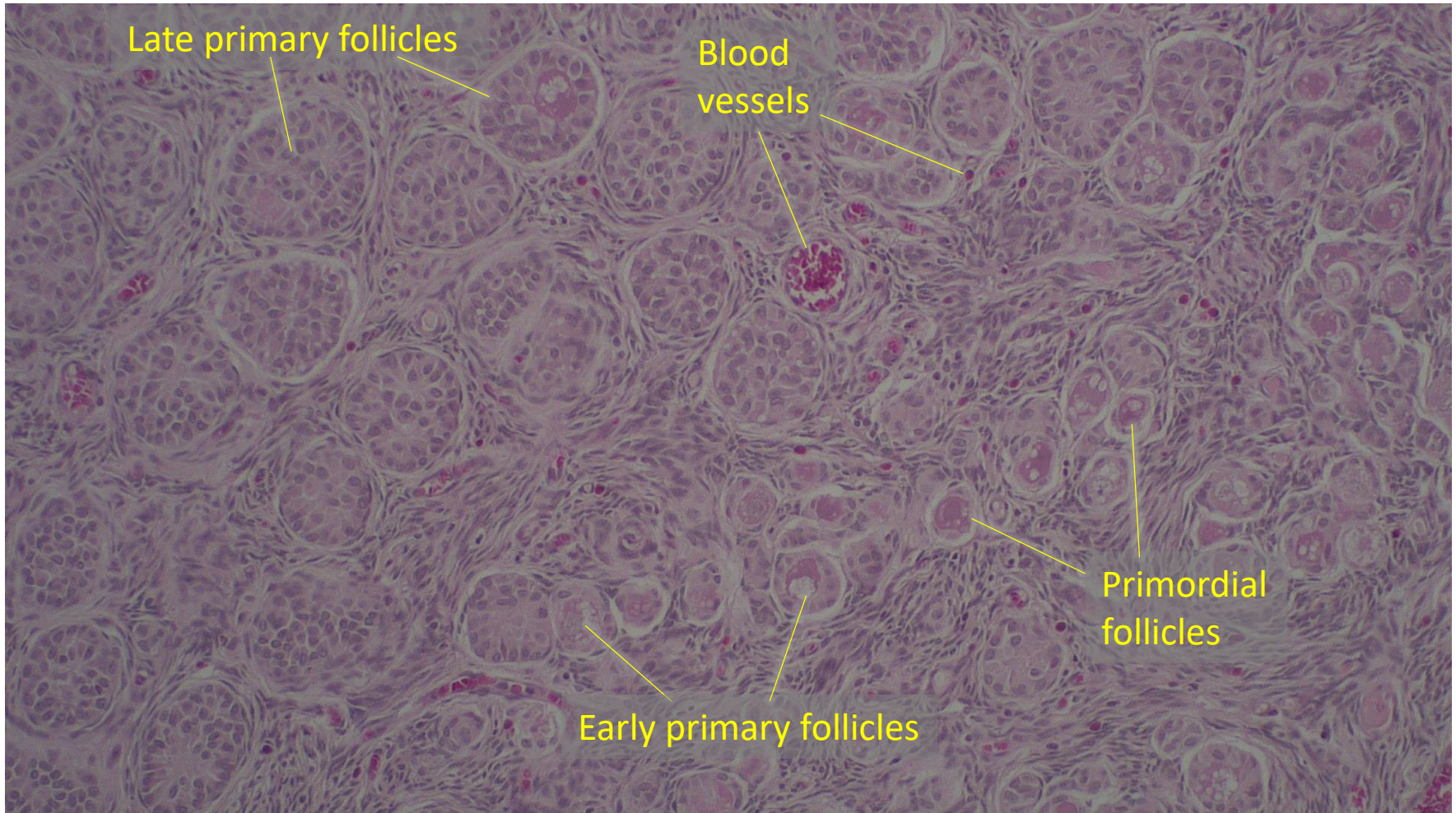

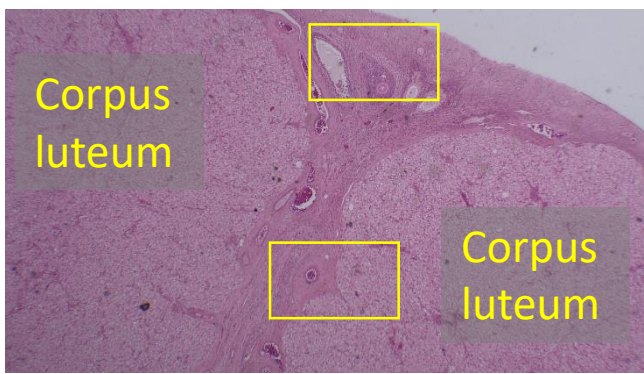

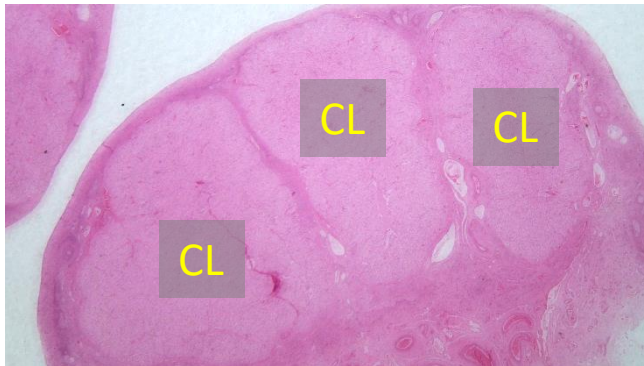

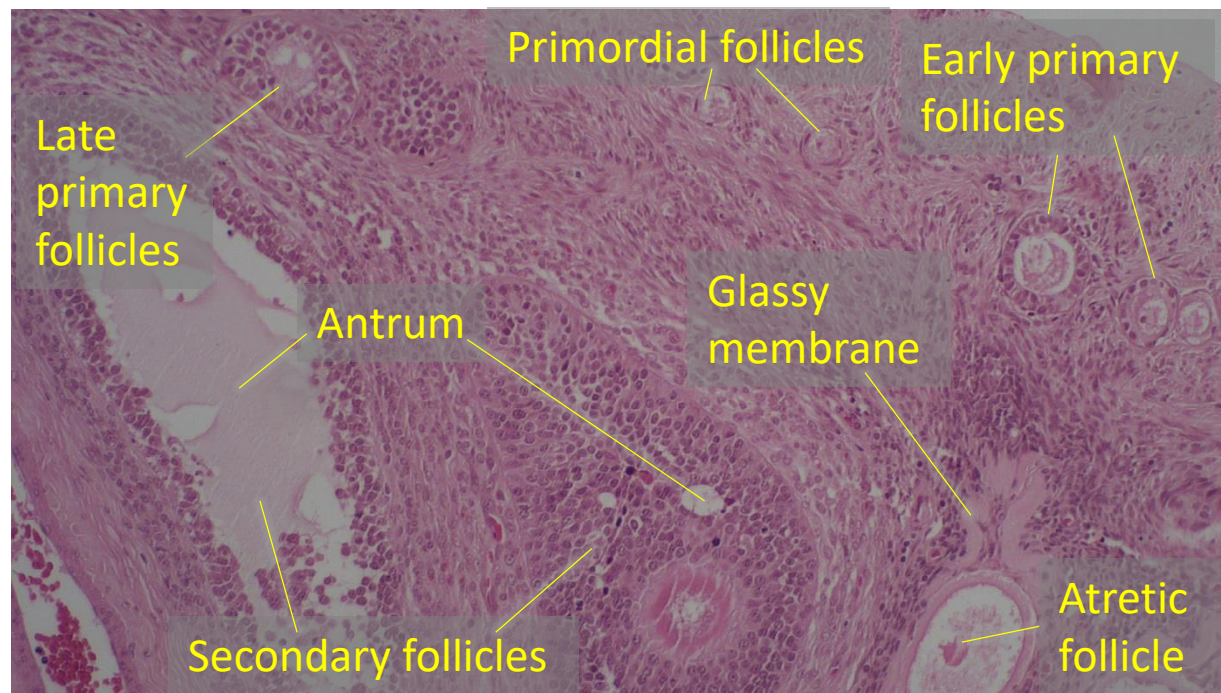

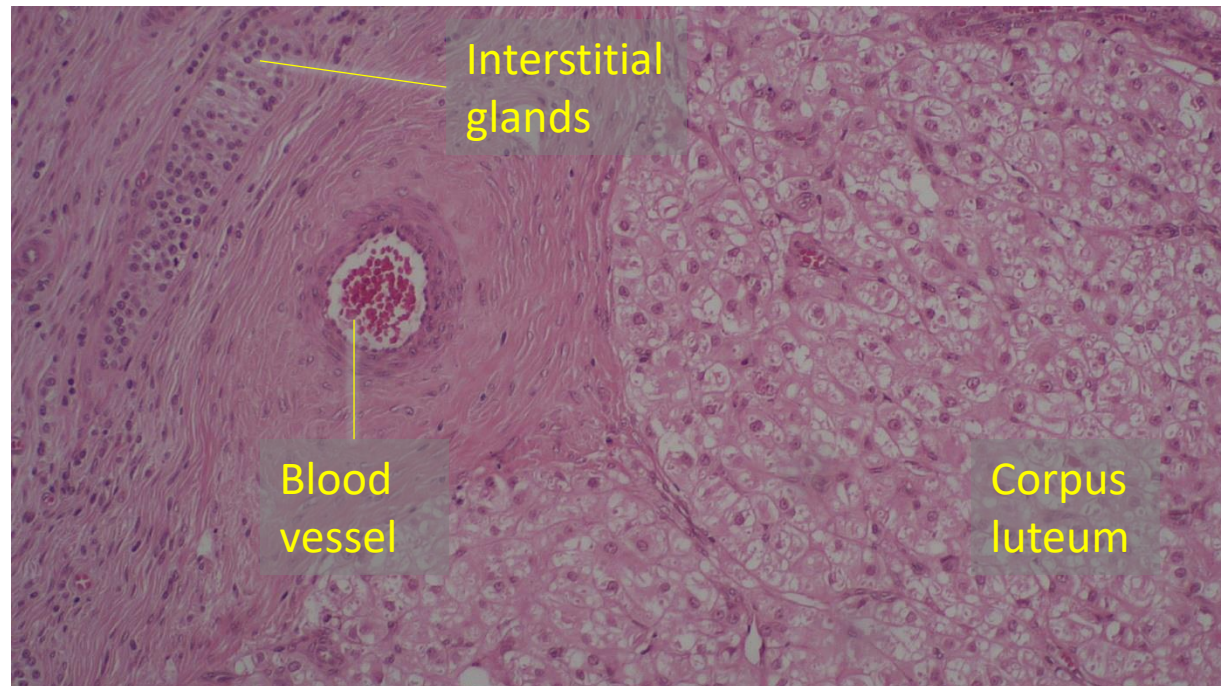

H-225, Ovary & corpus luteum, Dog, H.E.

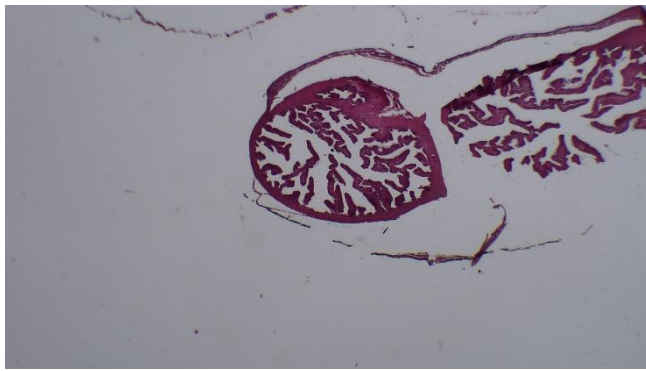

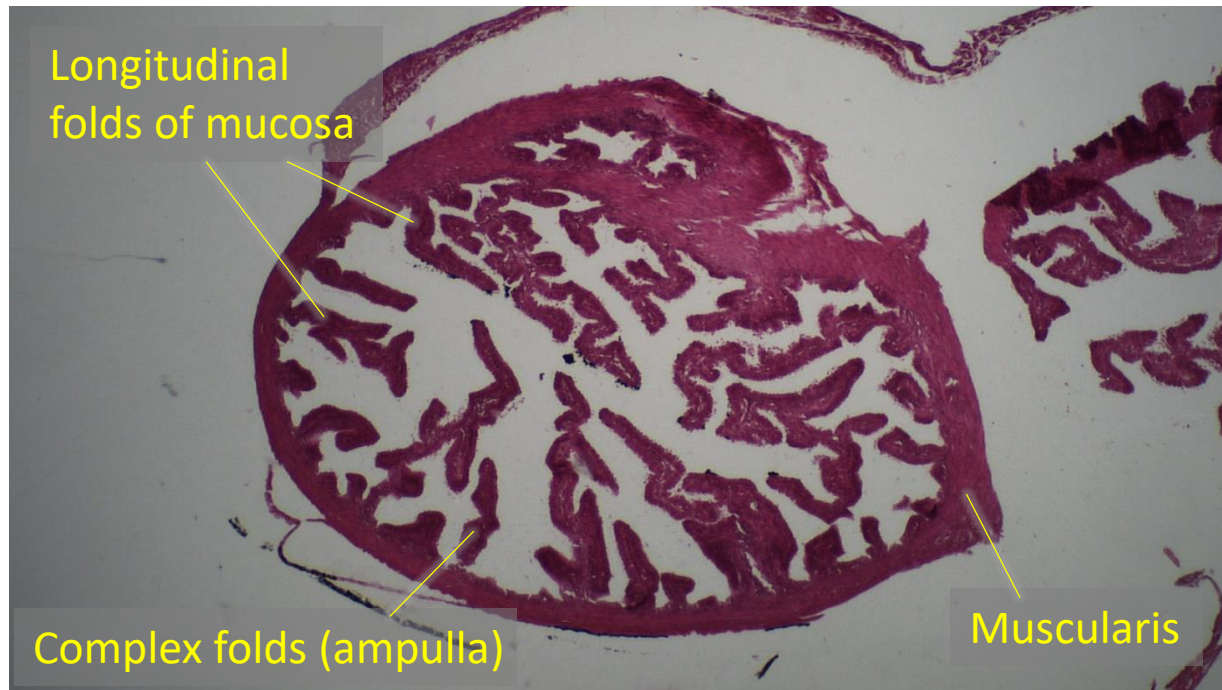

H-015, Uterine tube, Pig, H.E.

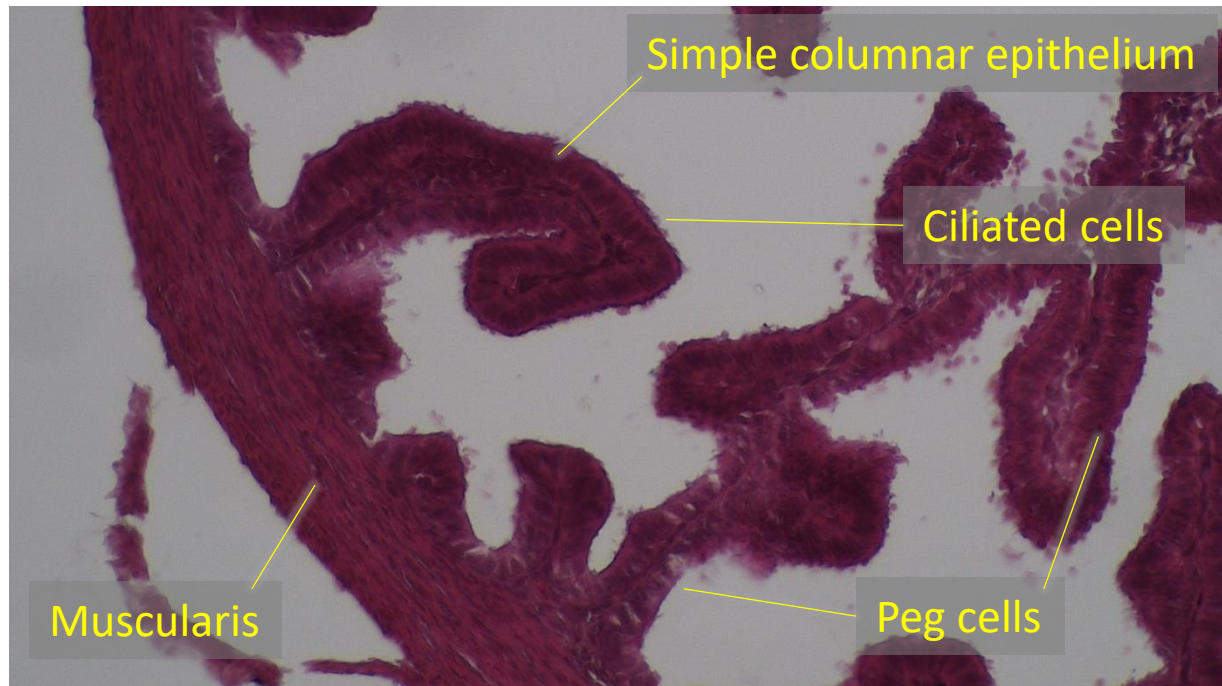

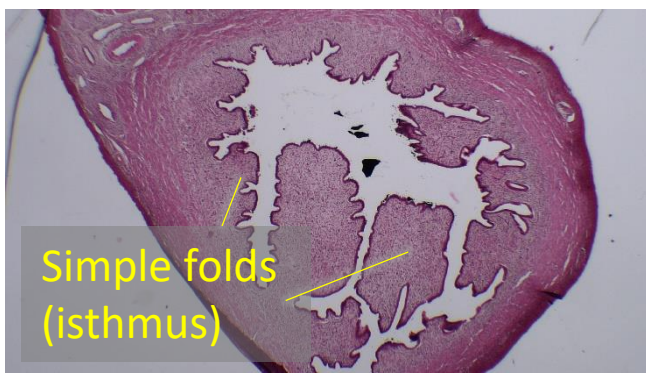

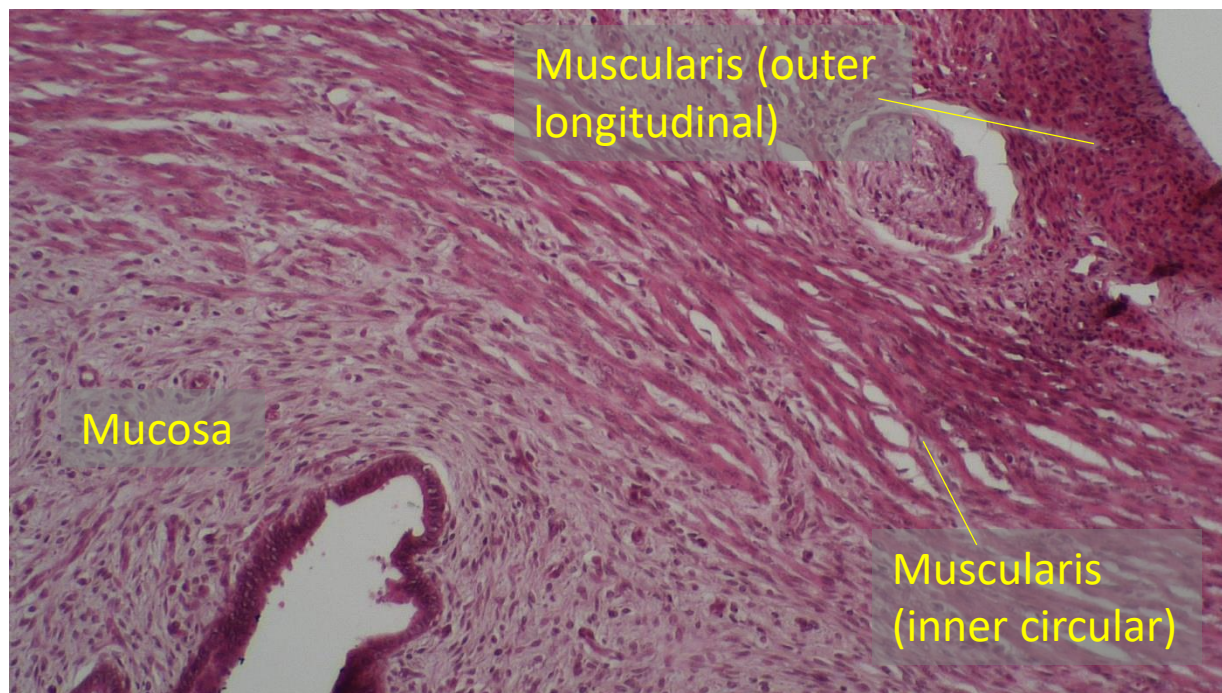

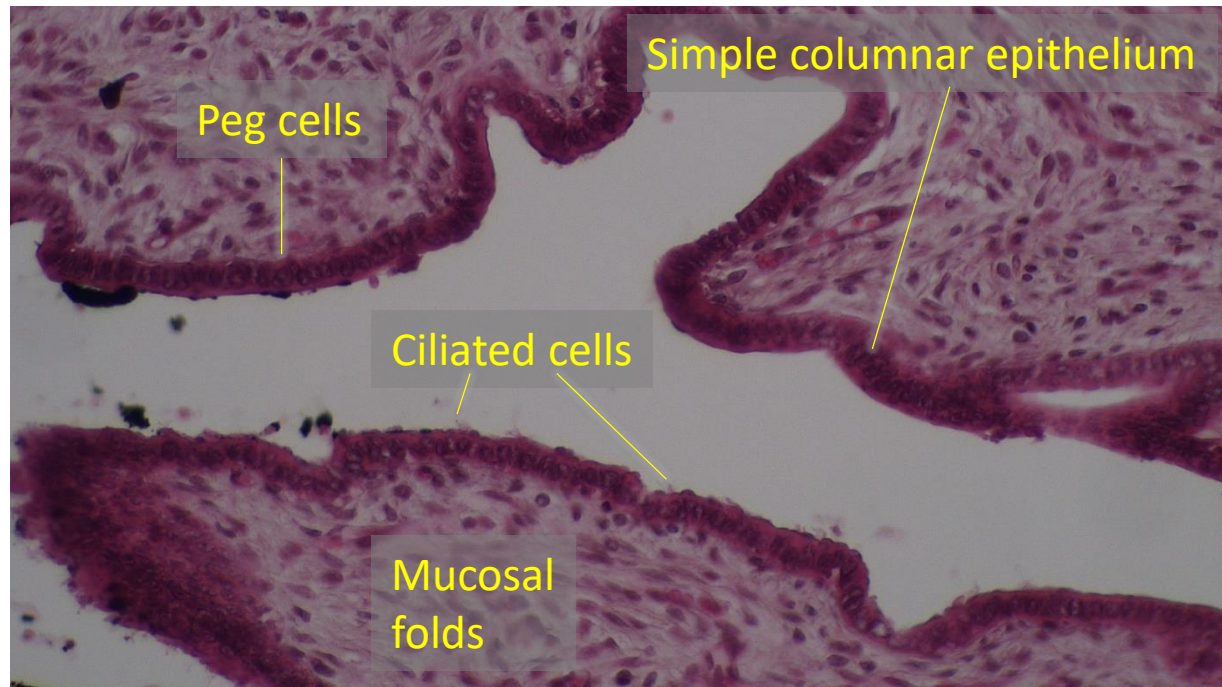

H-016, Oviduct,
Pig, H.E.



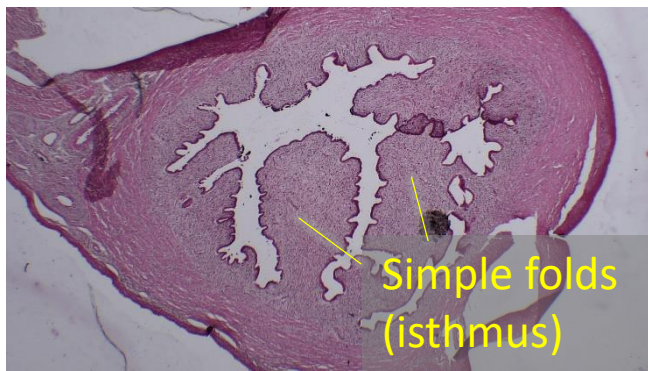

H-093, **Oviduct**, Dog, H.E.



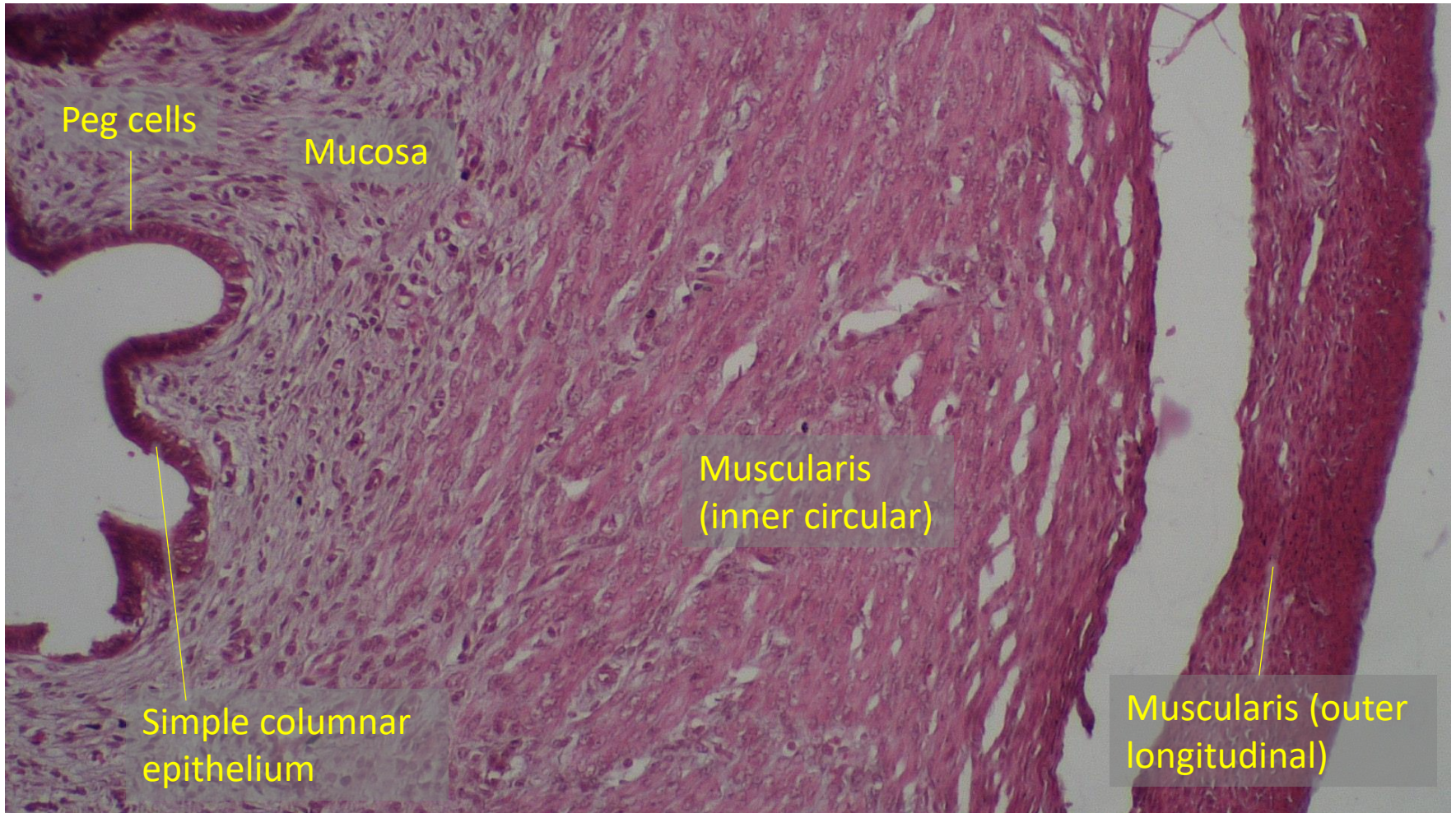

H-060, Uterus,
Goat, Resorcin-
fuchsin

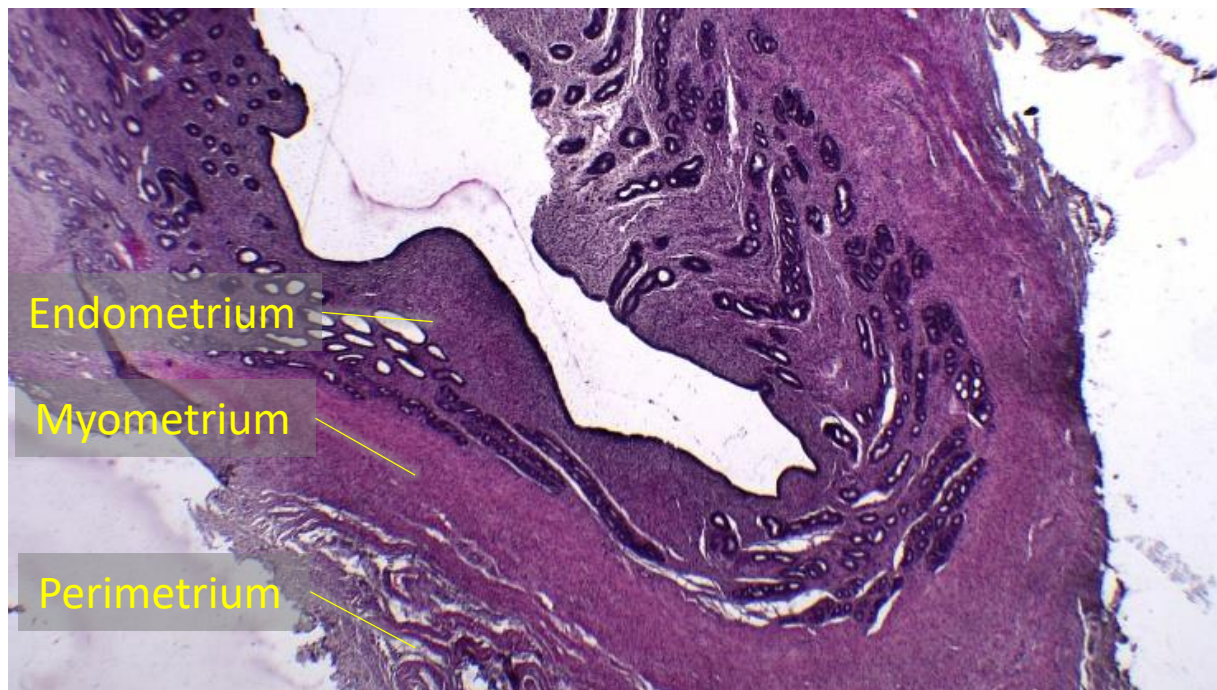

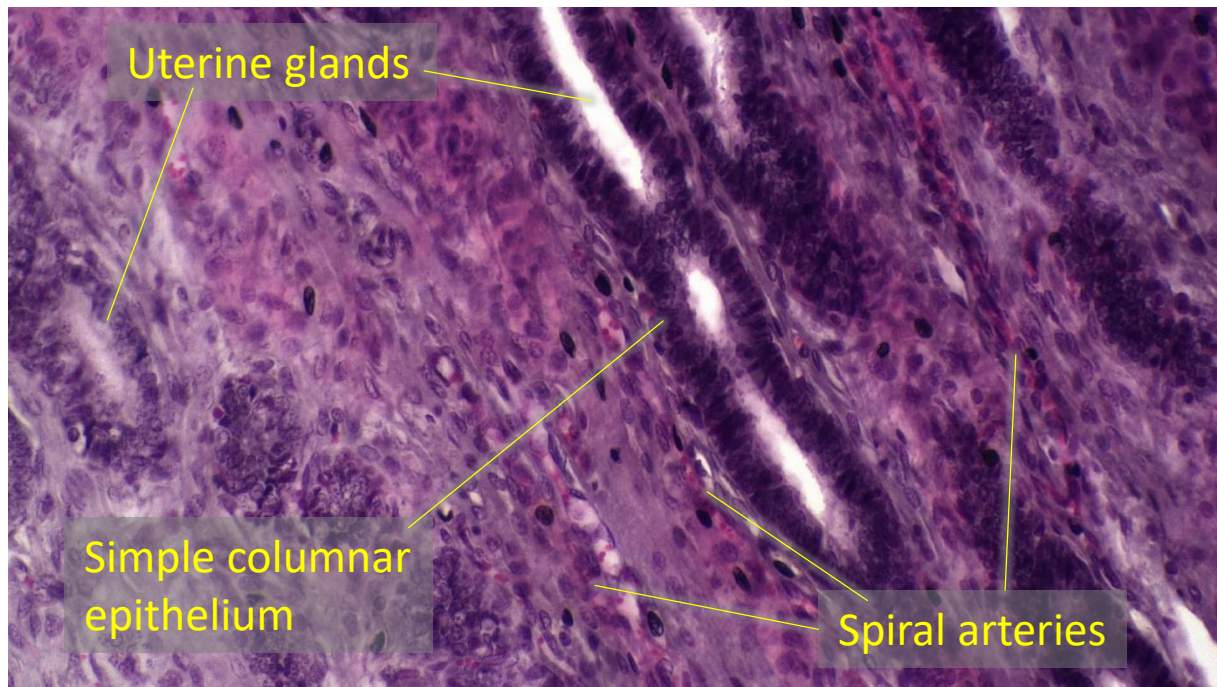

H-092, Uterine
horn, Pig, H.E.

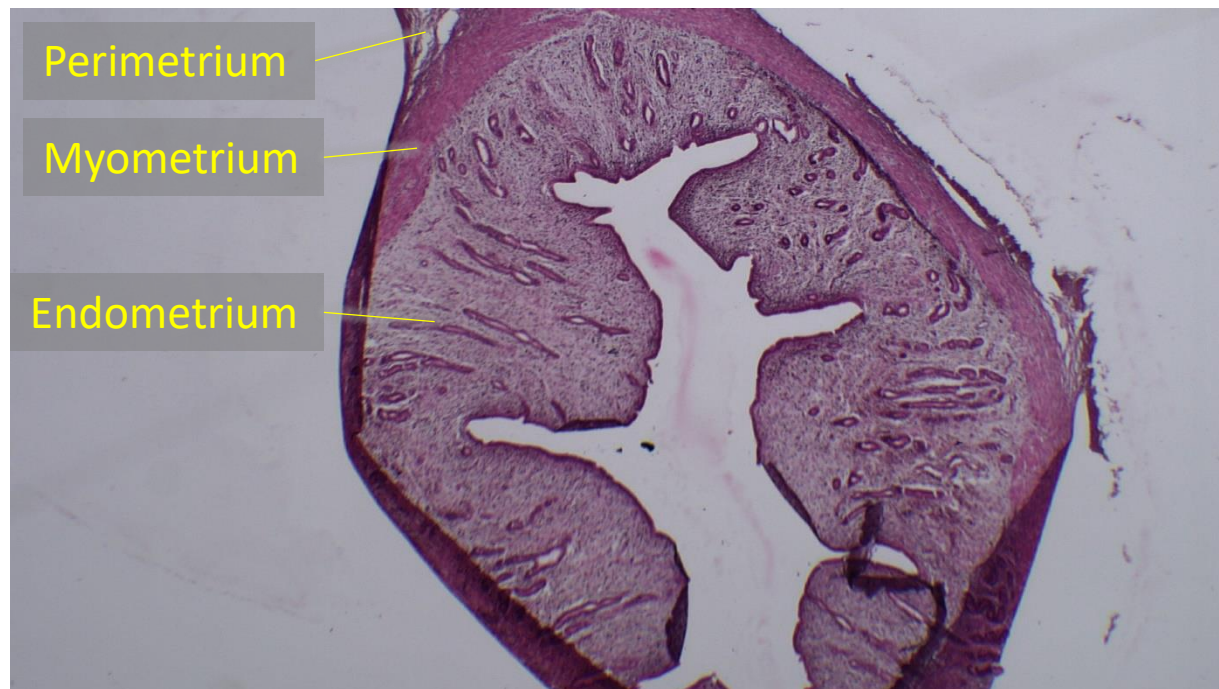

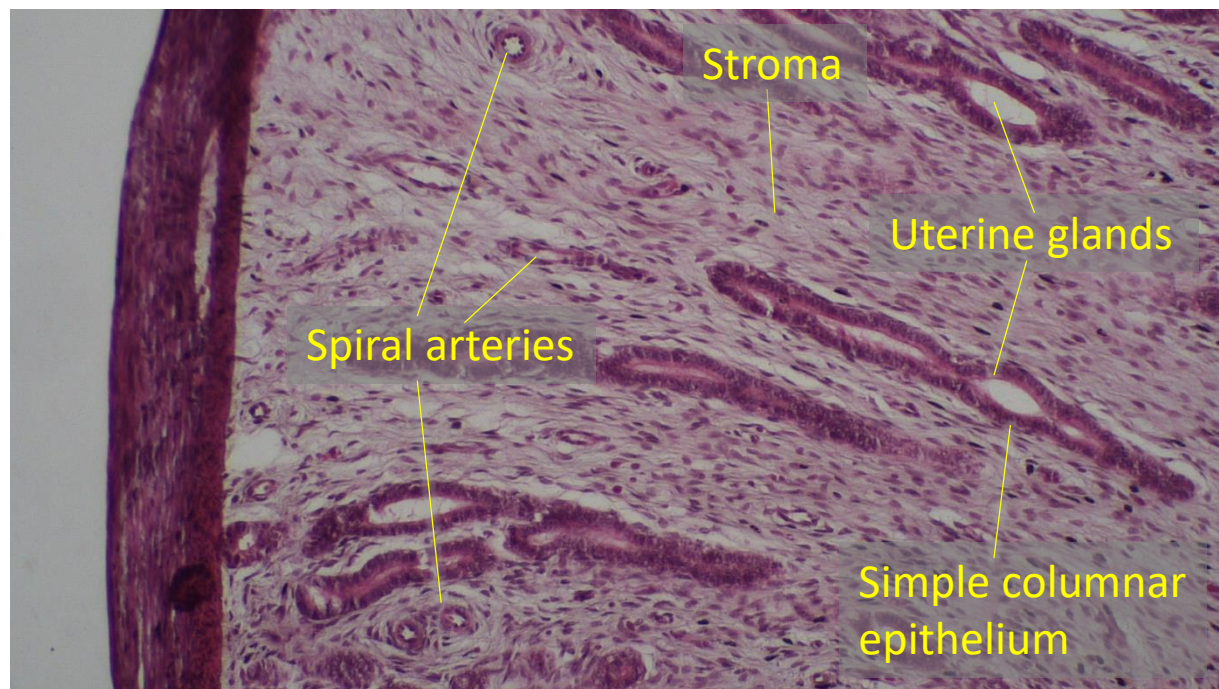

H-123, Uterus,
Cow, H.E.

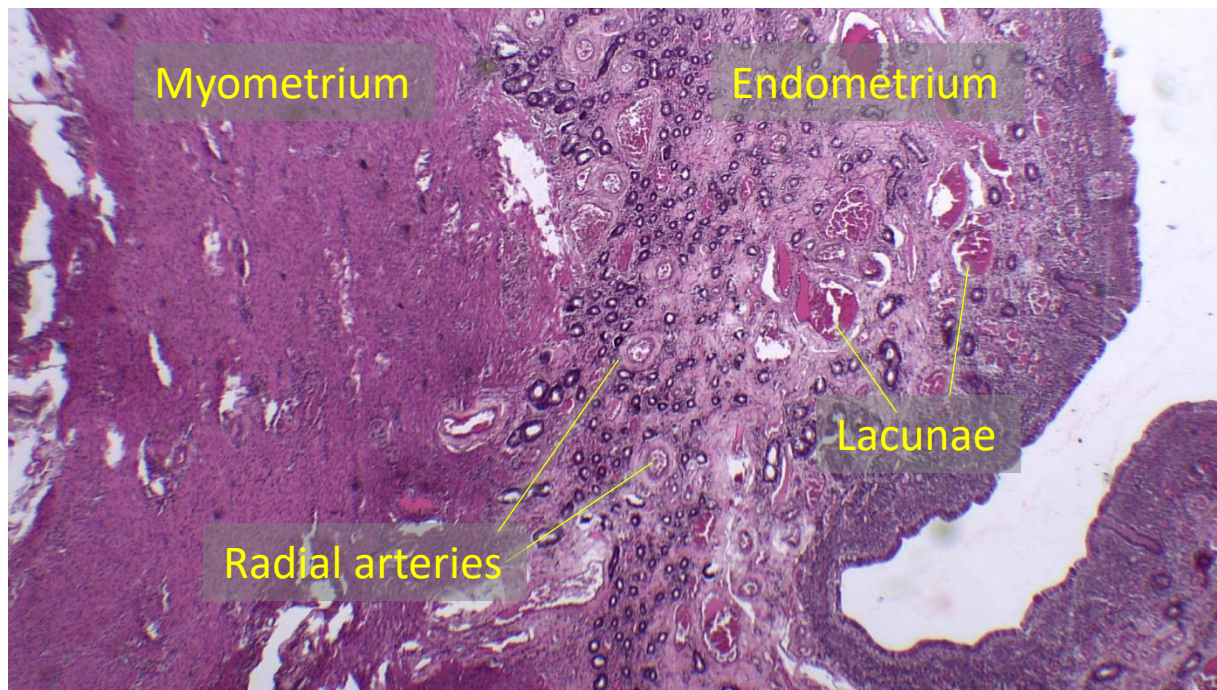

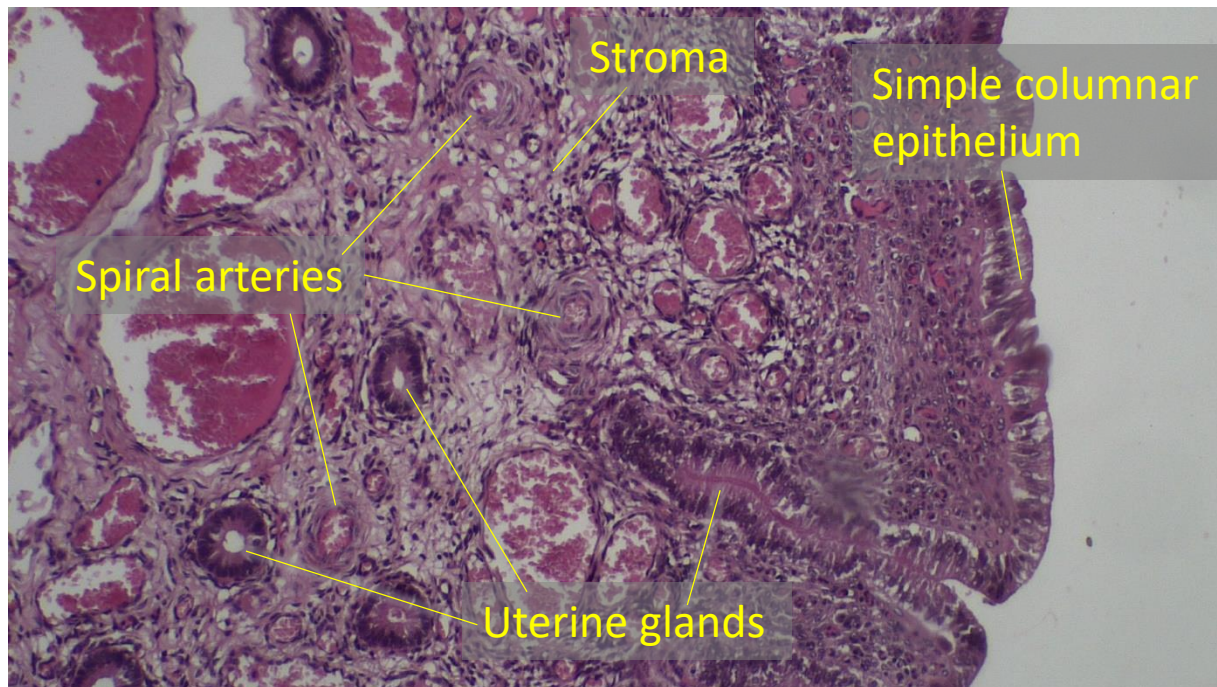

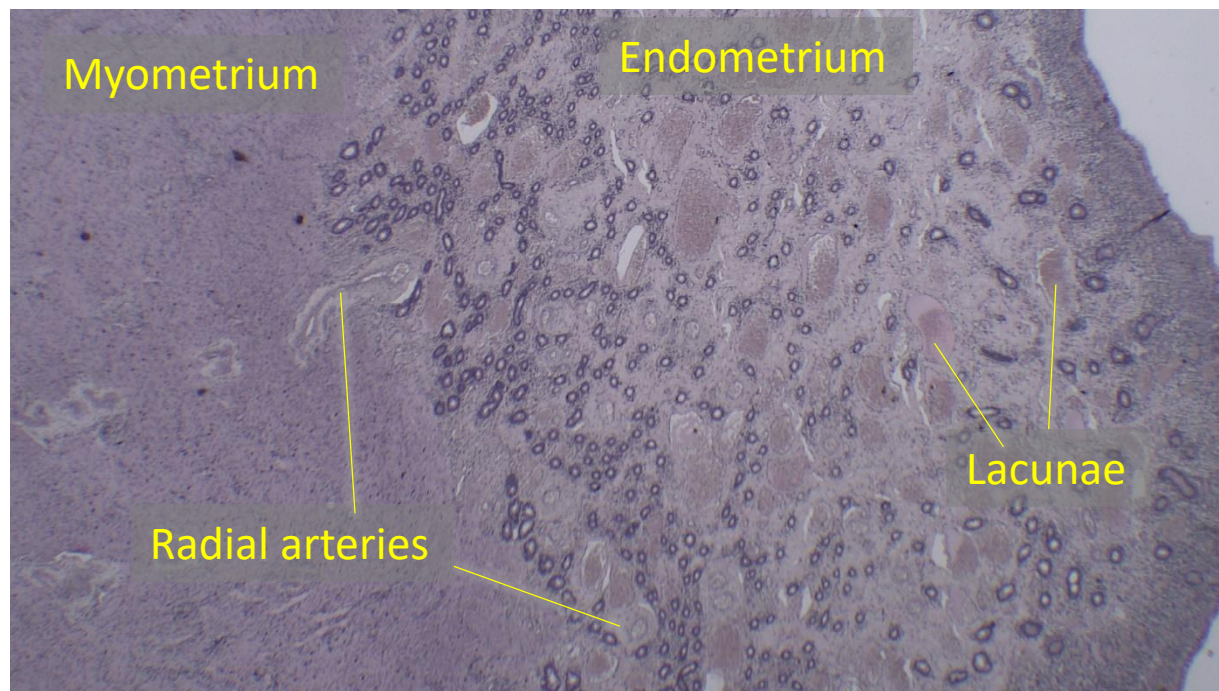

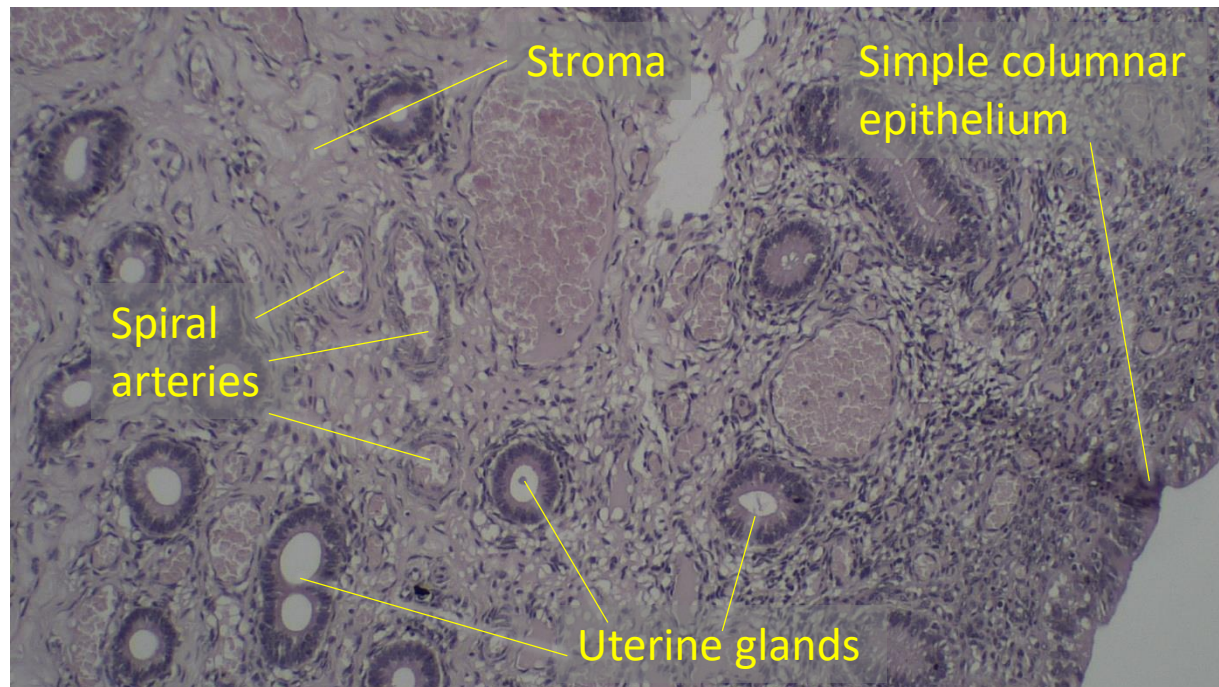

H-152, Uterus, Ox,
H.E.

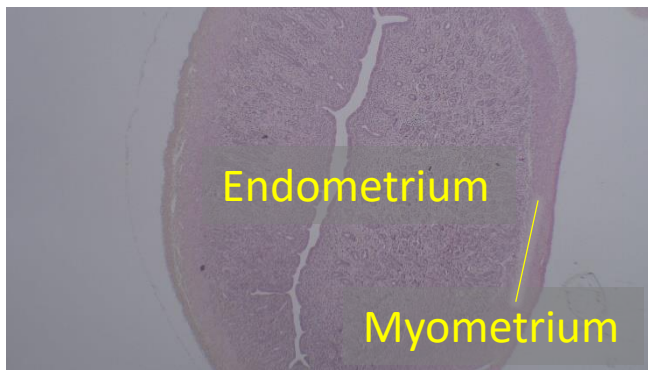

H-208, Ovary, uterus, cervix & lymph node of intestine, Pig, H.E.



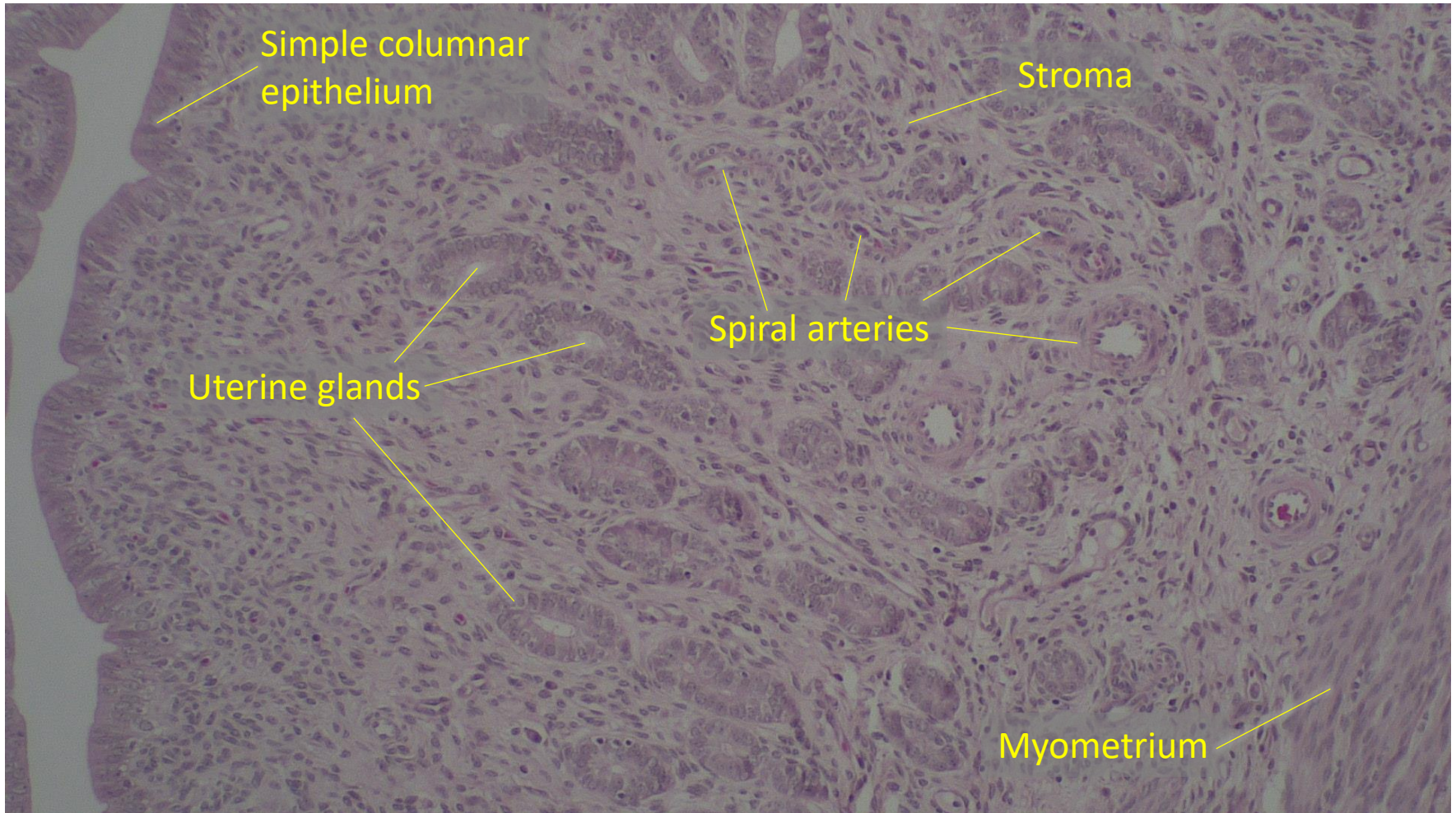

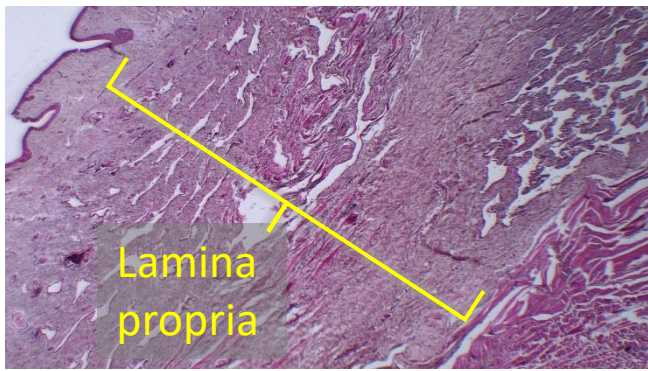

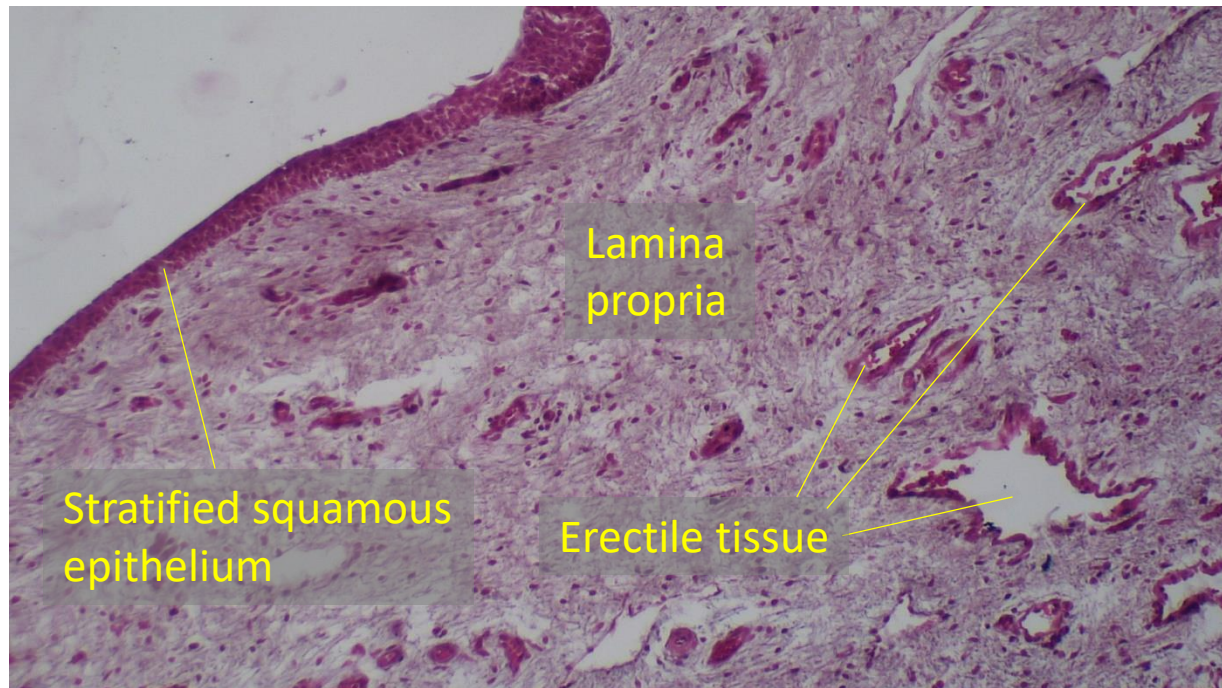

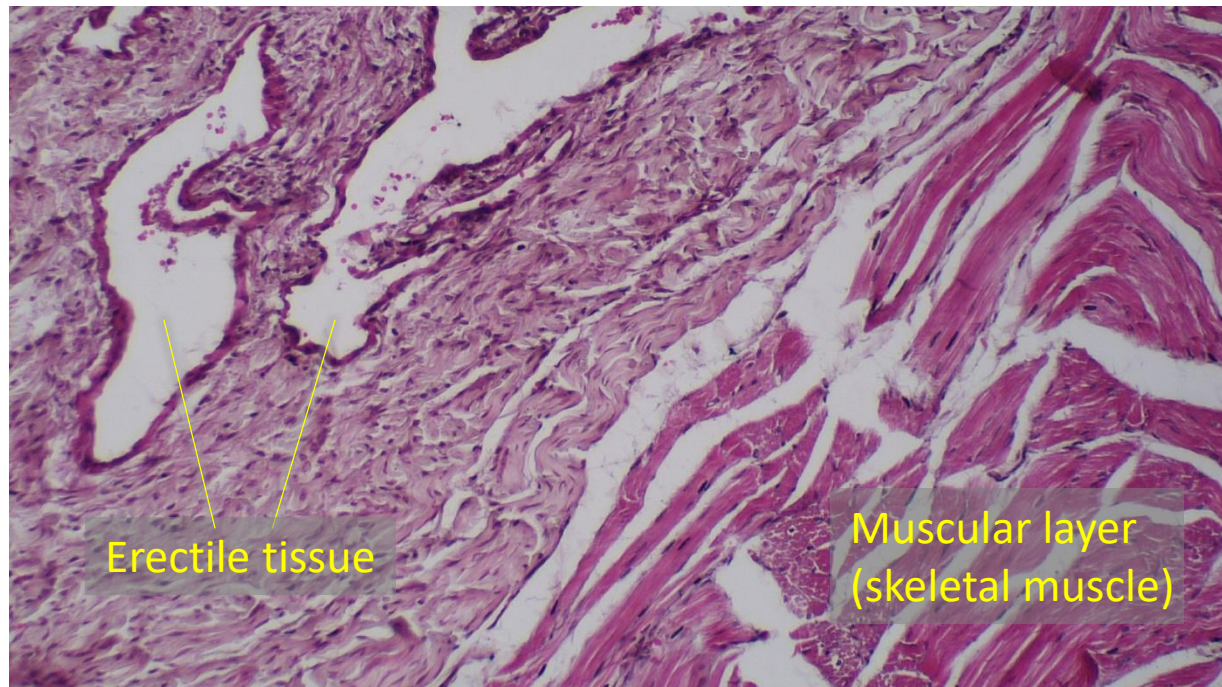

H-100, **Vagina**,
Pig, H.E.



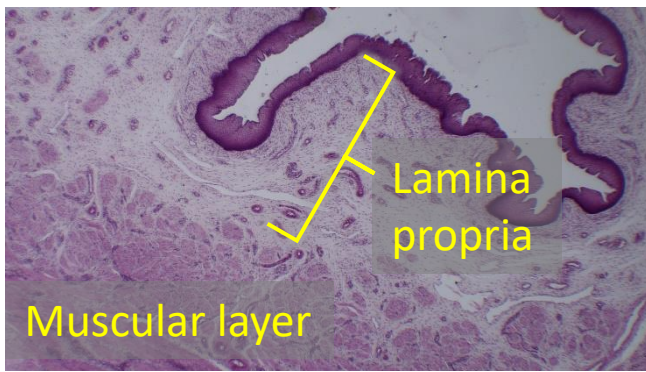

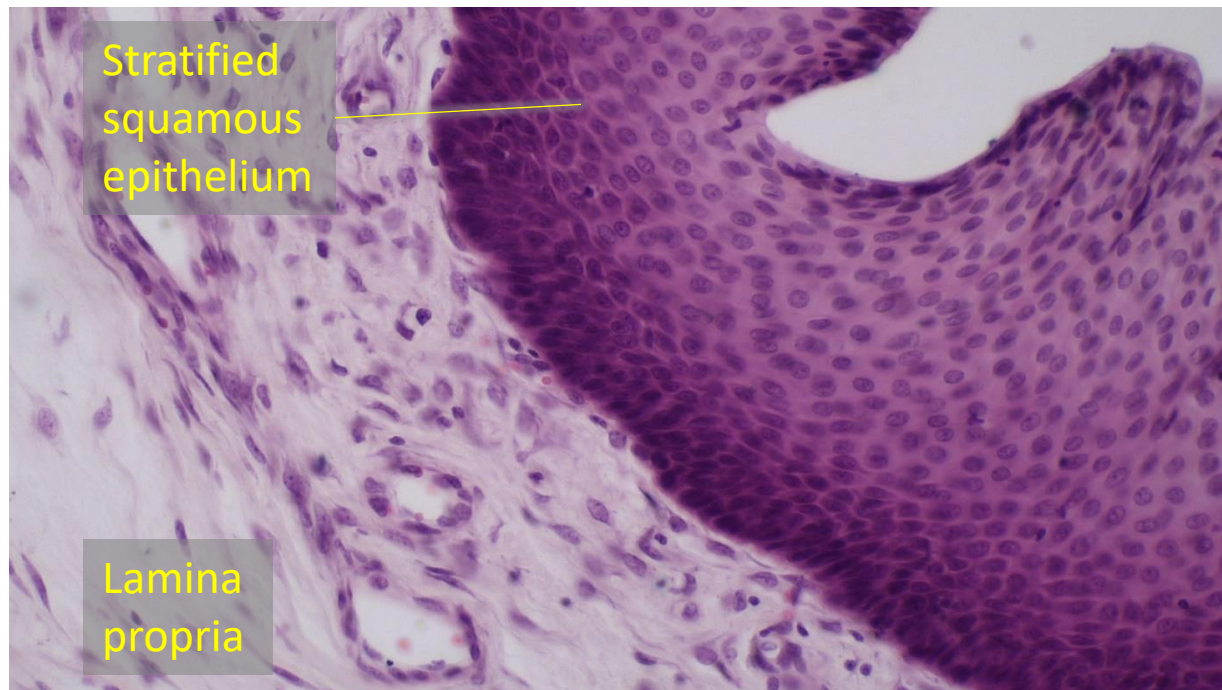

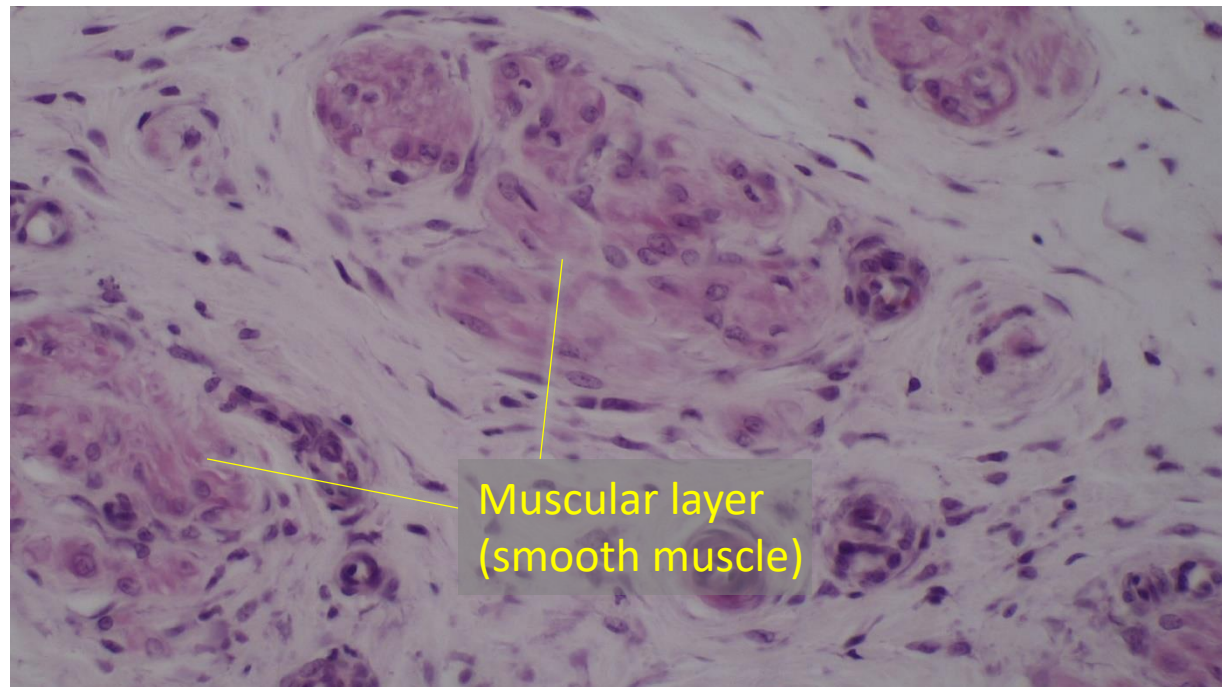

HD-064, Vagina,
Pig, H.E.

H-191, Mammary
gl., Cat, H.E.



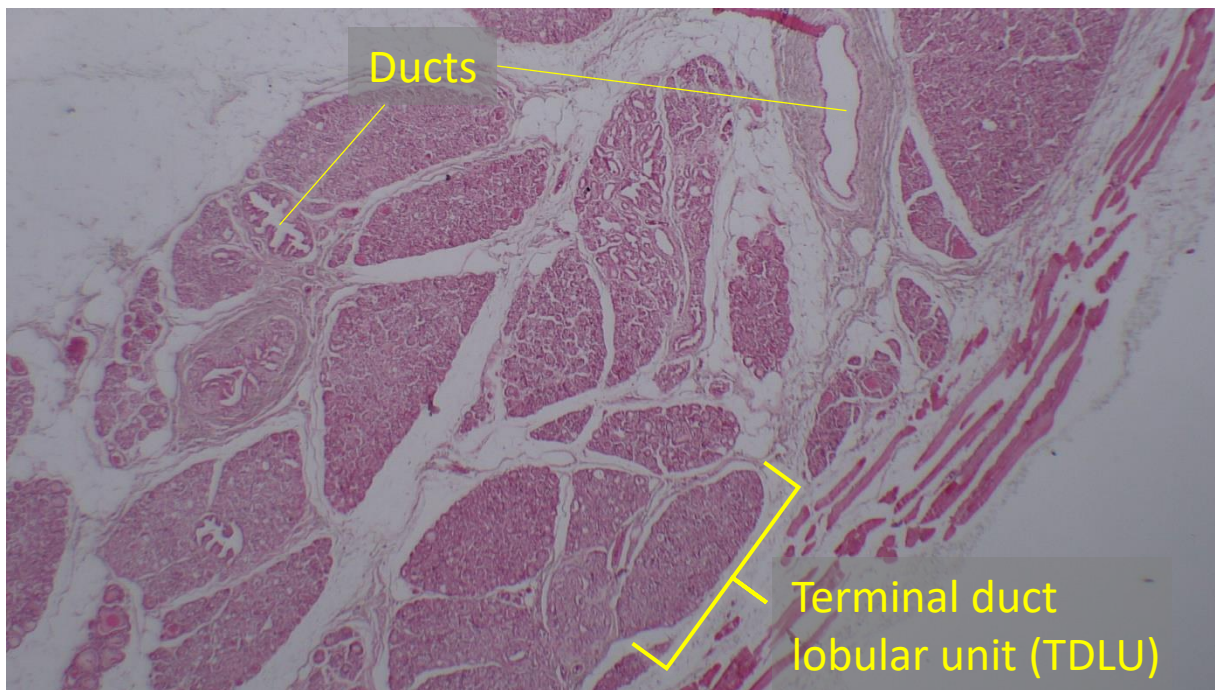

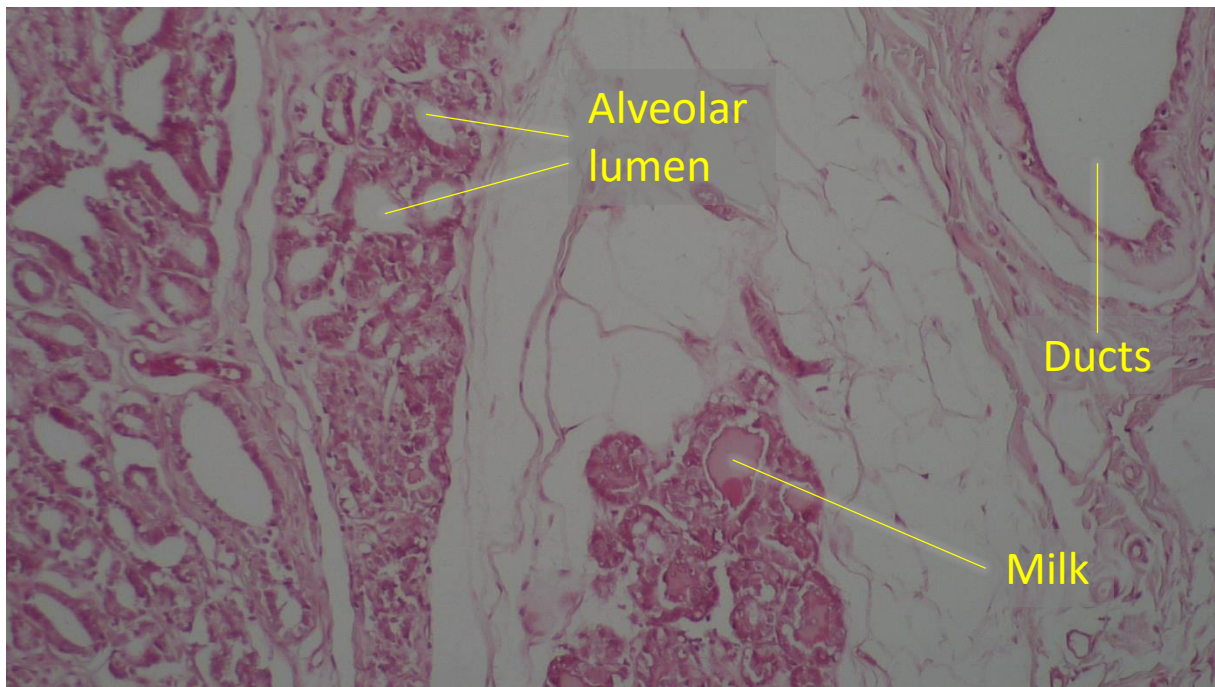

H-238, Mammary
gland & skin,
Bovine, H.E.

